

Vol. formerly included

A. Monro, Primus. Anatomy of the human bones. 6 ed. 1758.
(inlaid to match Cheselden)

43 29(2)
2/Label
OSTEOGRAPHIA;
OR THE
ANATOMY
OF THE
BONES.

In FIFTY-SIX PLATES.

By WILLIAM CHESELDEN.

Every BONE in the HUMAN BODY is here delineated as large as the Life, and again reduced to lesser Scales, in order to shew them united to one another.

Likewise the gradual Increase of the BONES, from the first Appearance of Ossification in the Foetus to that of an Adult, their internal Texture, as also the Ligaments of the Joints, and a great Variety of DISEASED BONES are here exhibited.

This Work was executed in a Camera Obscura contrived on Purpose by the Author, which renders it more exact and complete than any Thing of the Kind whatever; one View of such Prints shewing more than the fullest and best Description can possibly do.

L O N D O N.

43179(2)

*Bones of very young subjects to show the Nature
of Ossification*

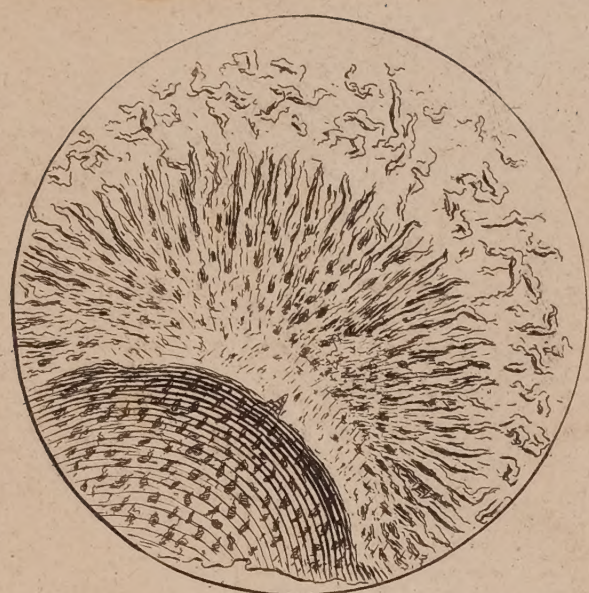

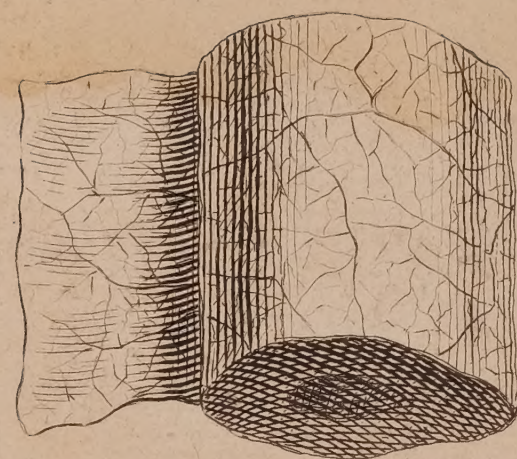

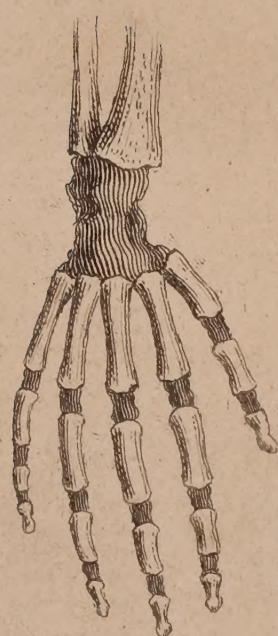

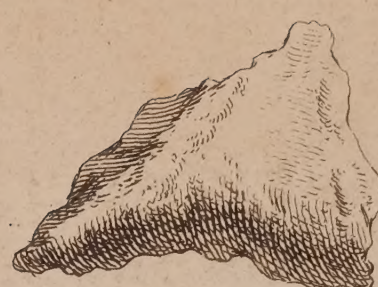

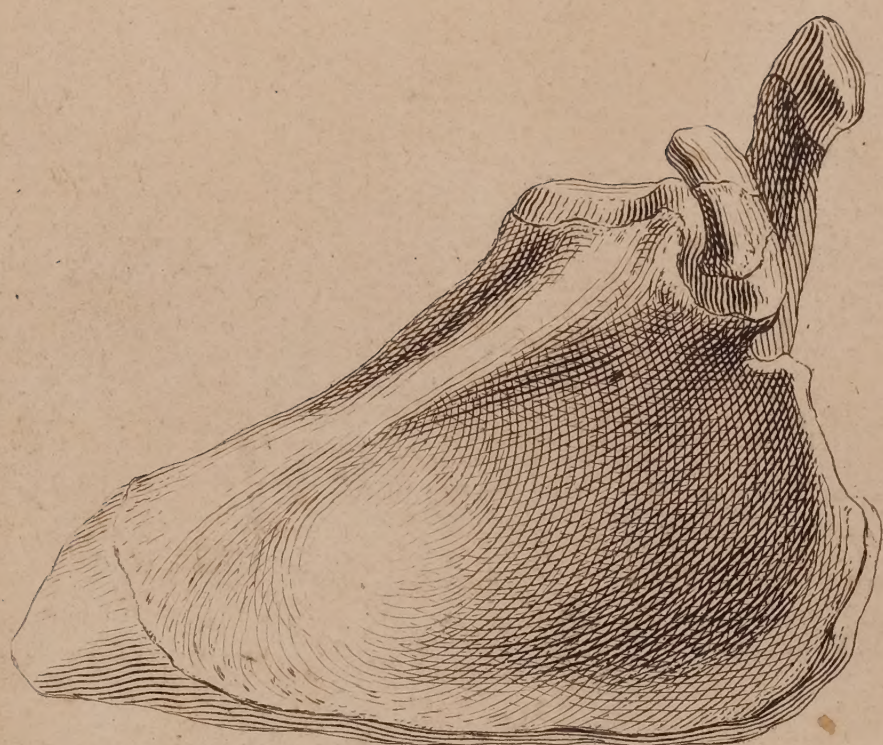

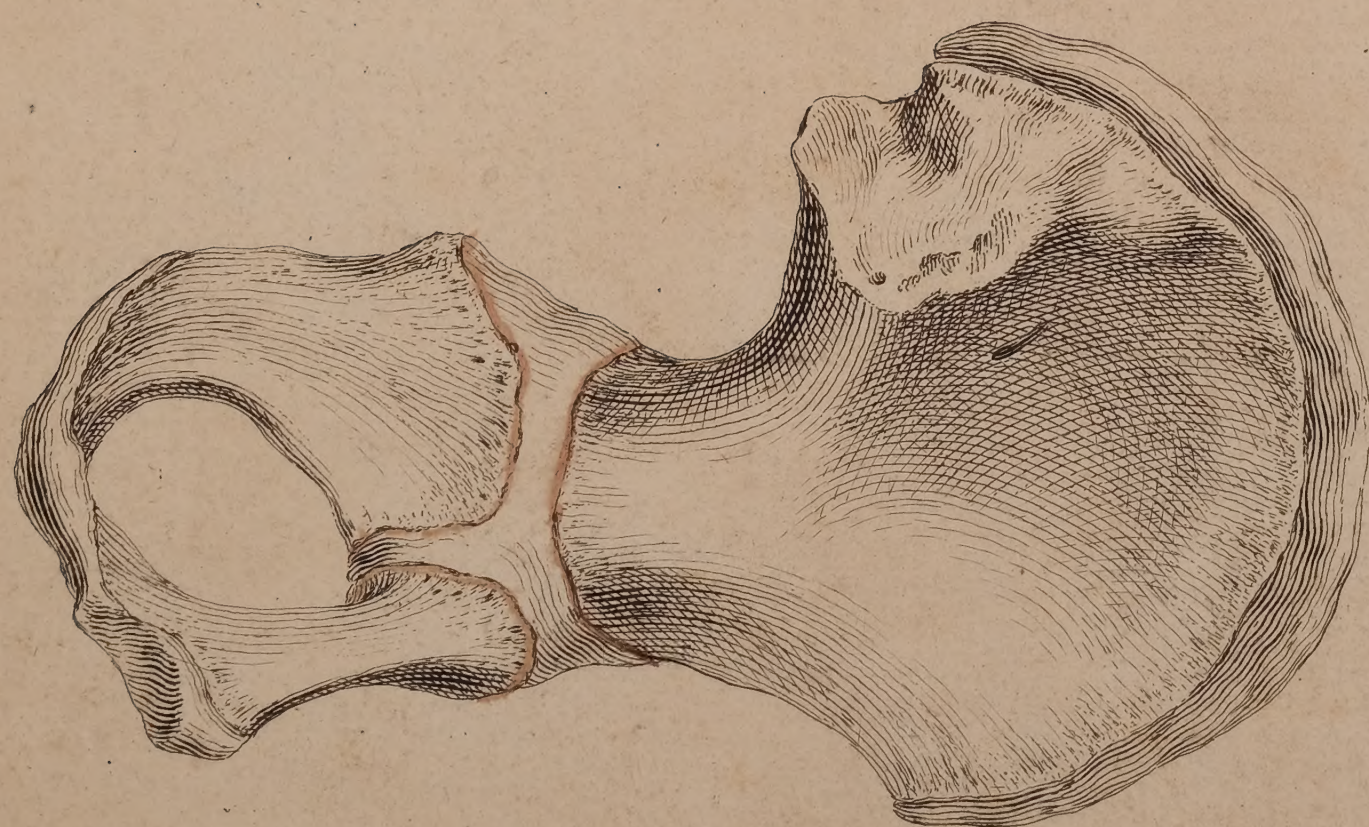

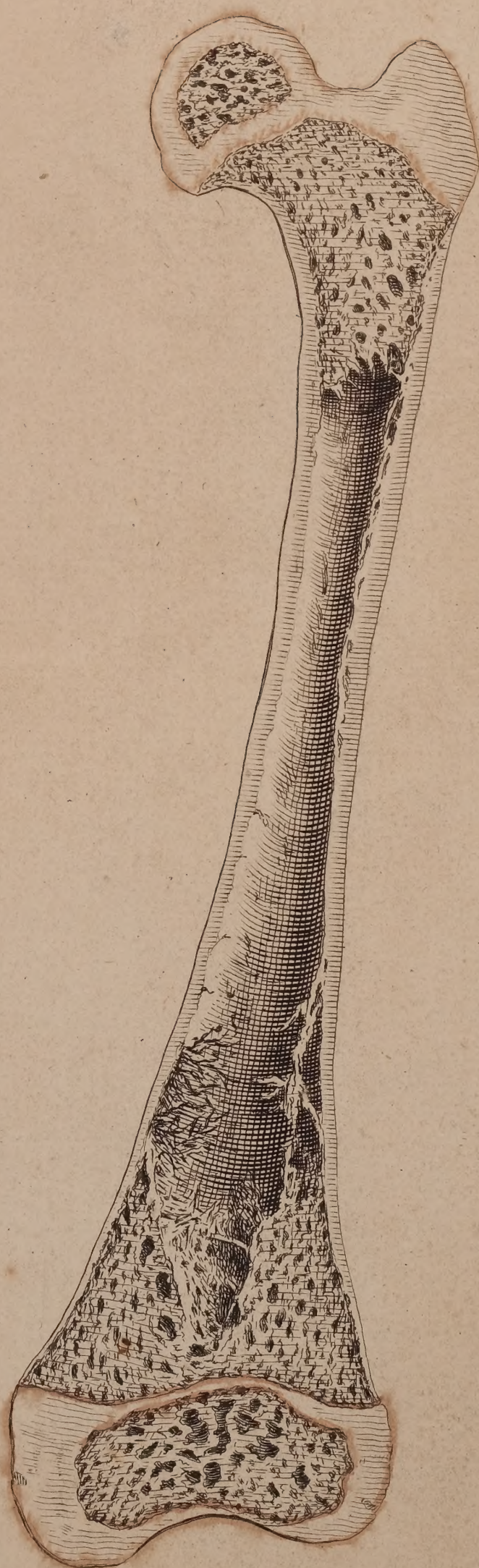

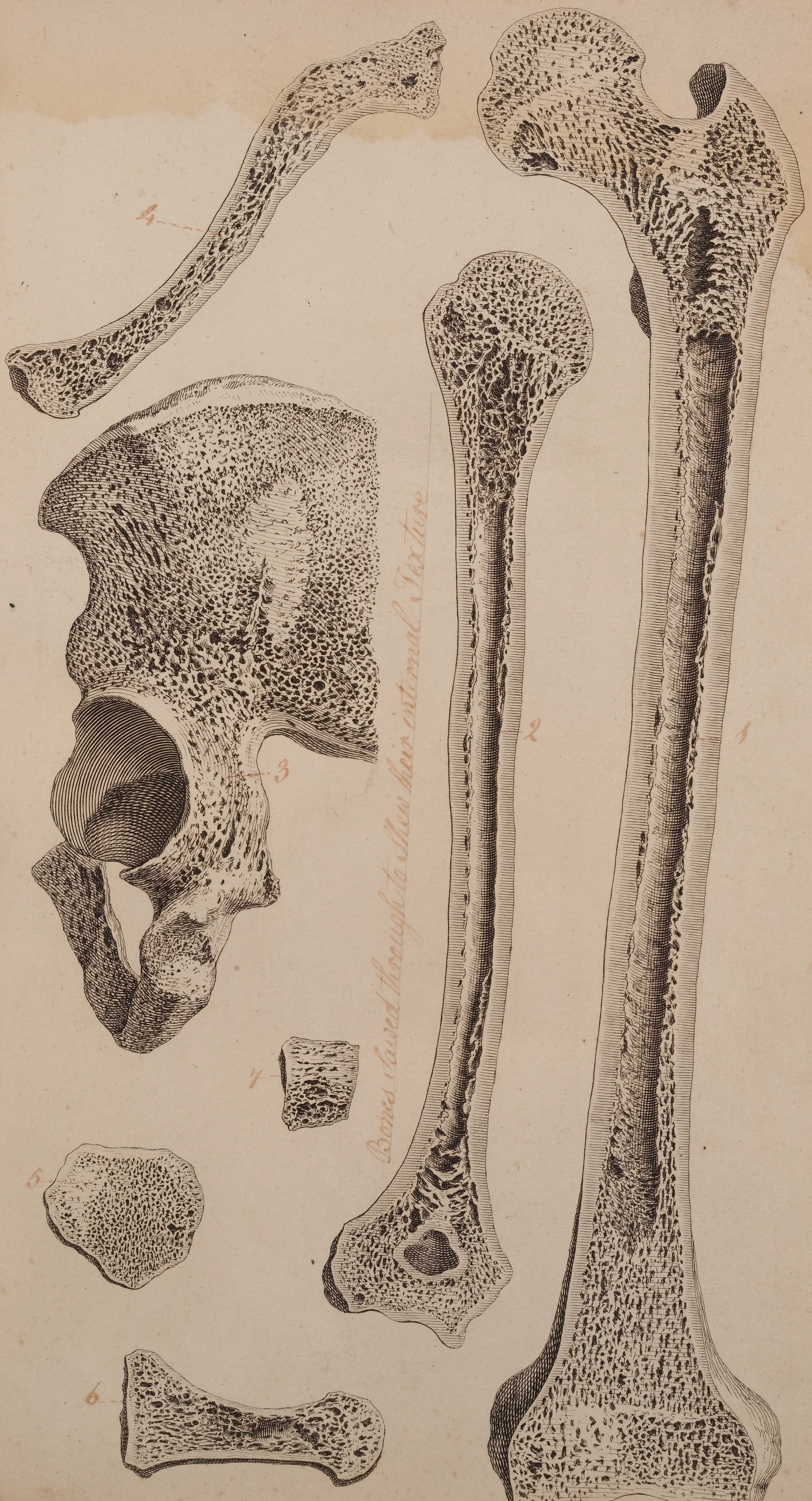

Bones claved through to show their internal Texture











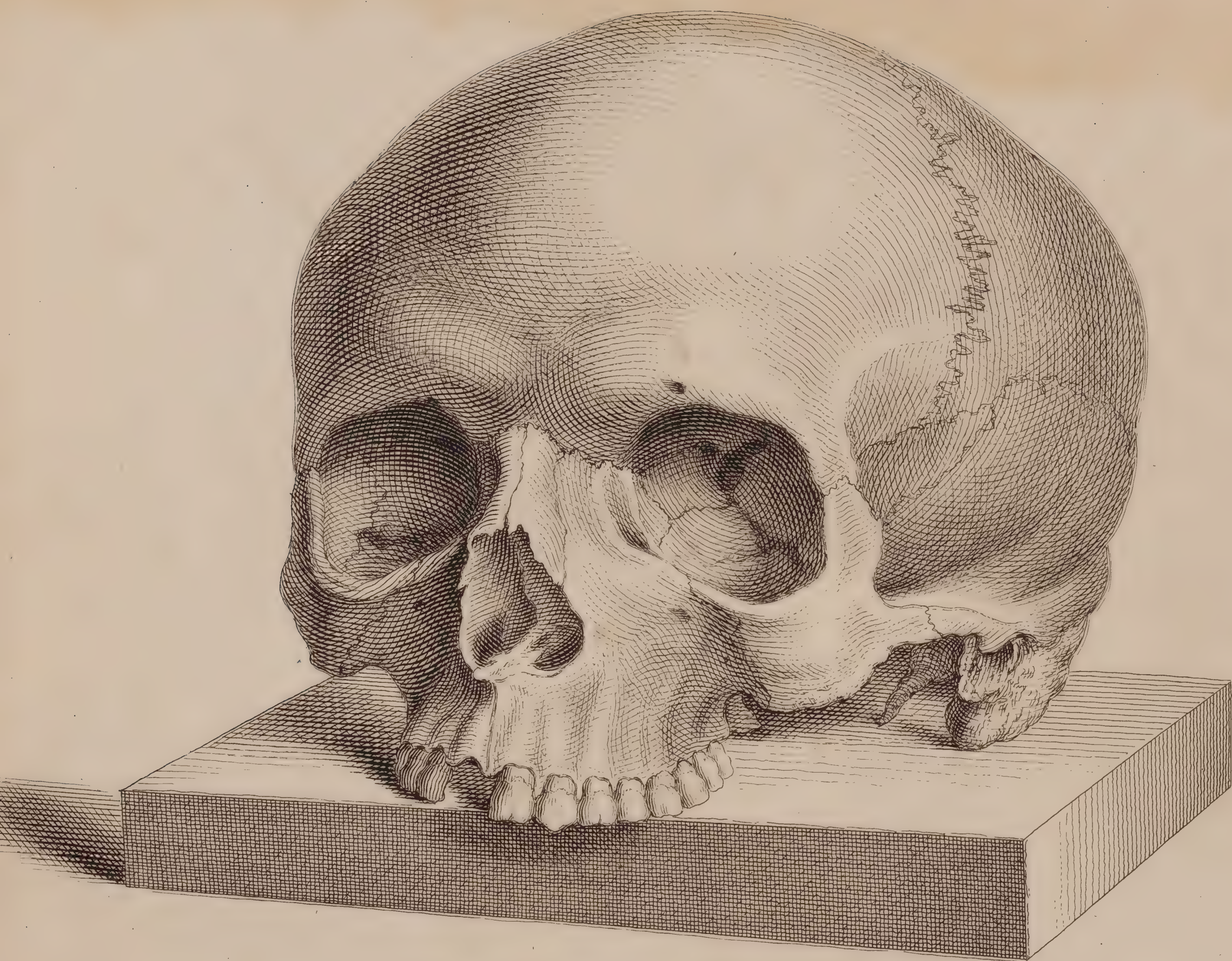

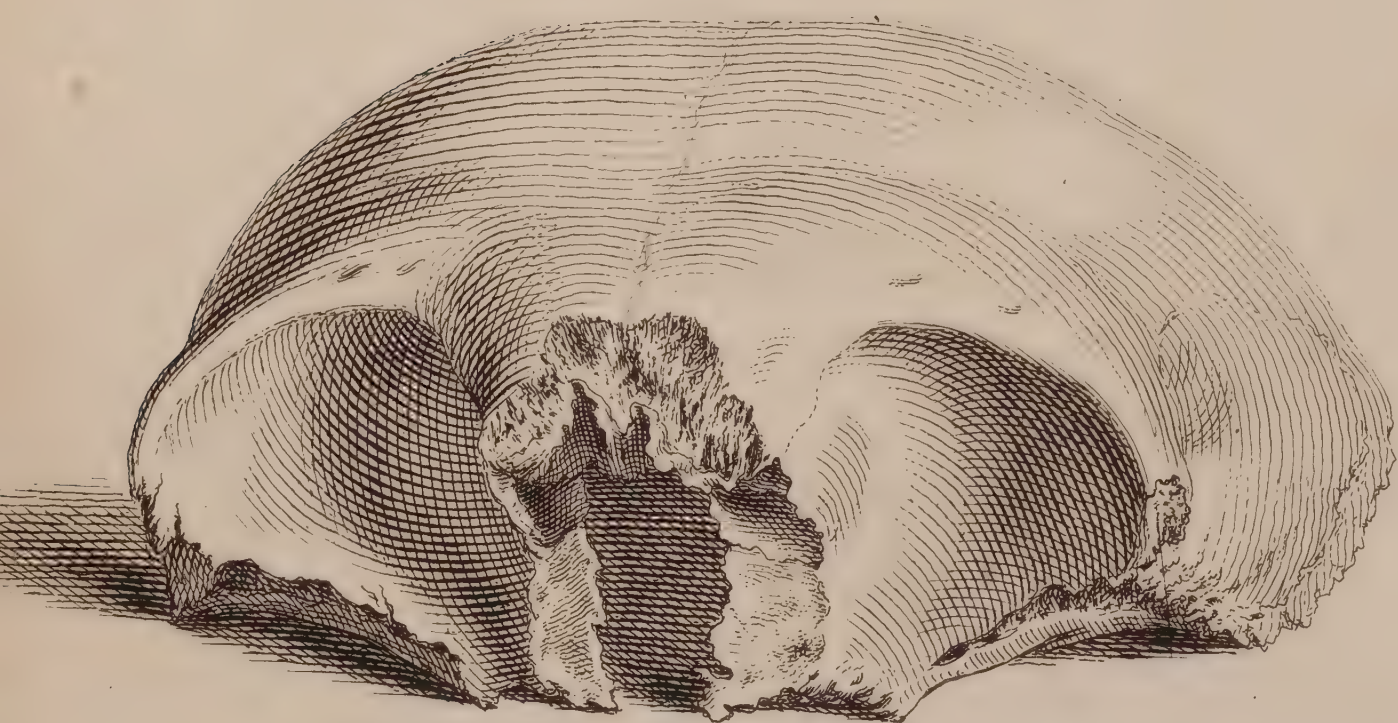

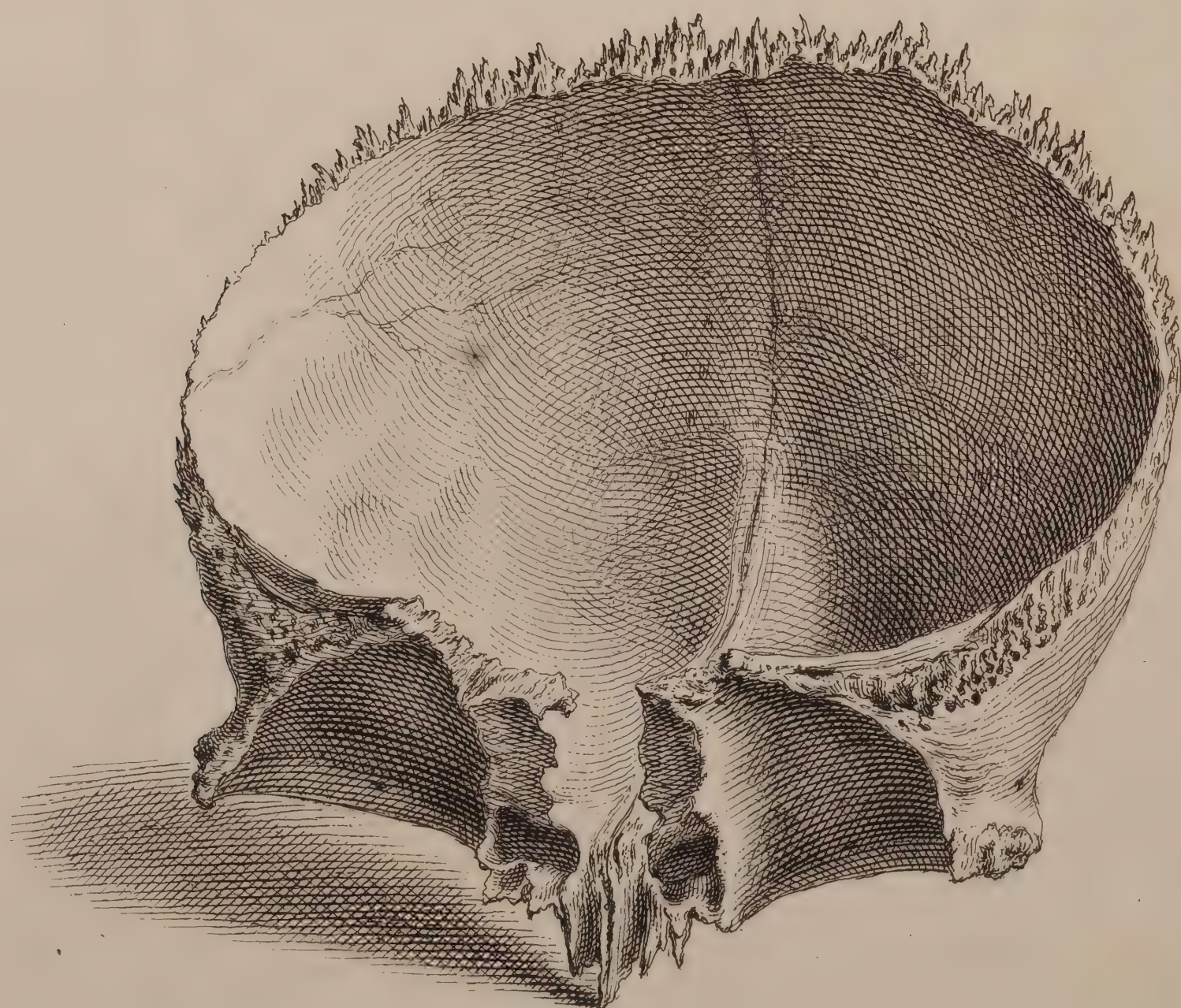

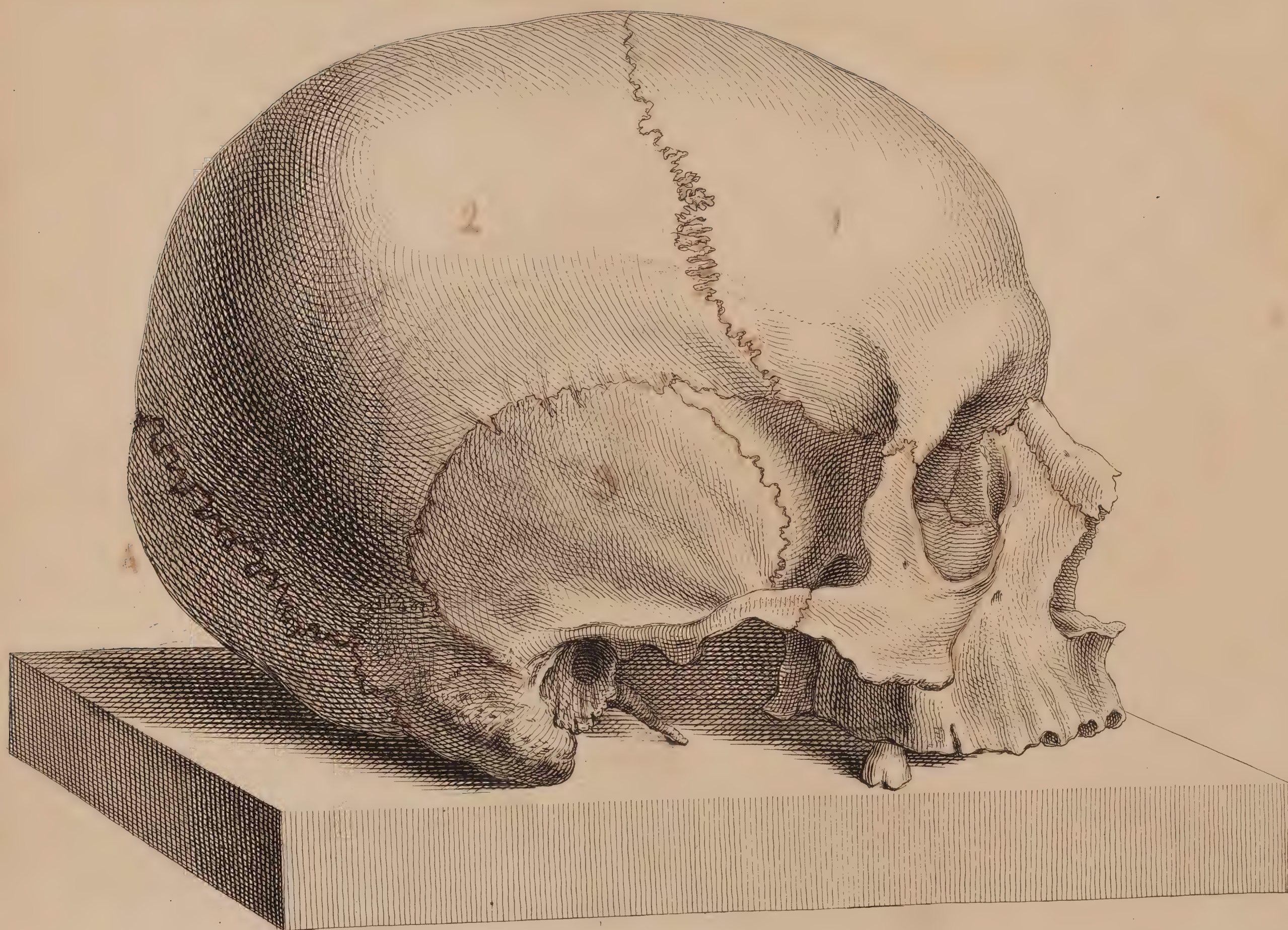

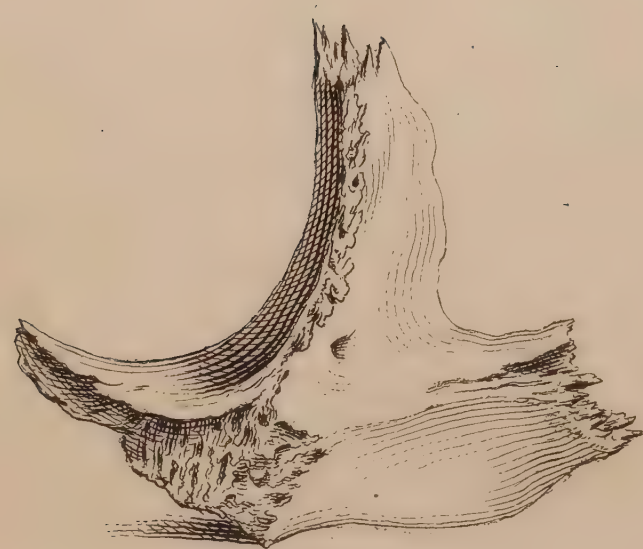

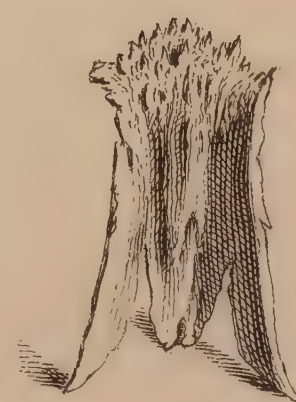

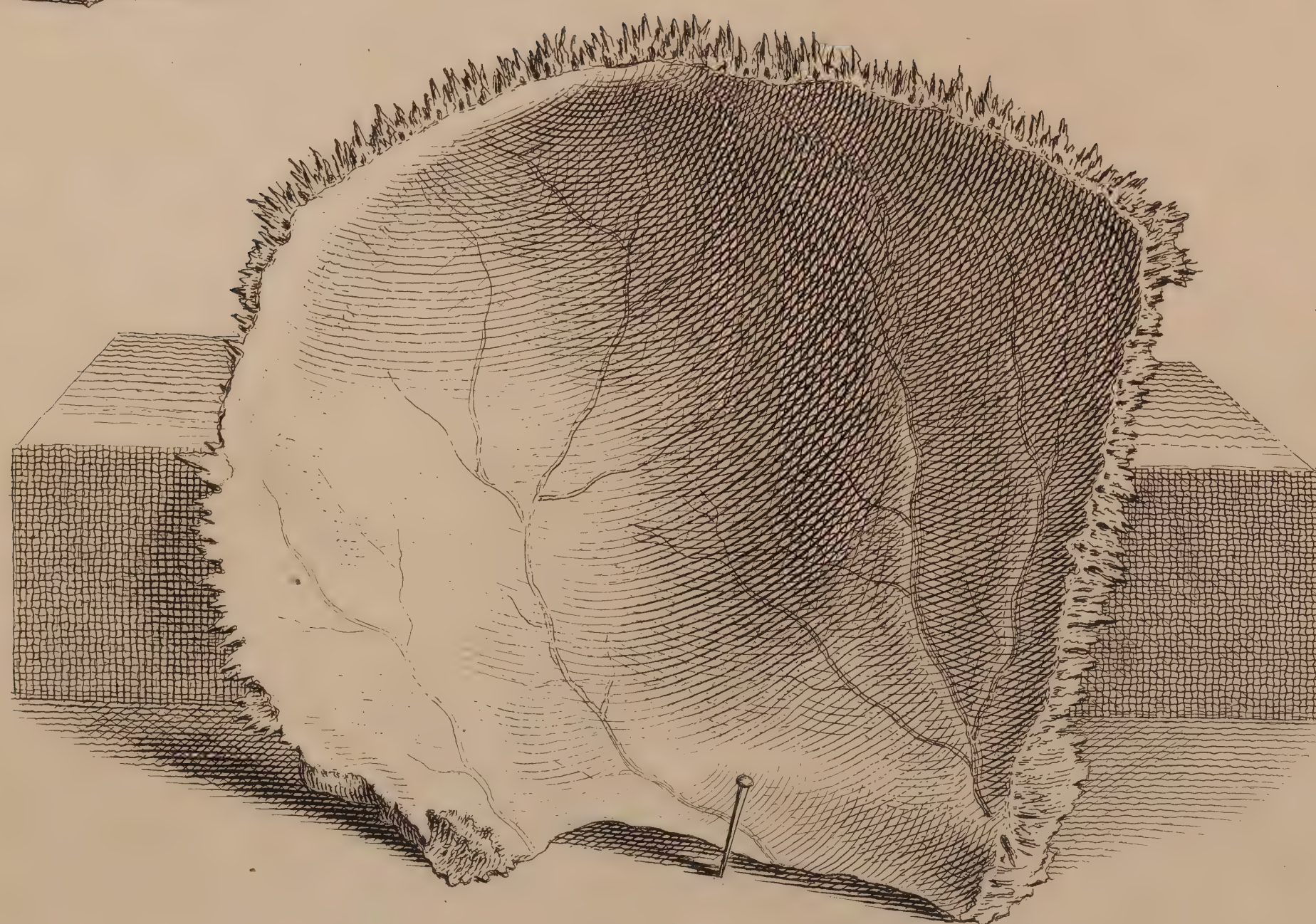

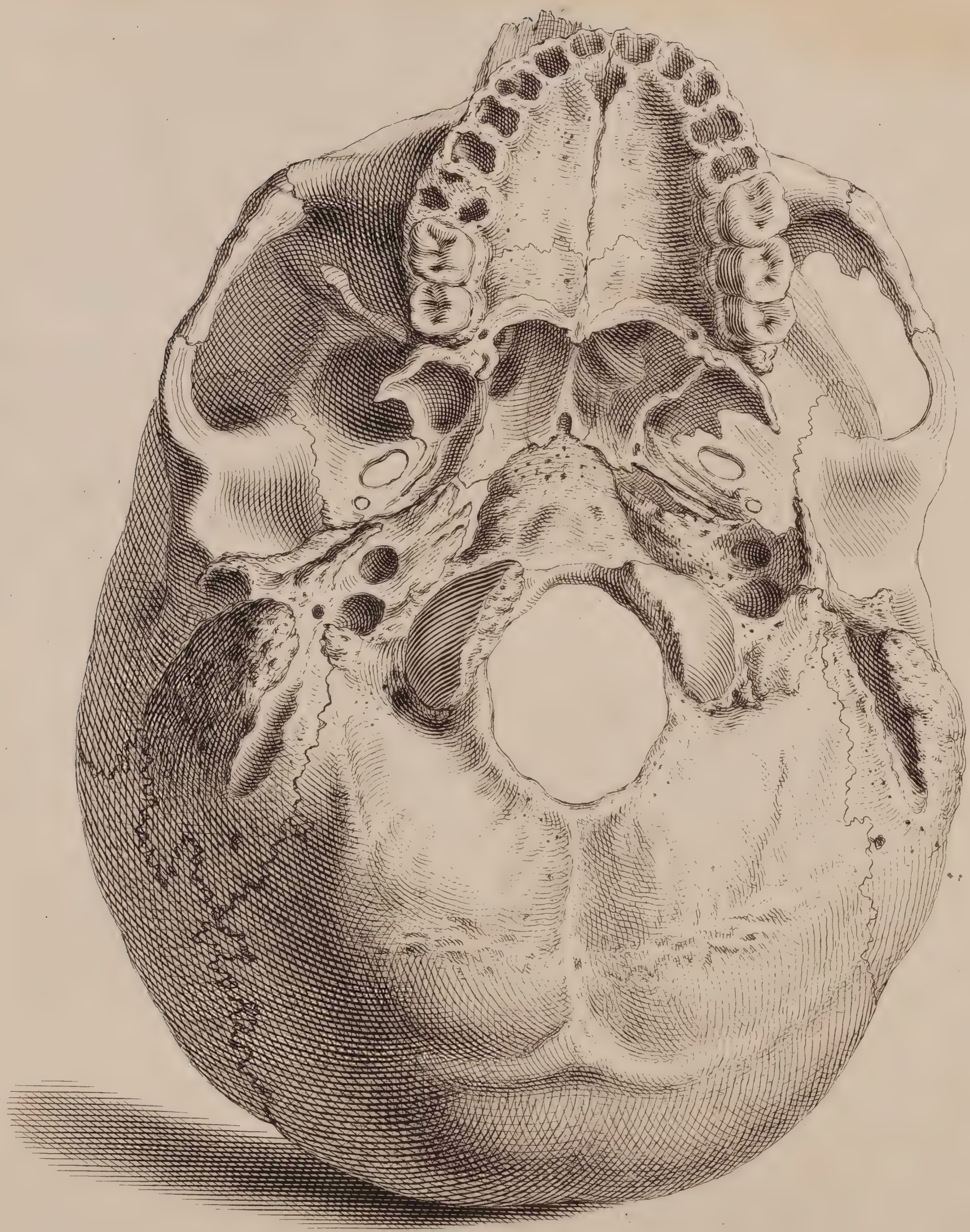

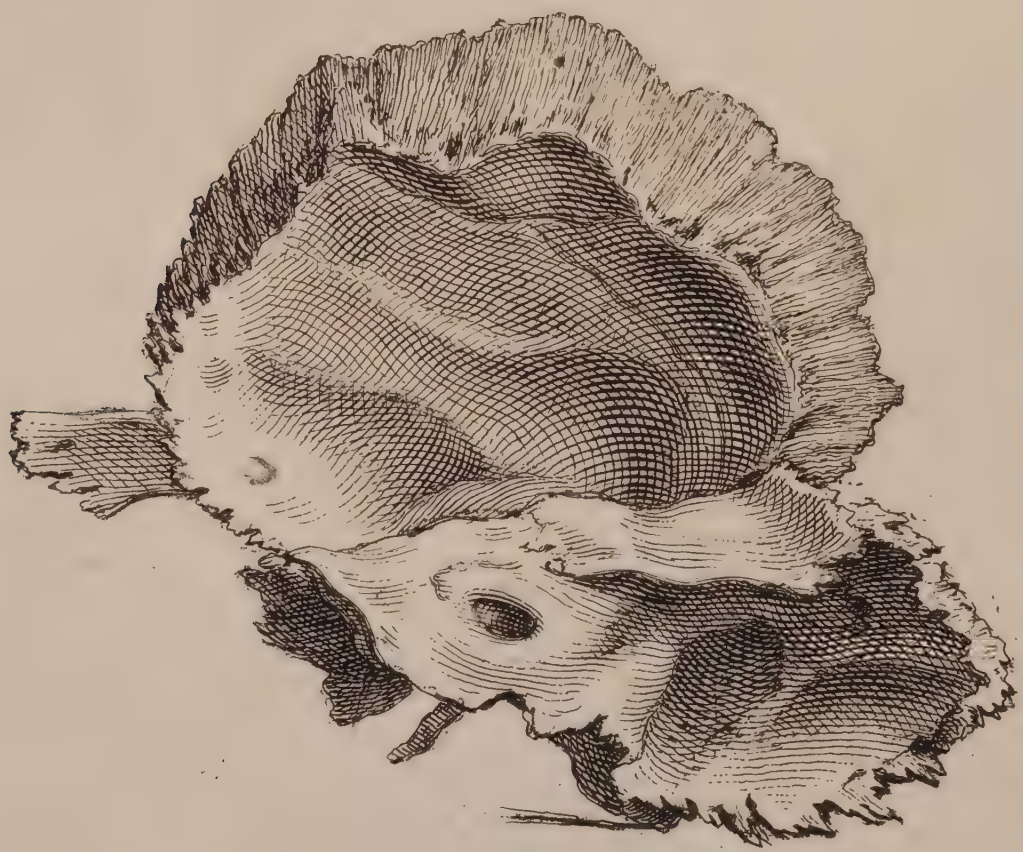

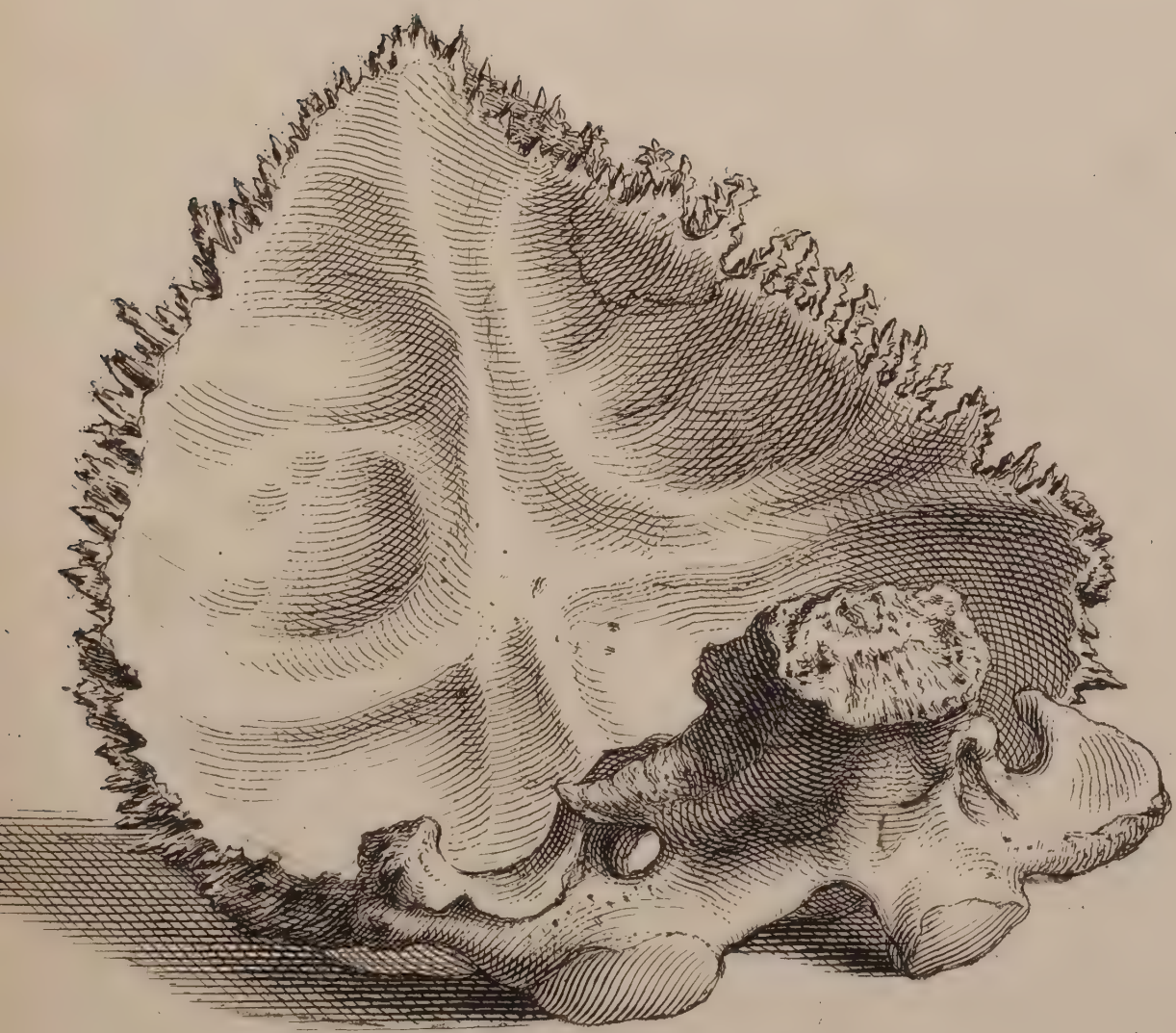

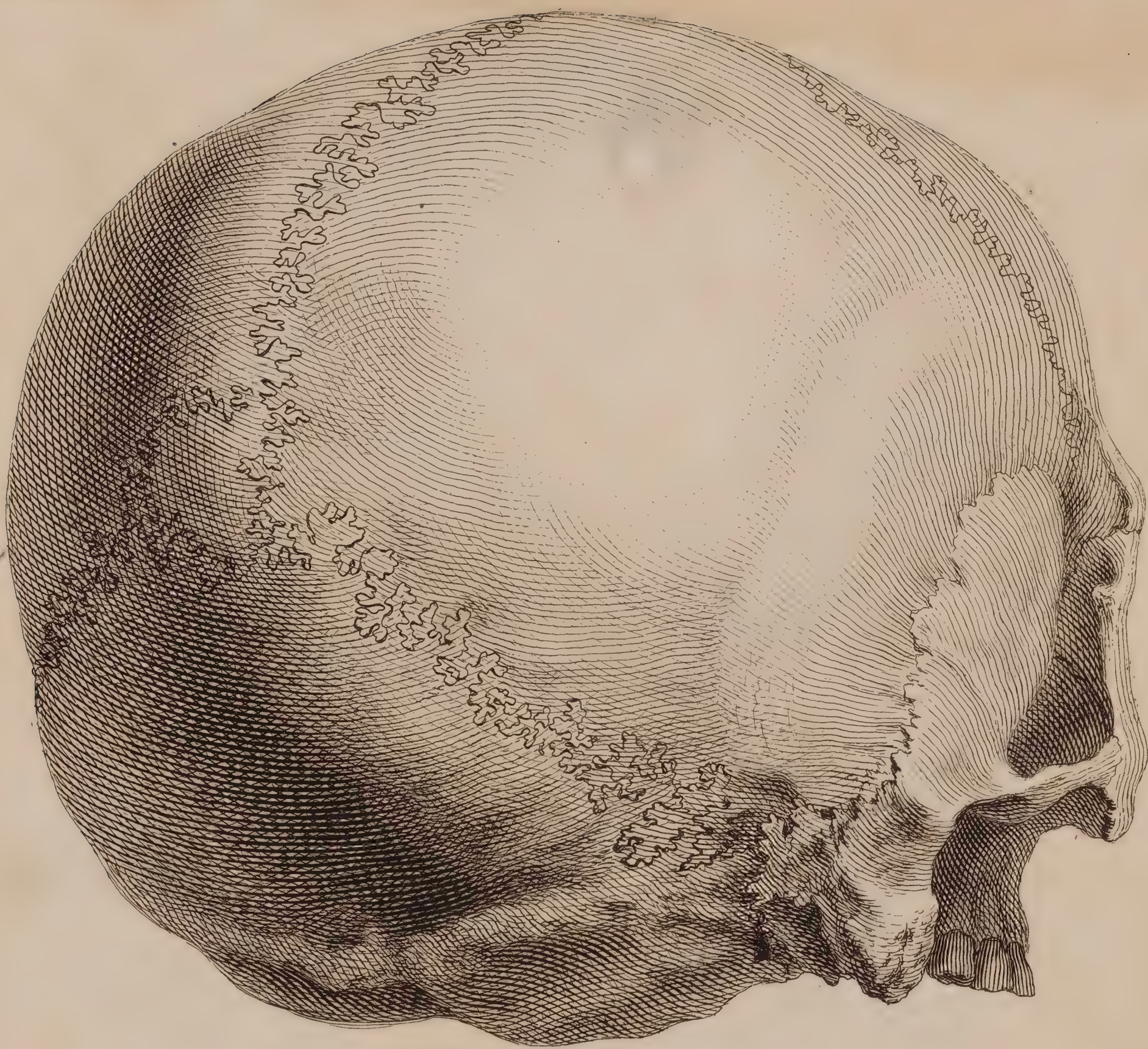

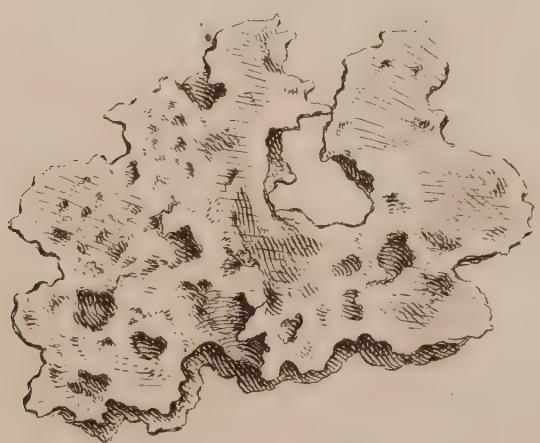

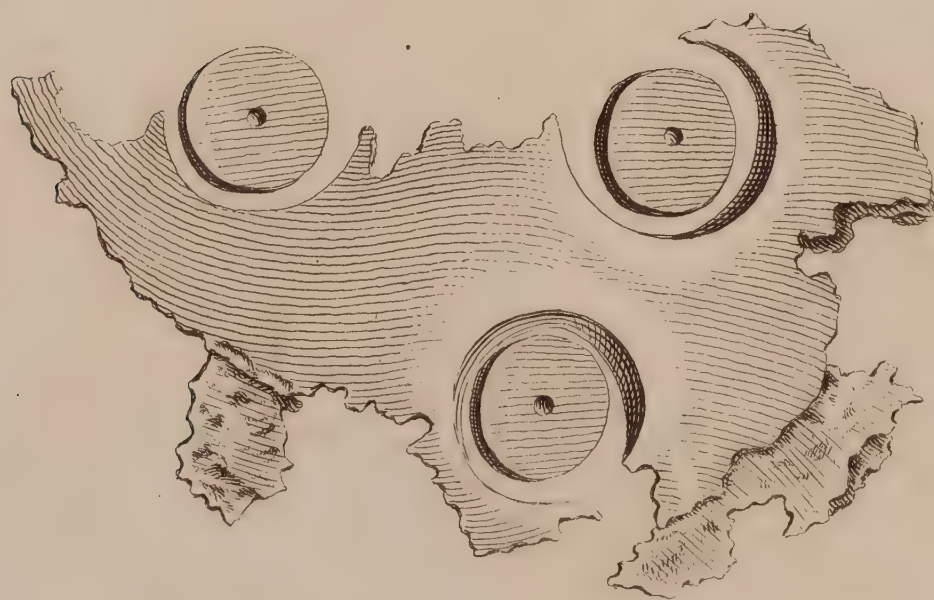

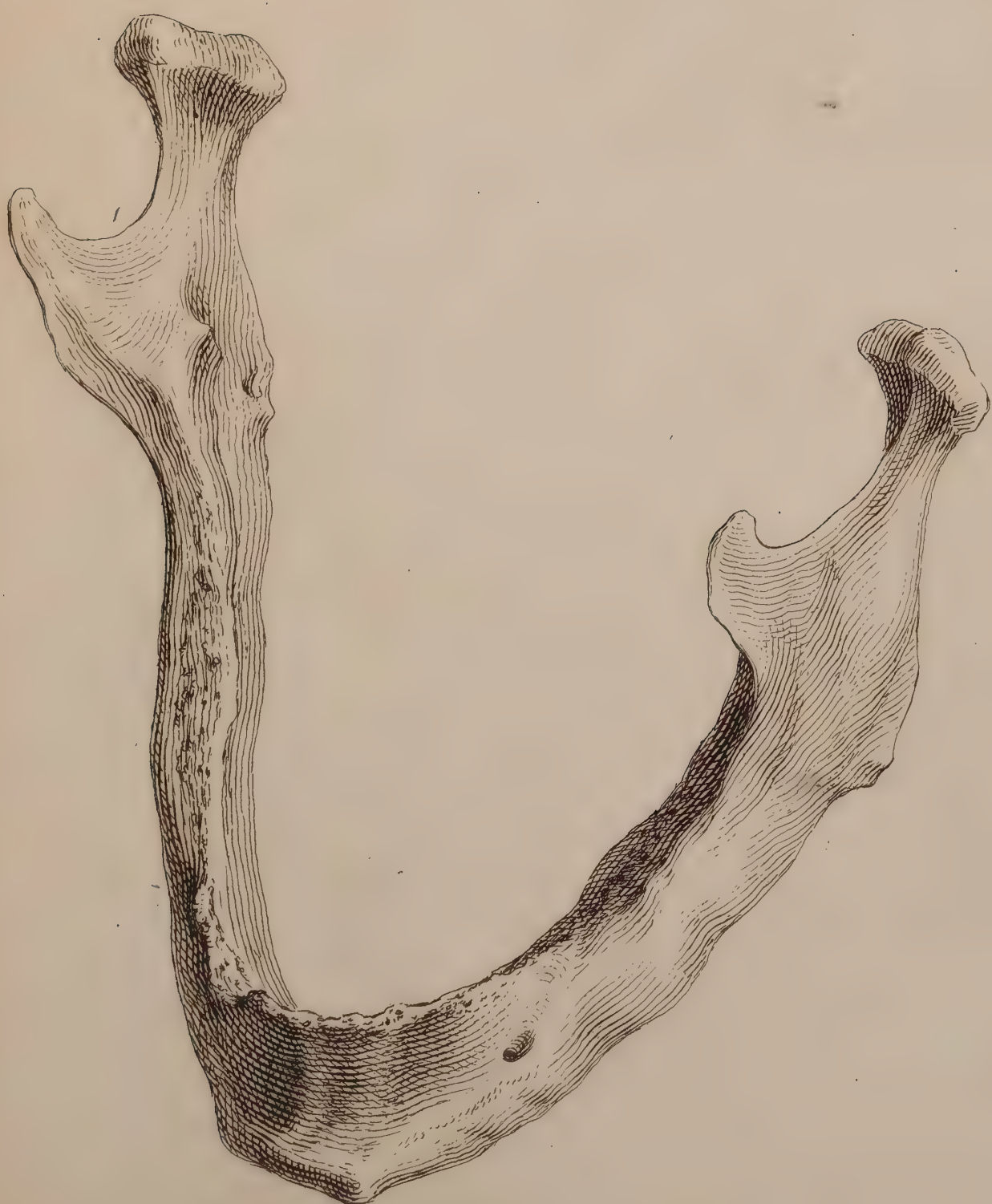

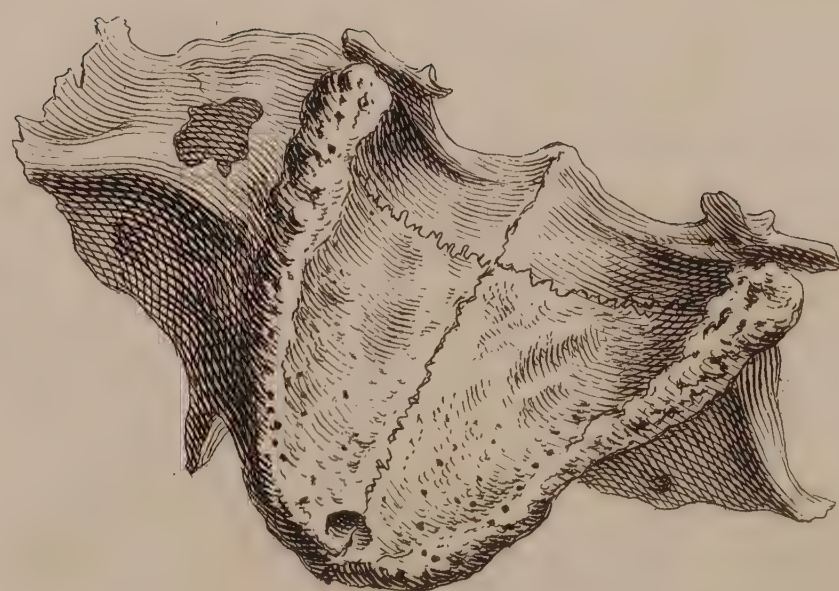

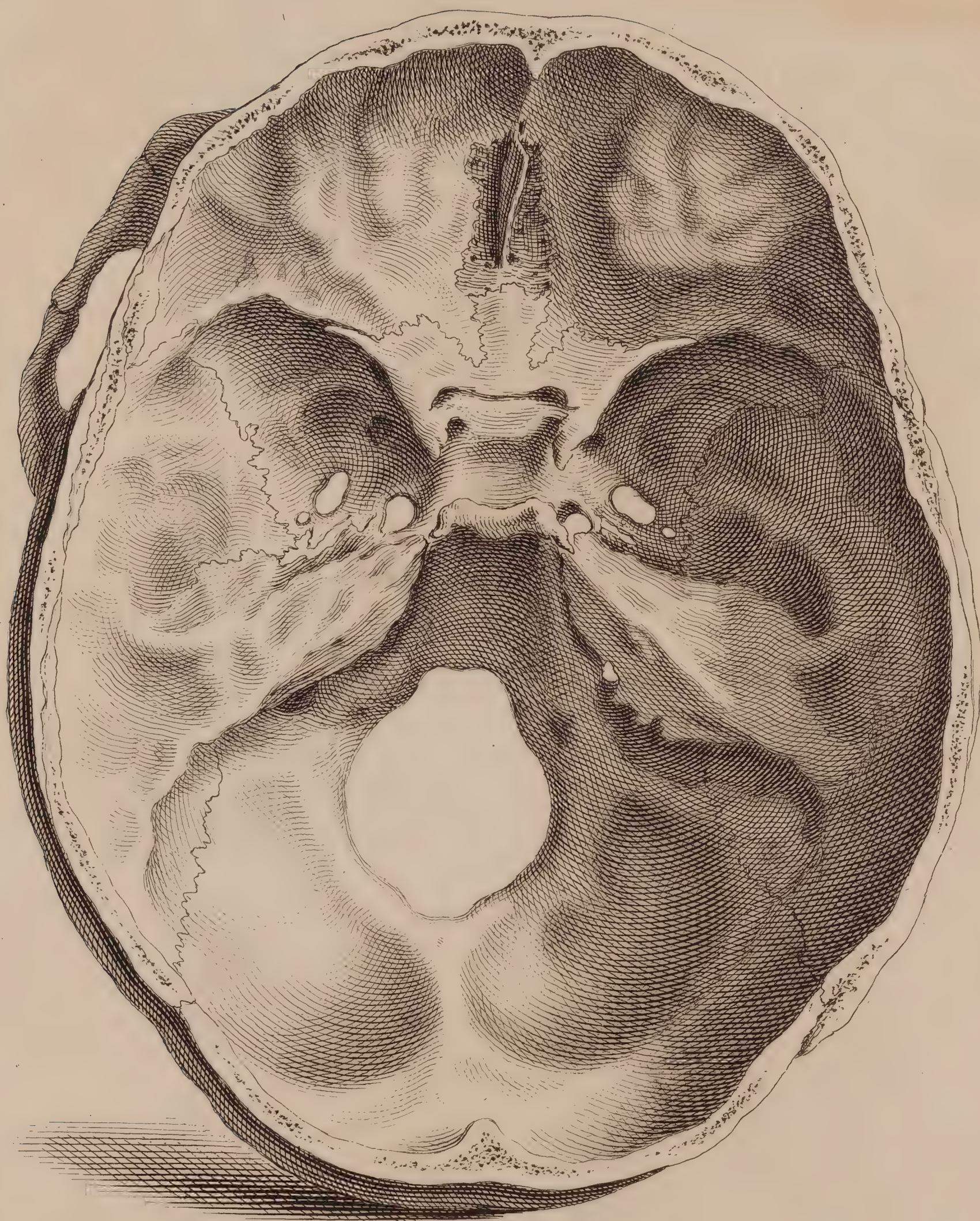

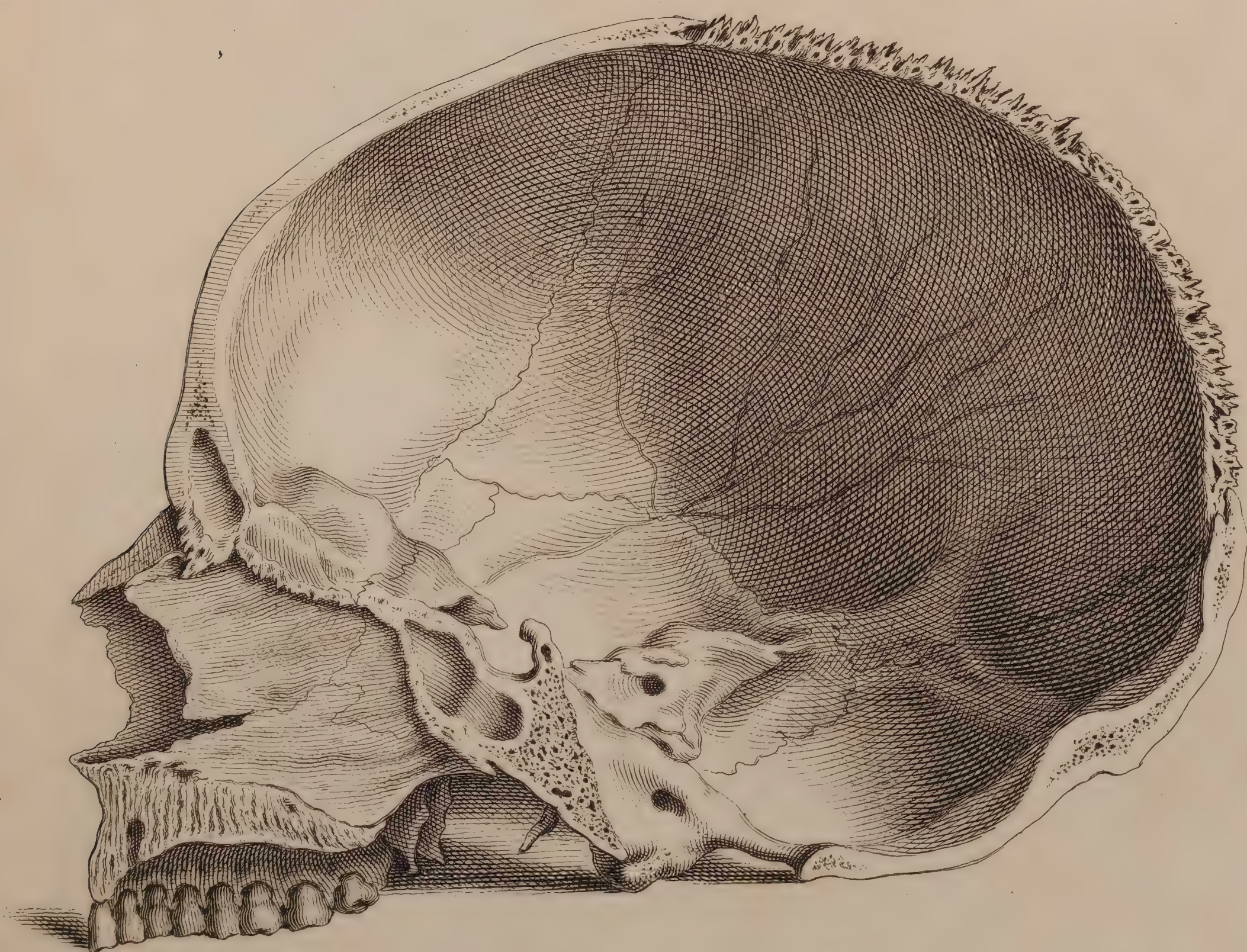

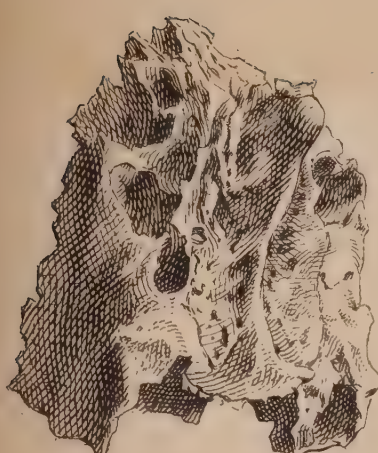

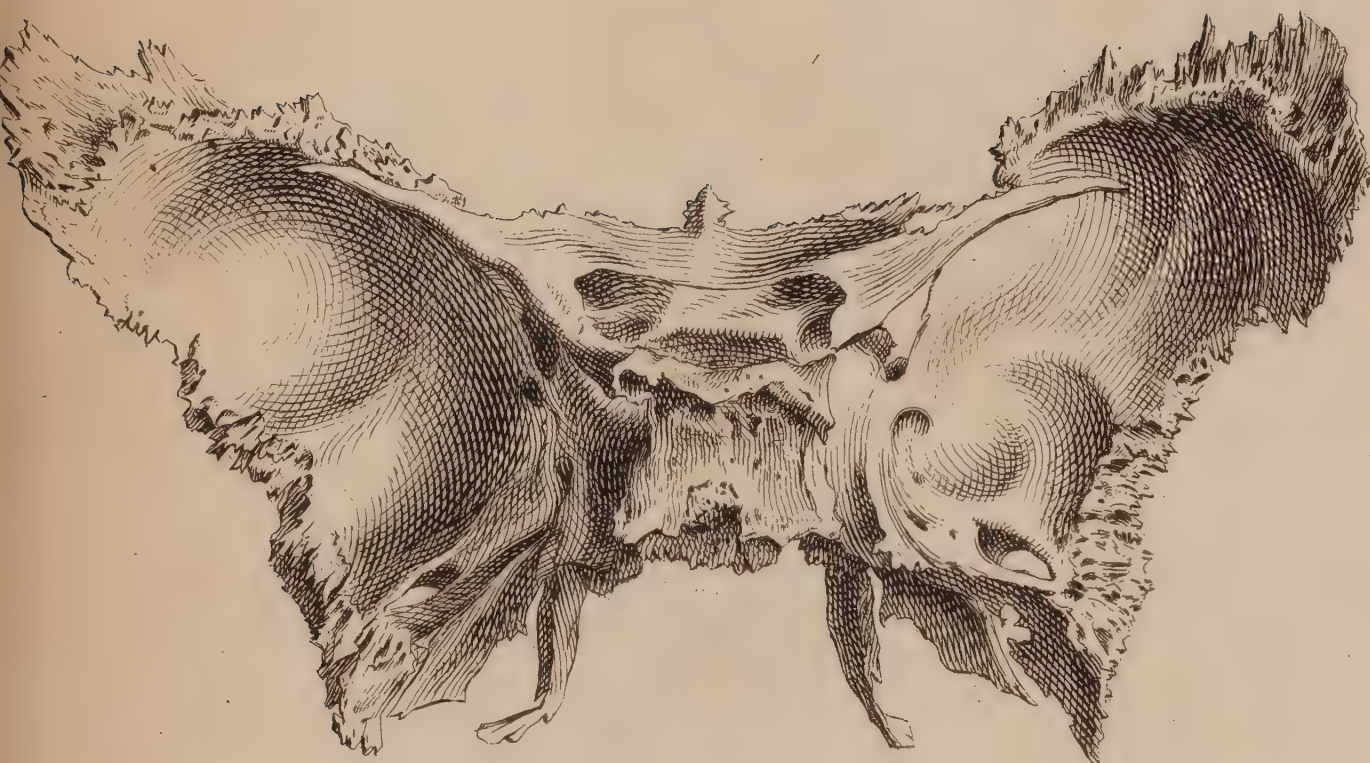

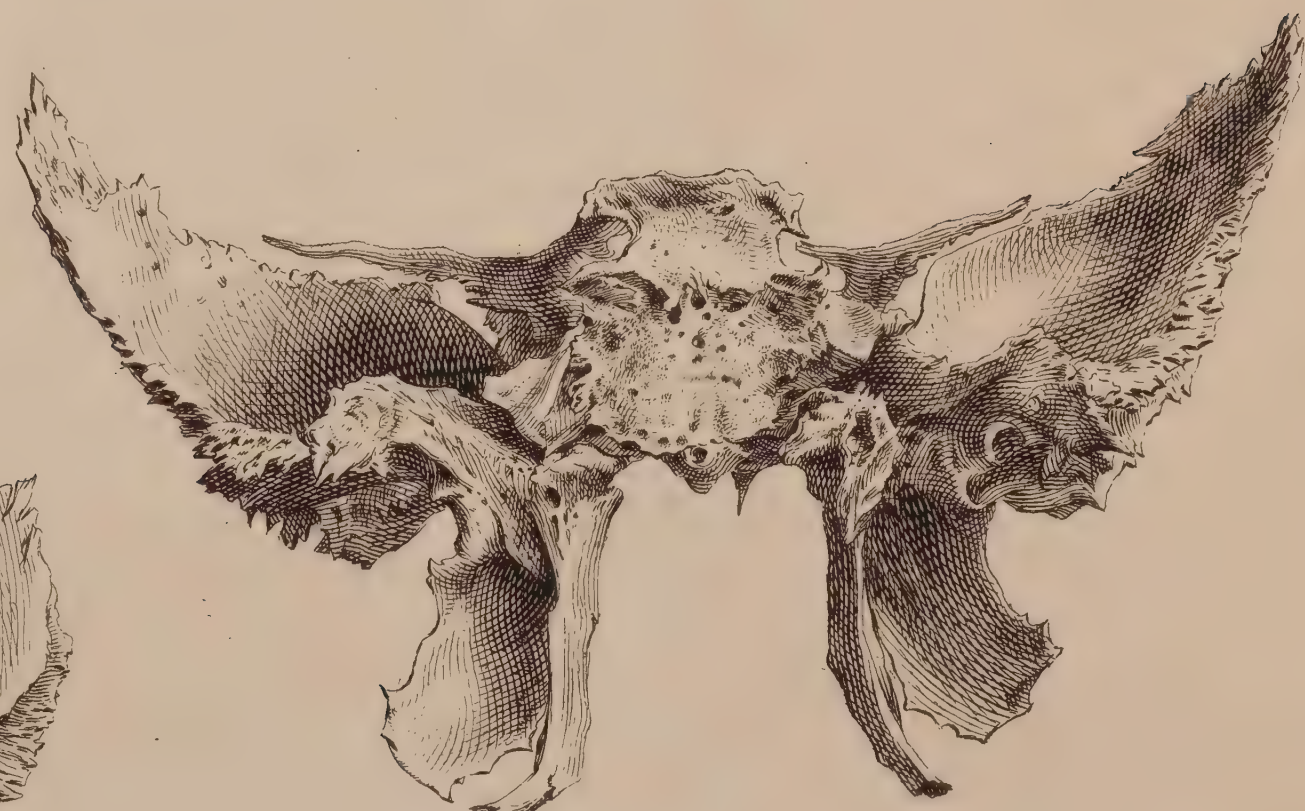

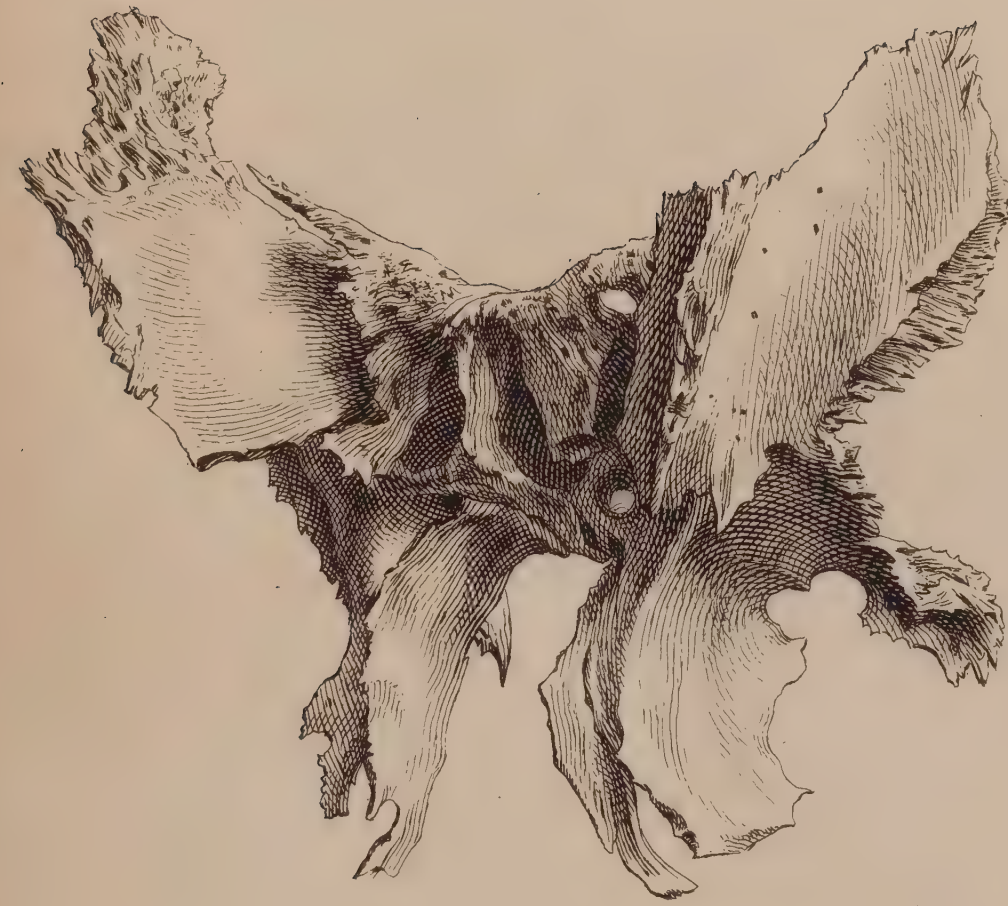

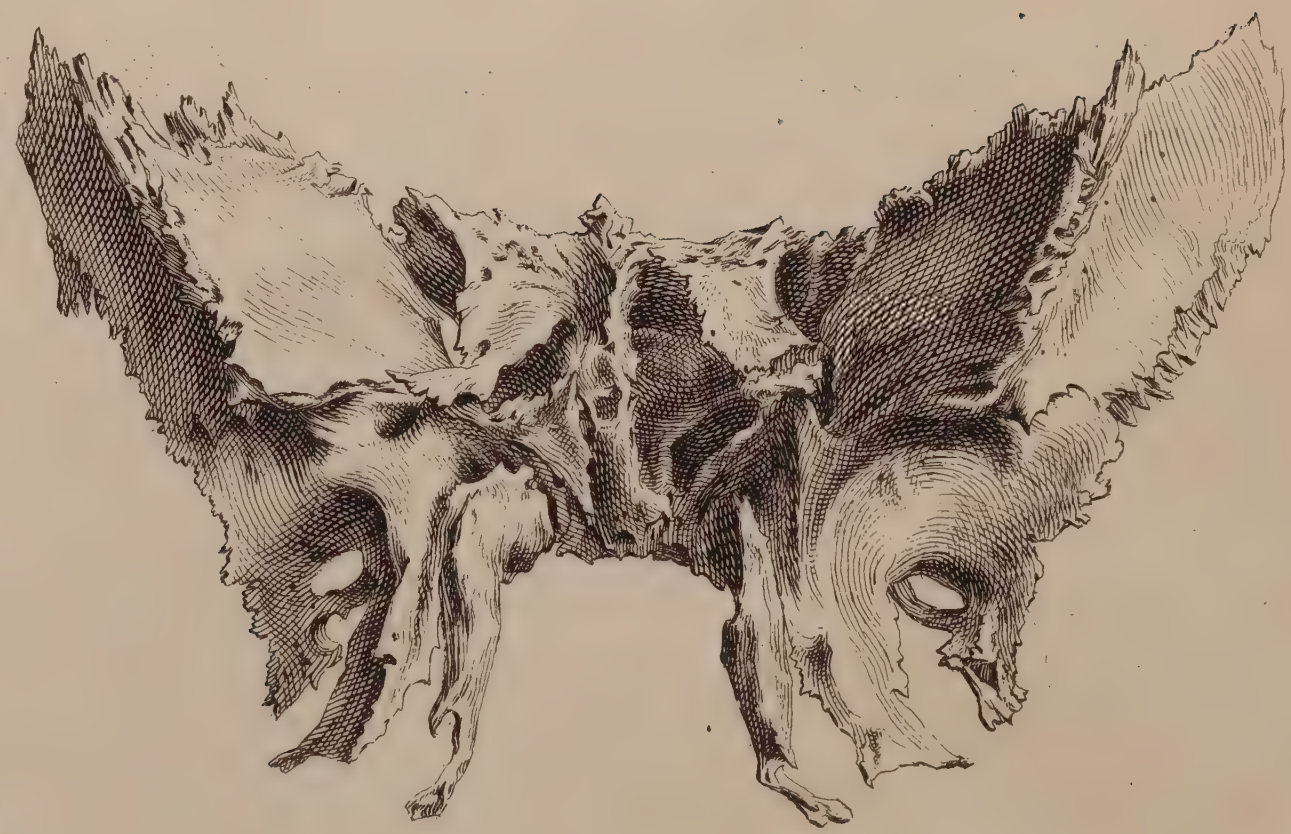

Figure 1.
Maxilla Inferior

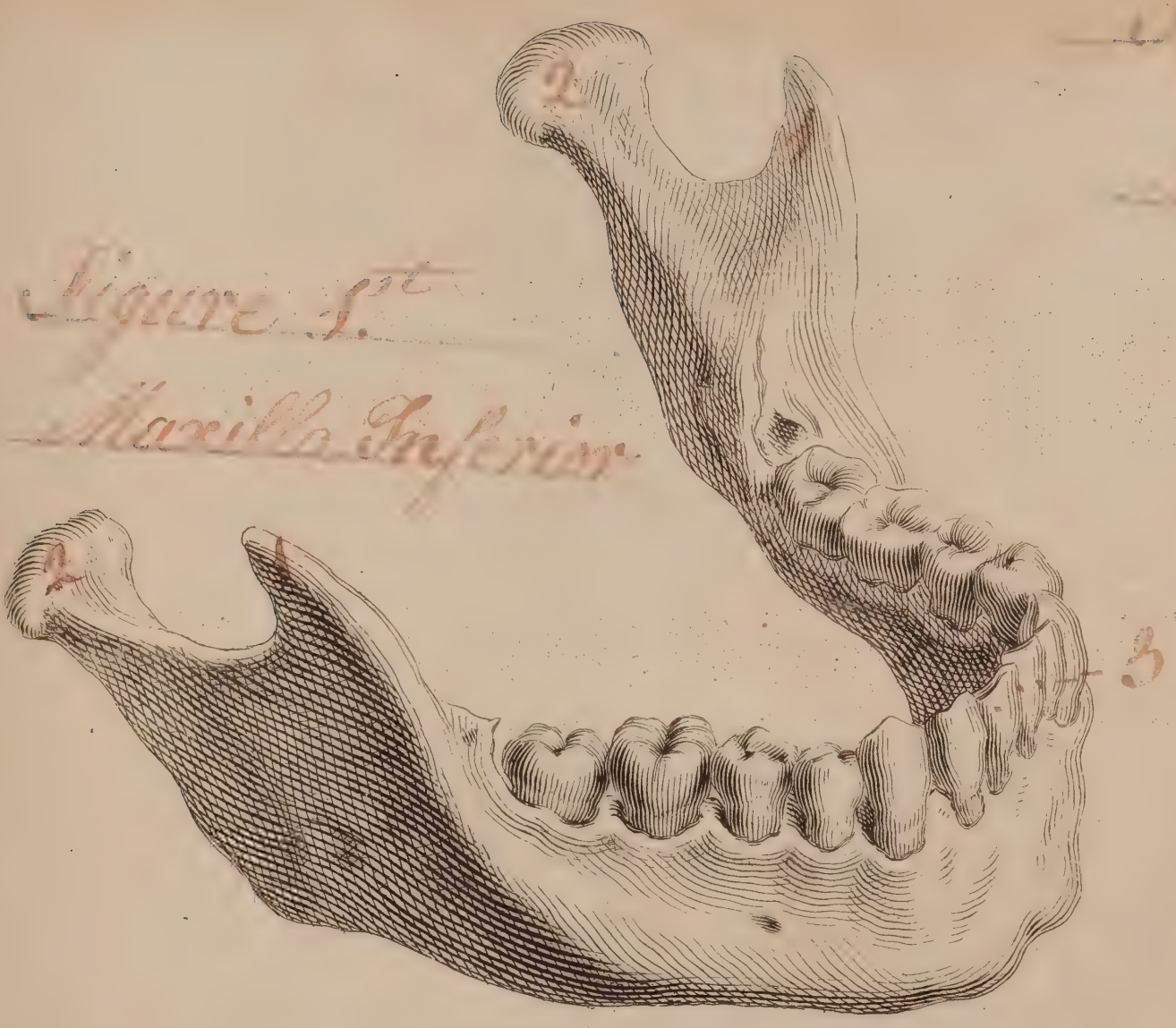

Figure 2.
Maxilla Superior

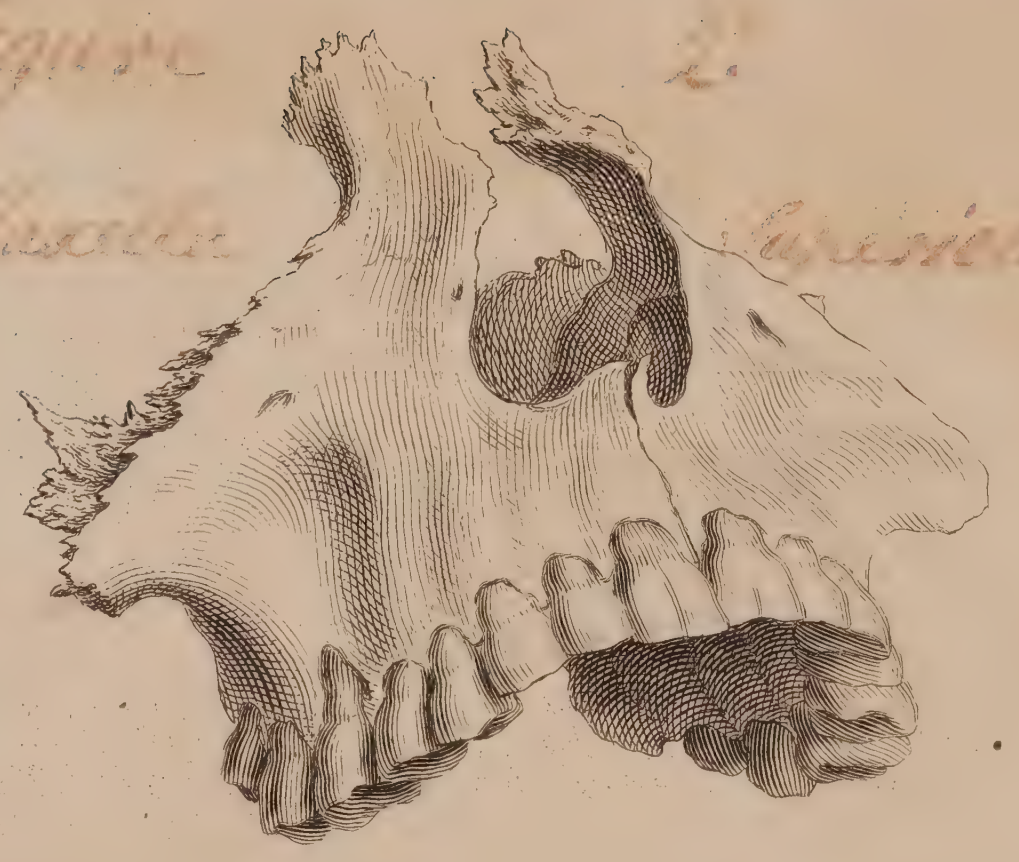

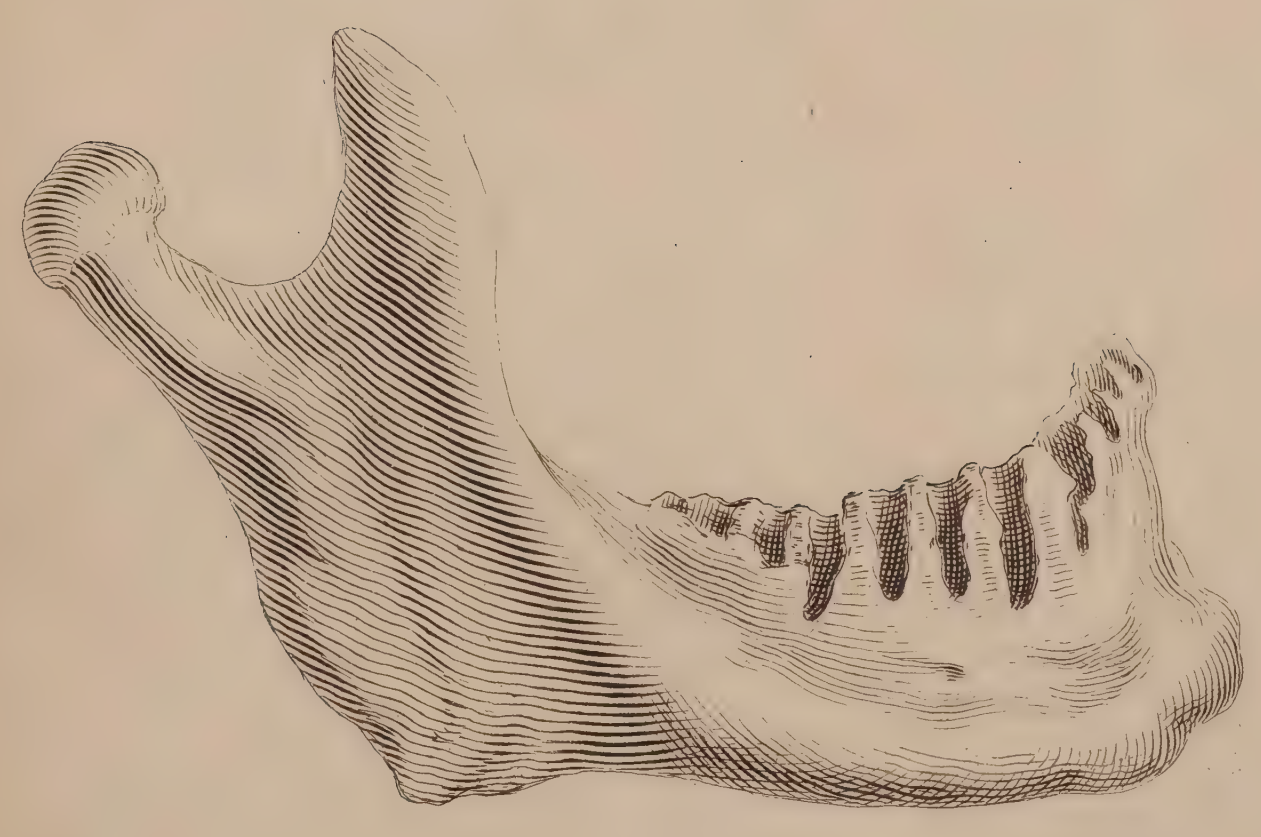

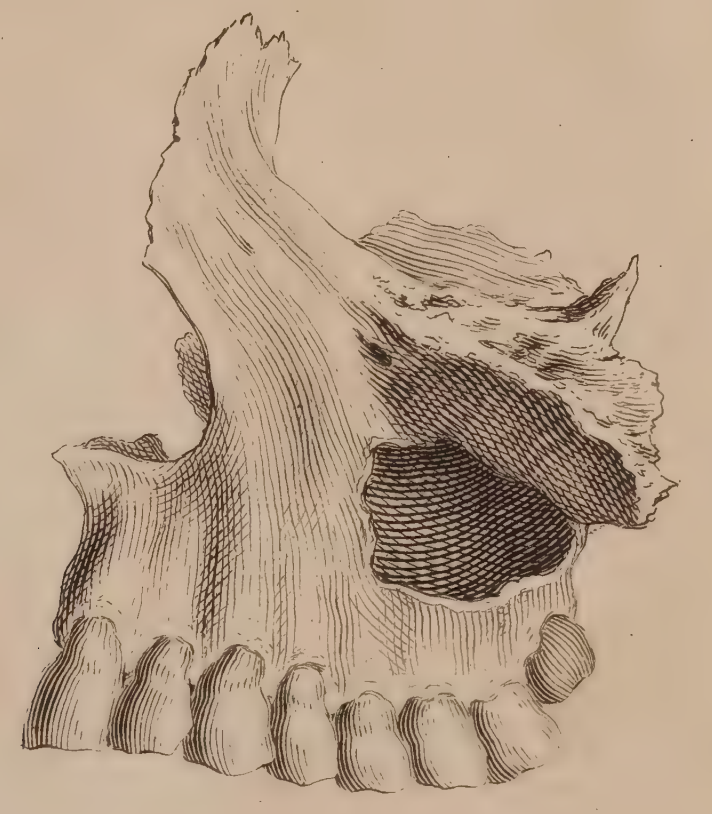

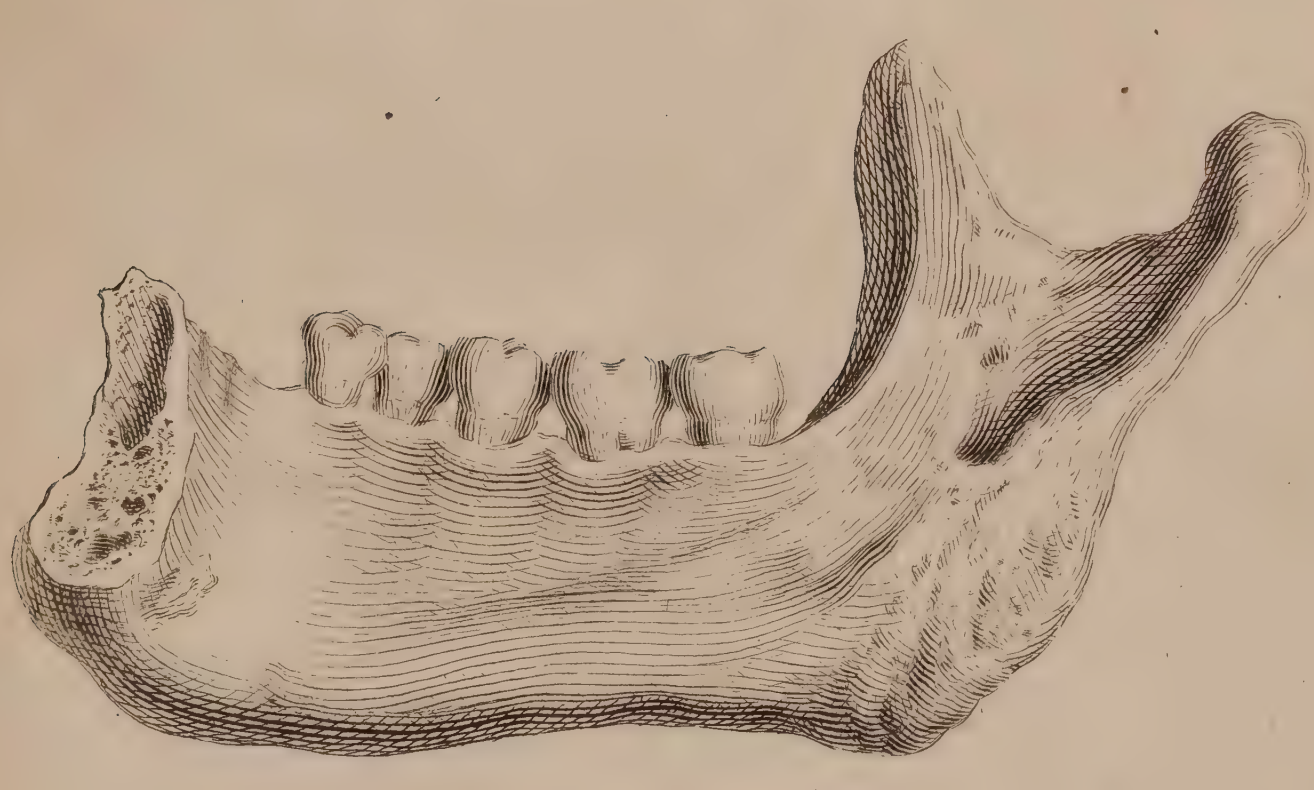

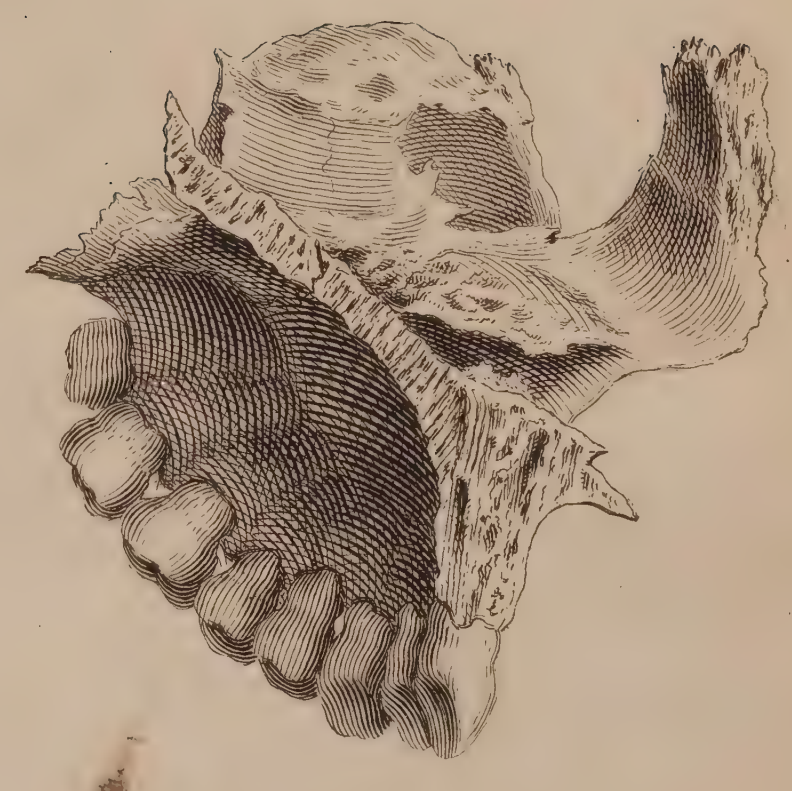

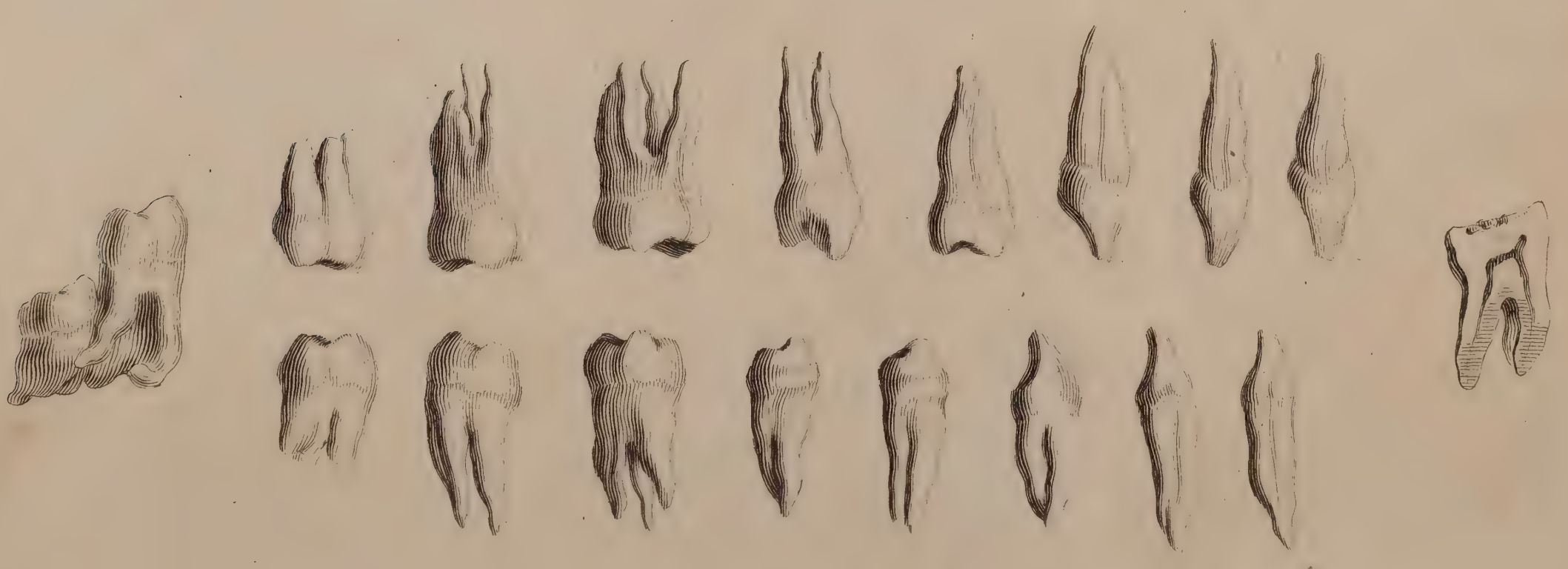

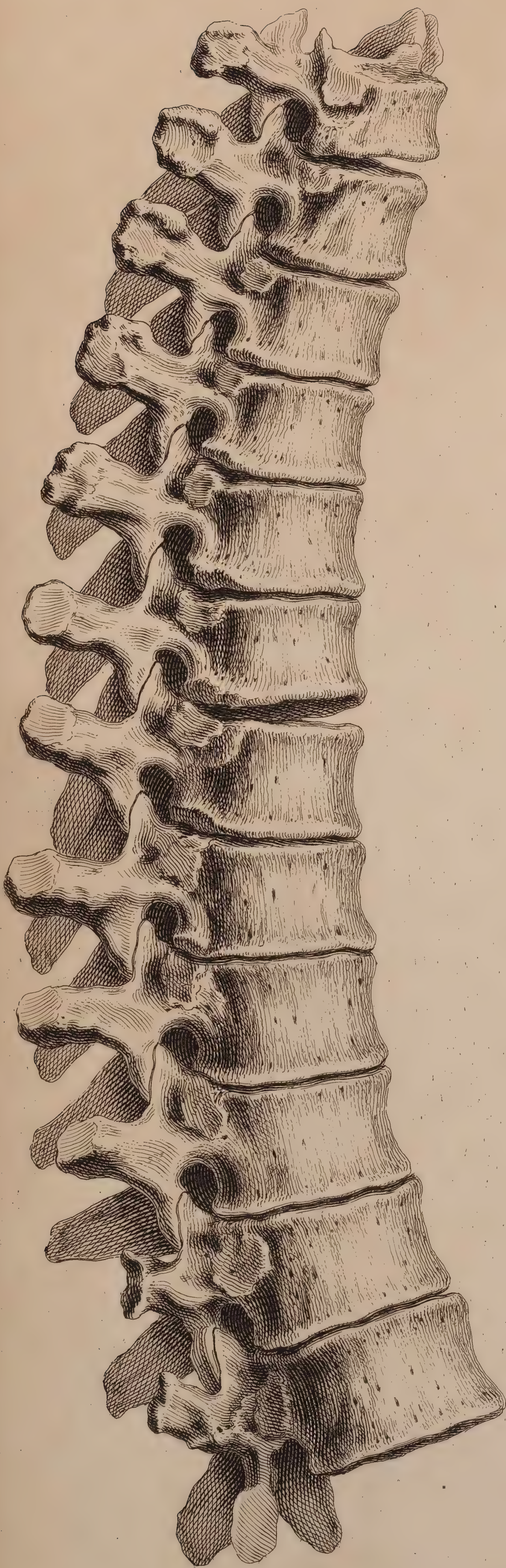

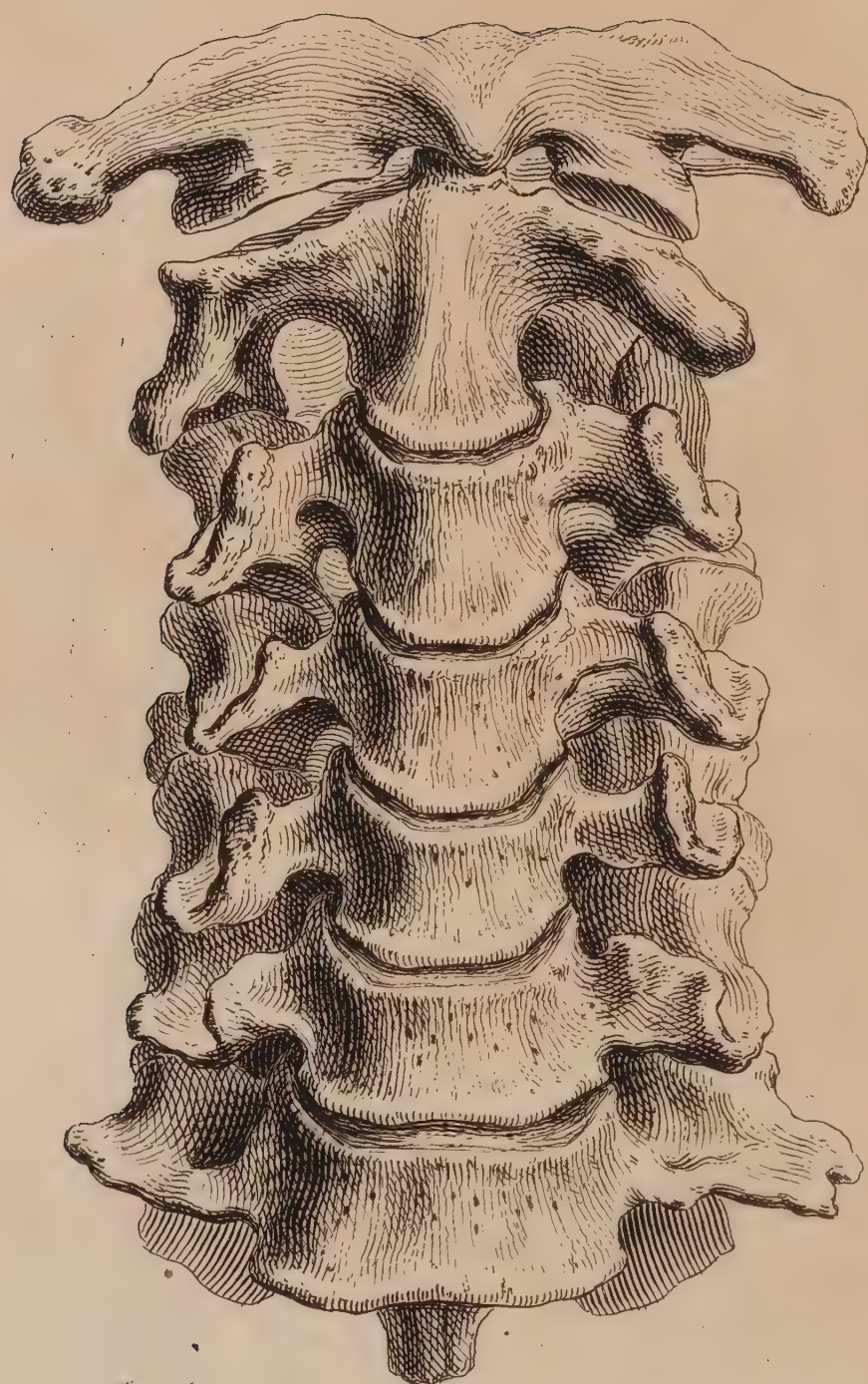

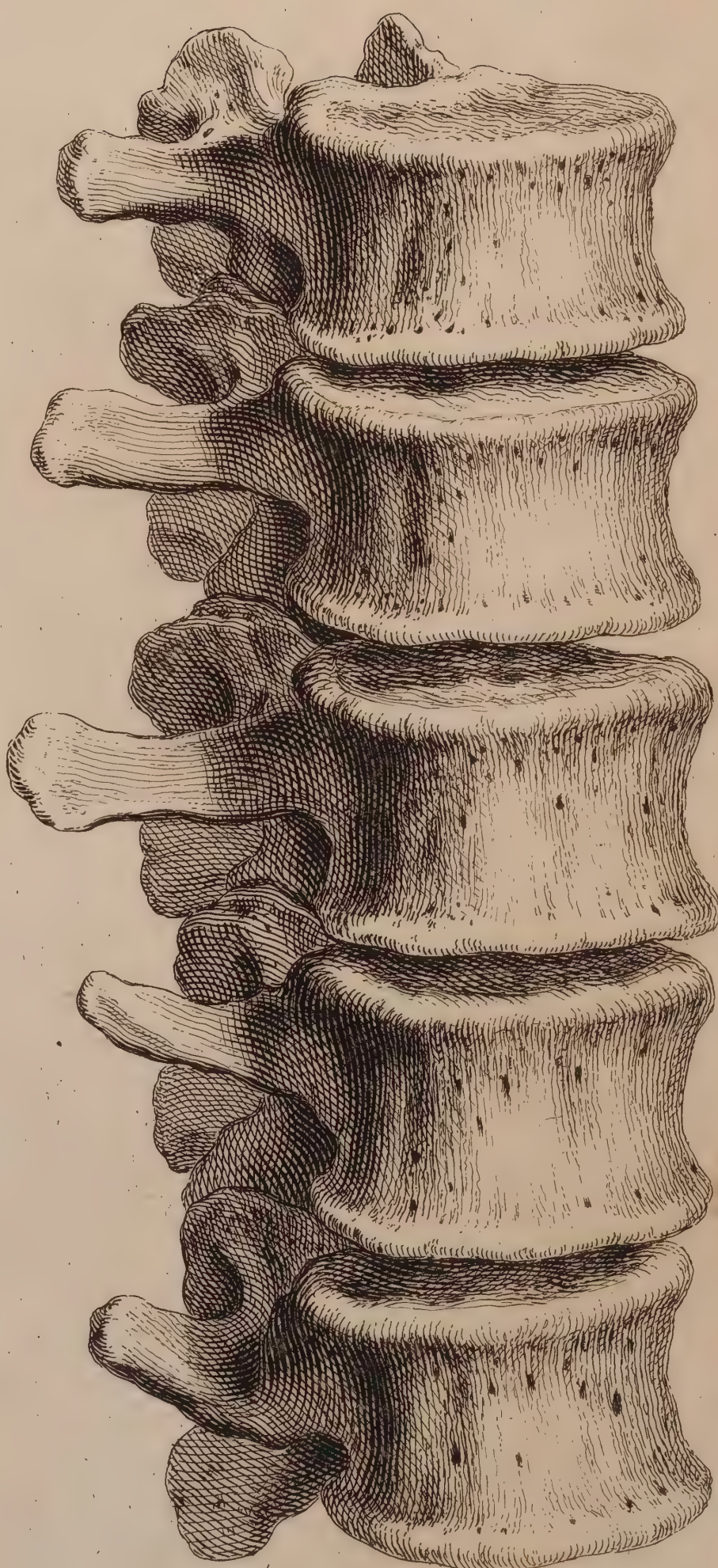

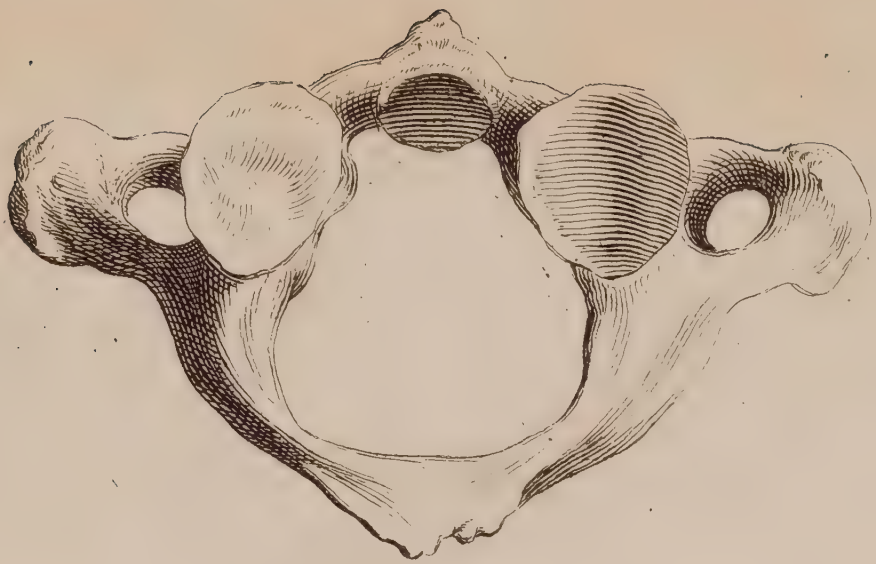

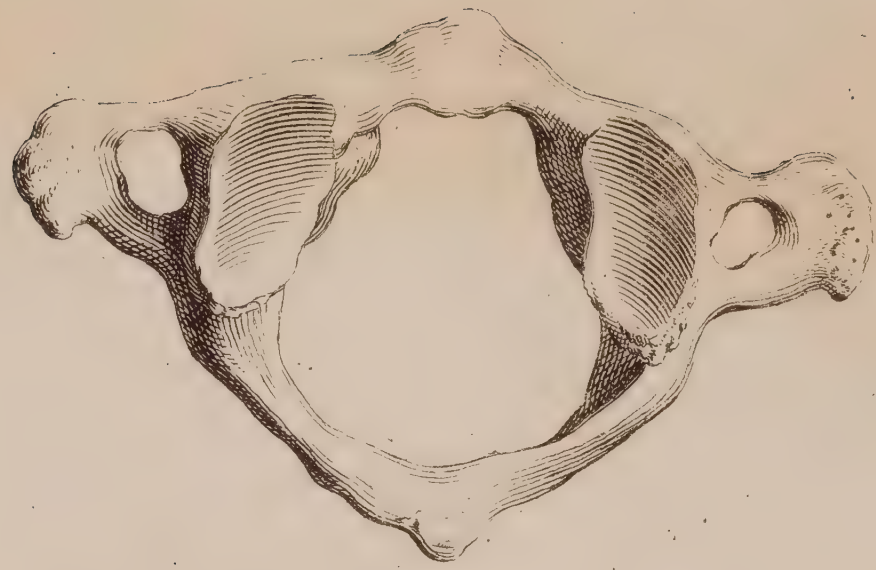

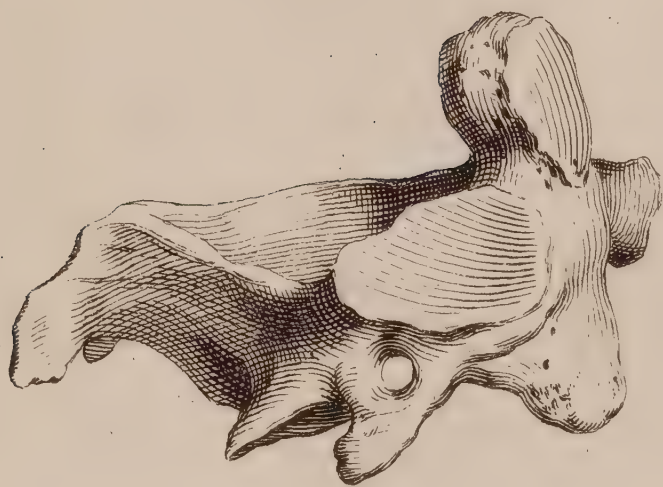

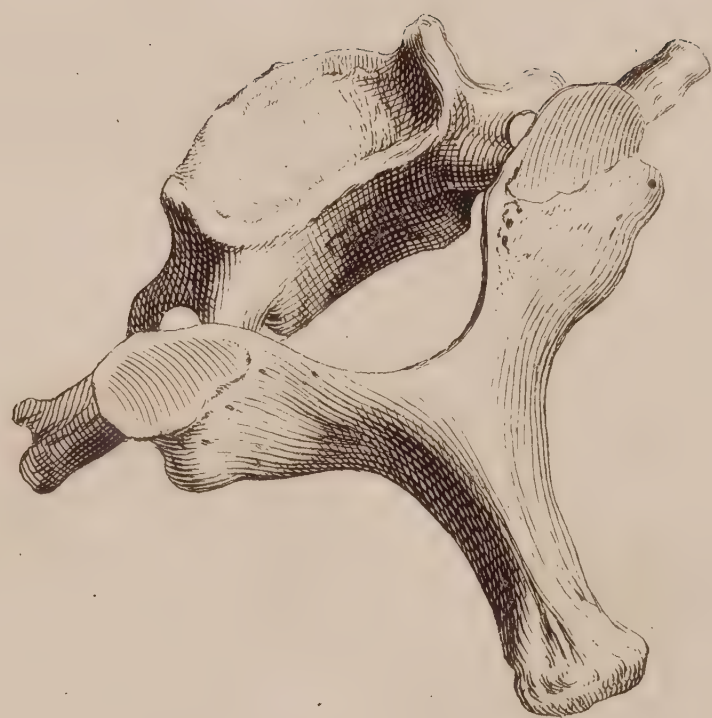

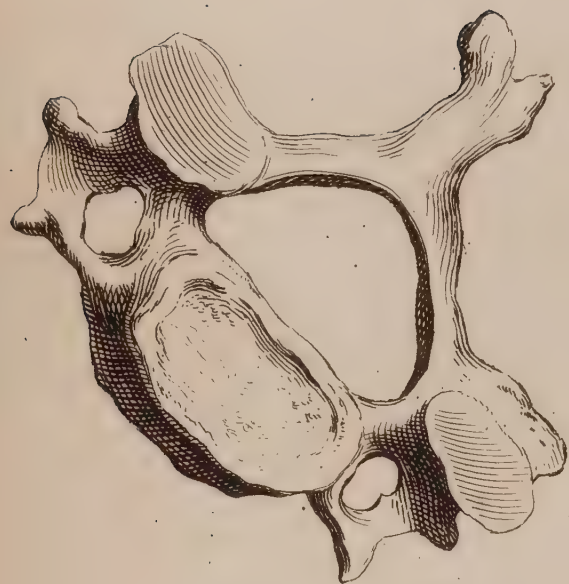

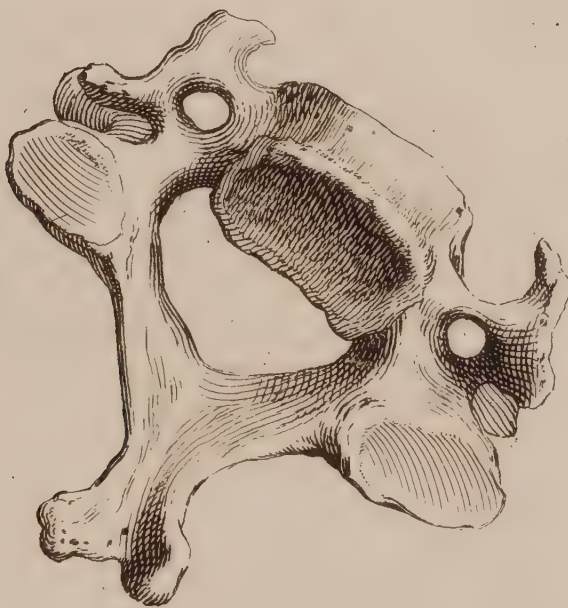

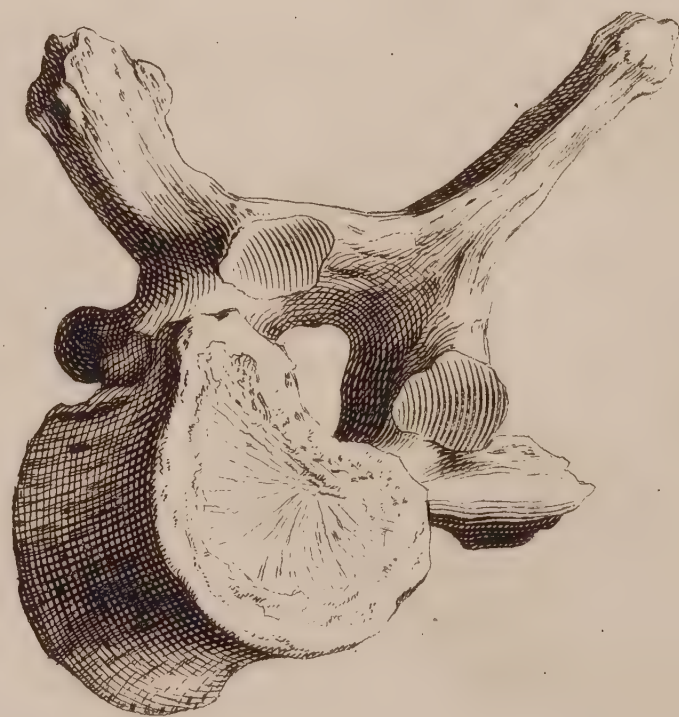

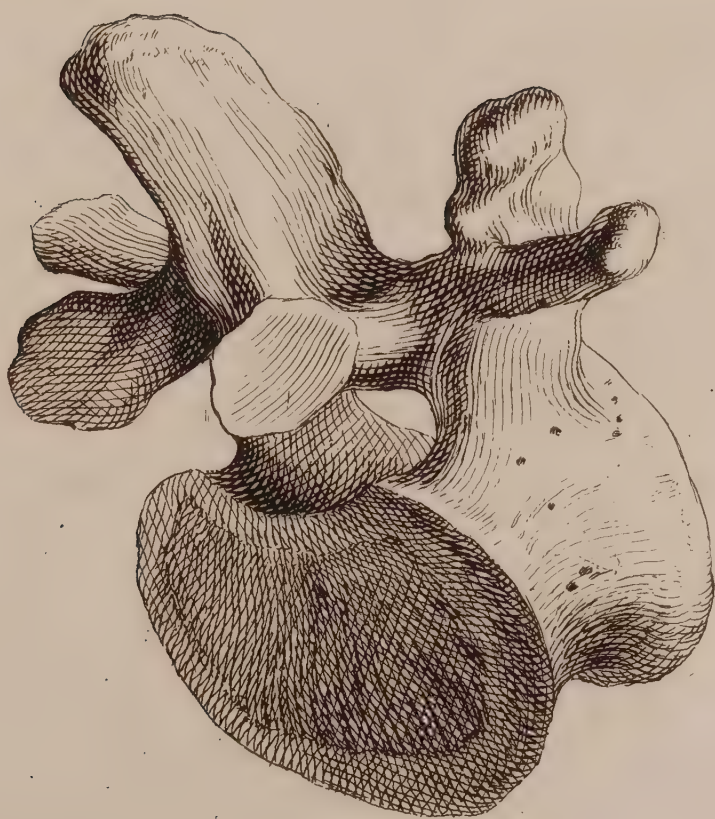

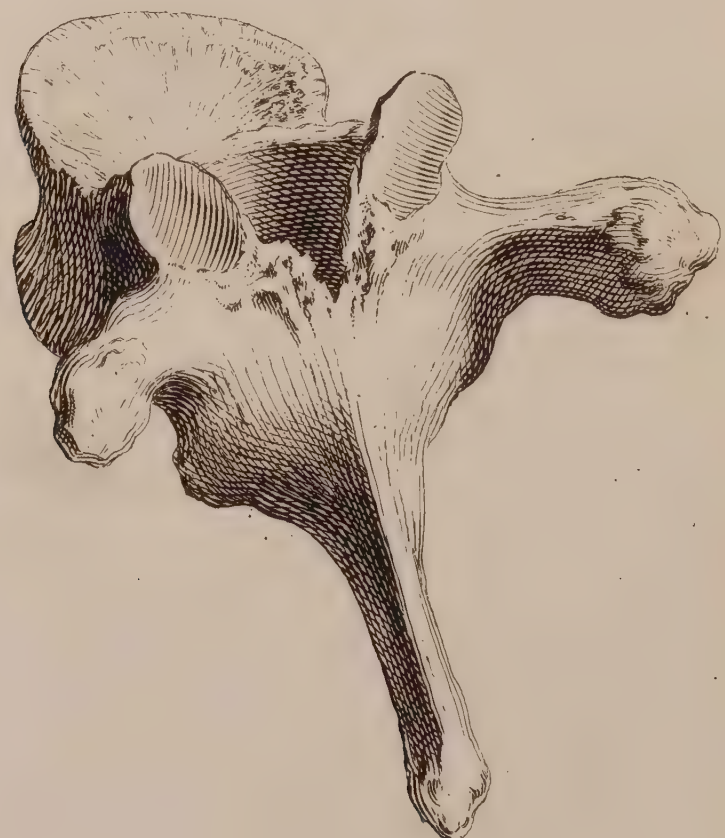

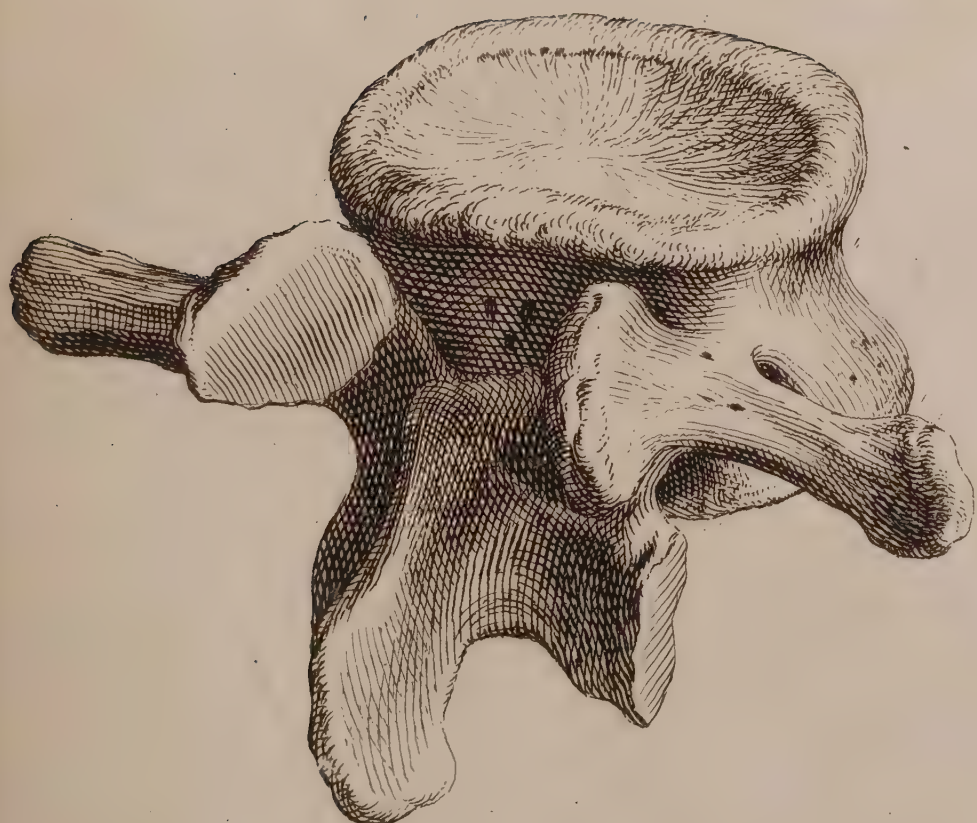

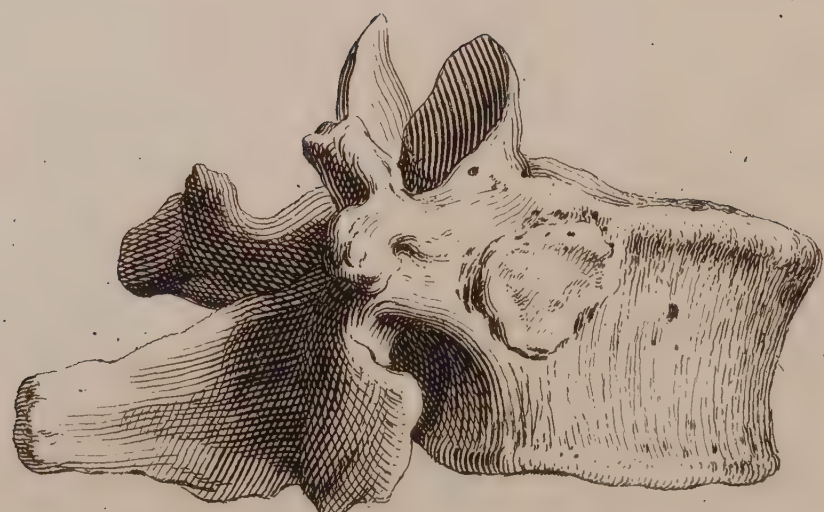

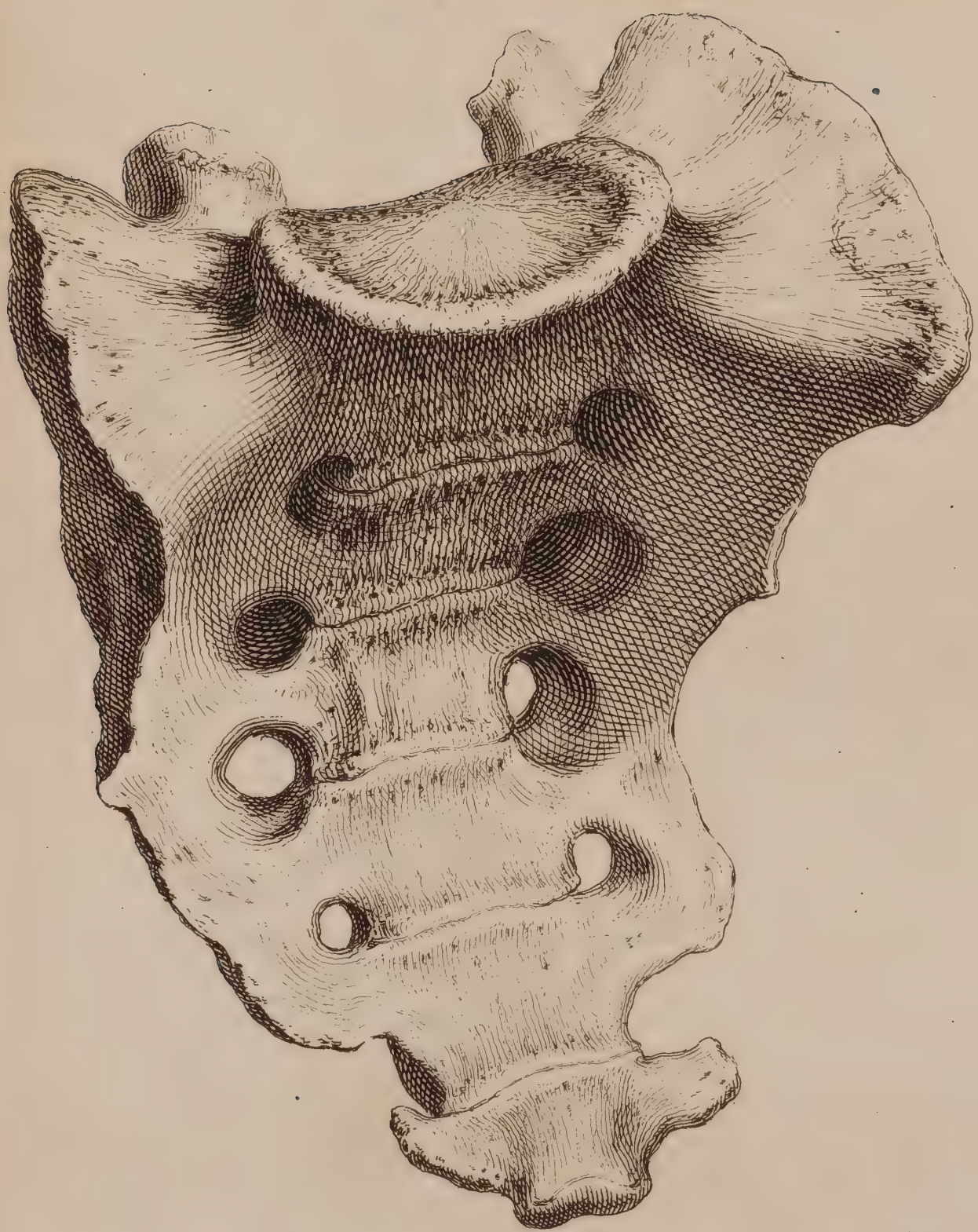

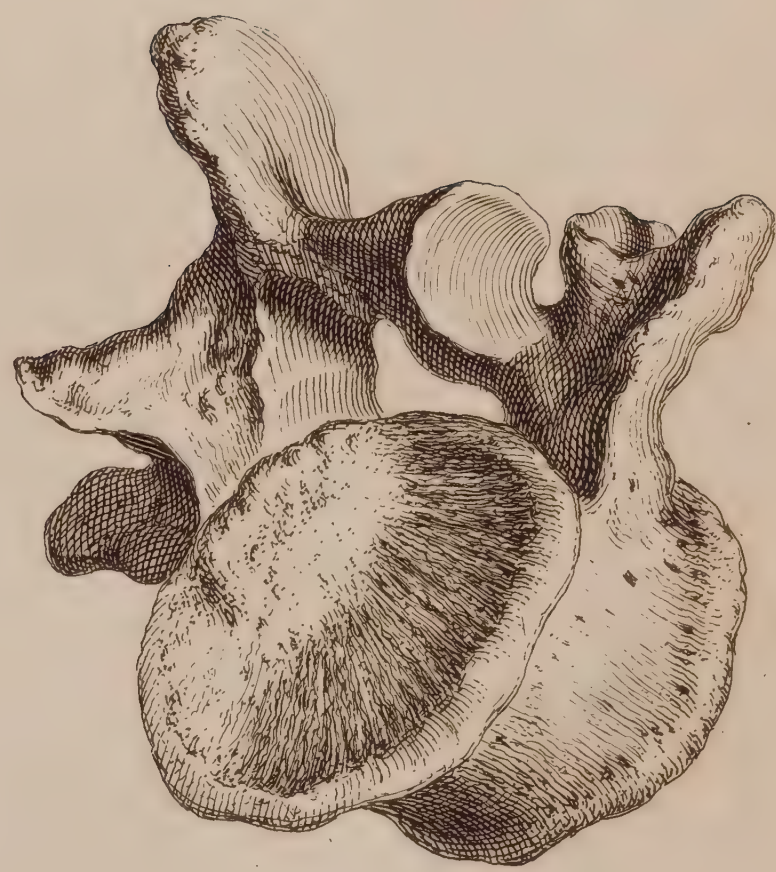

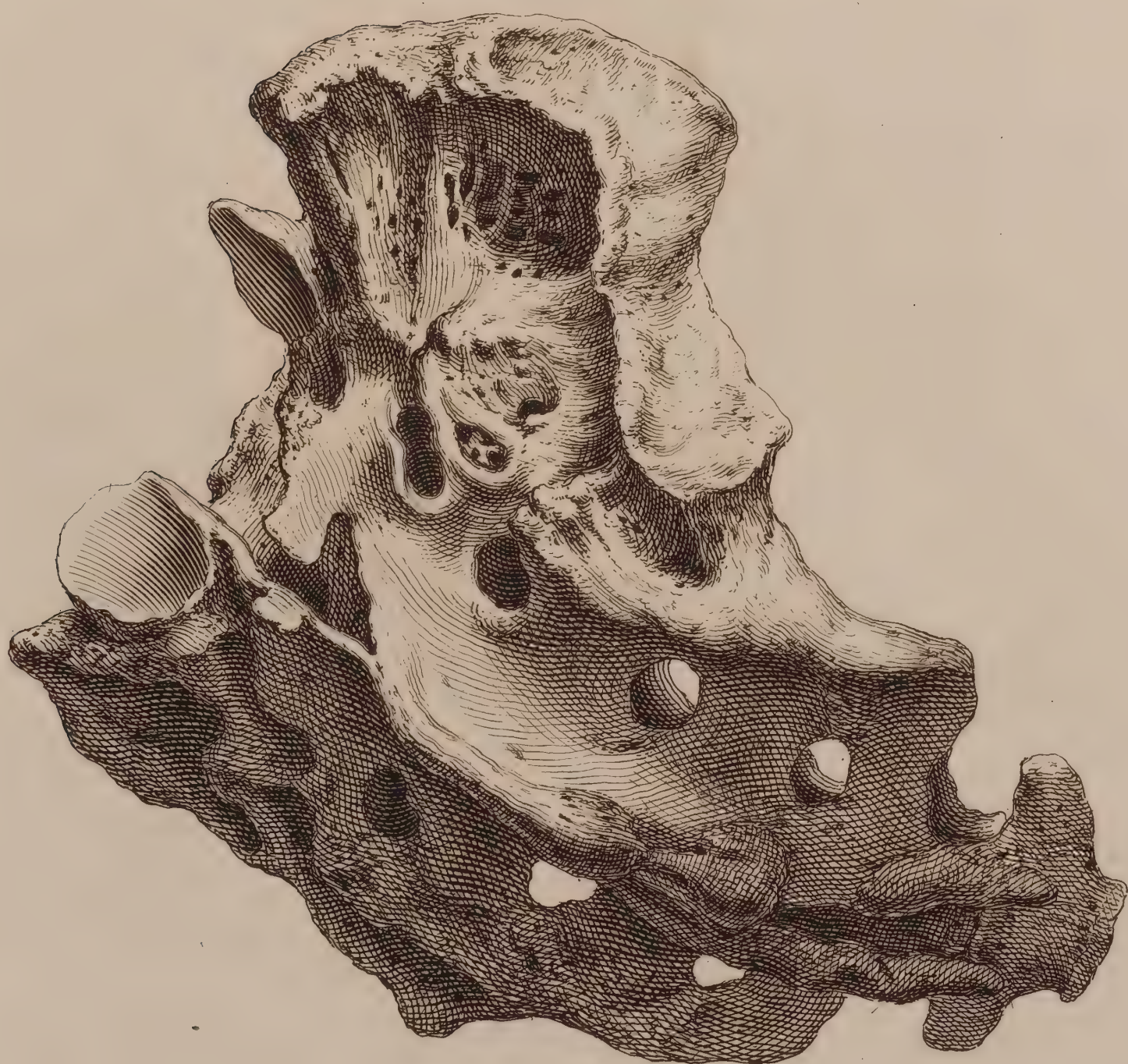

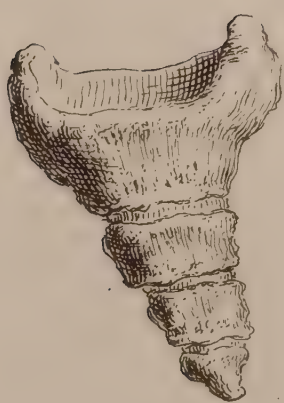

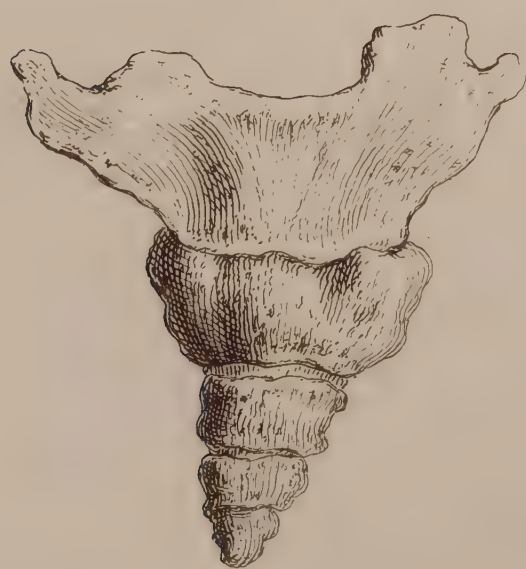

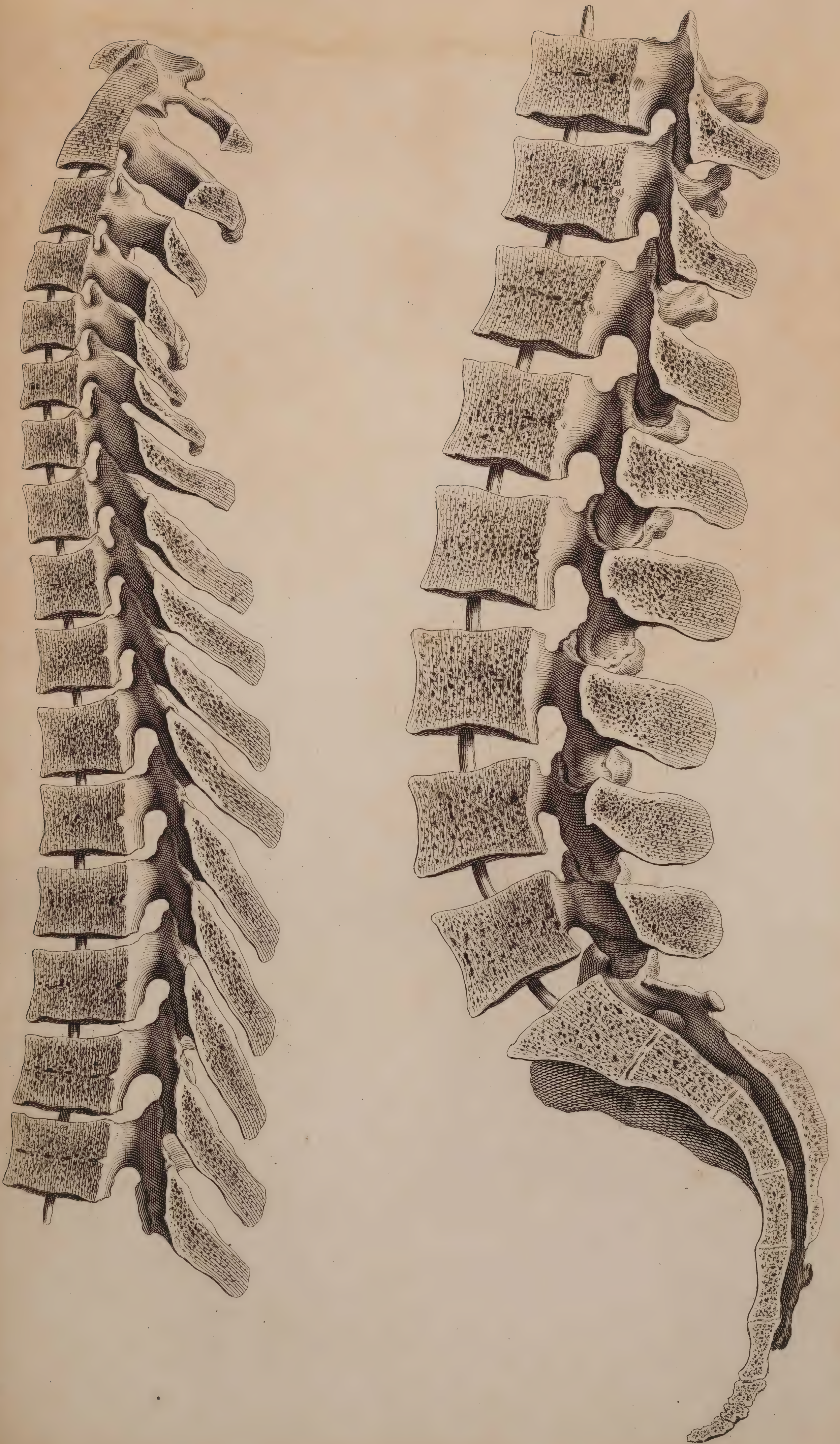

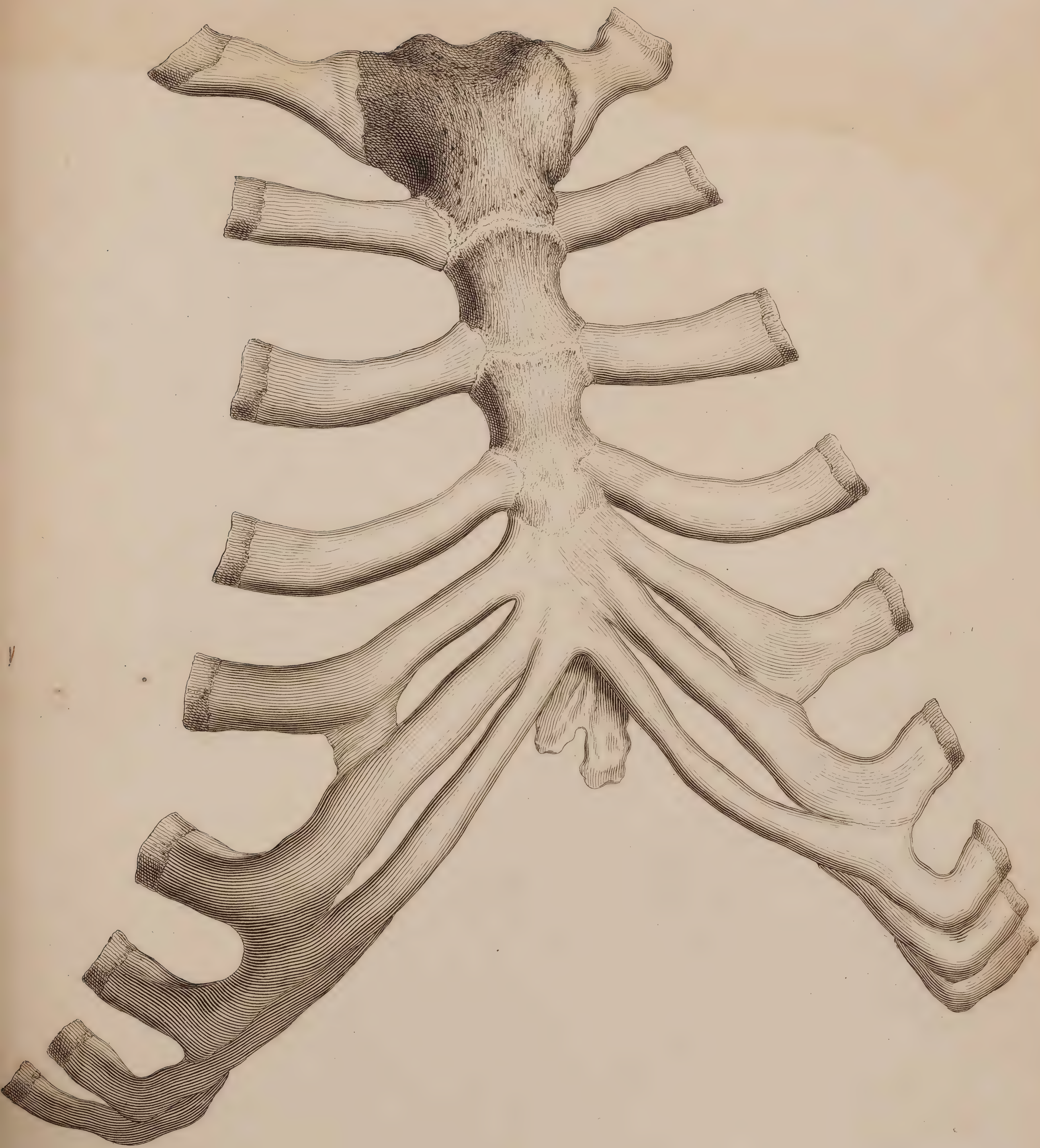

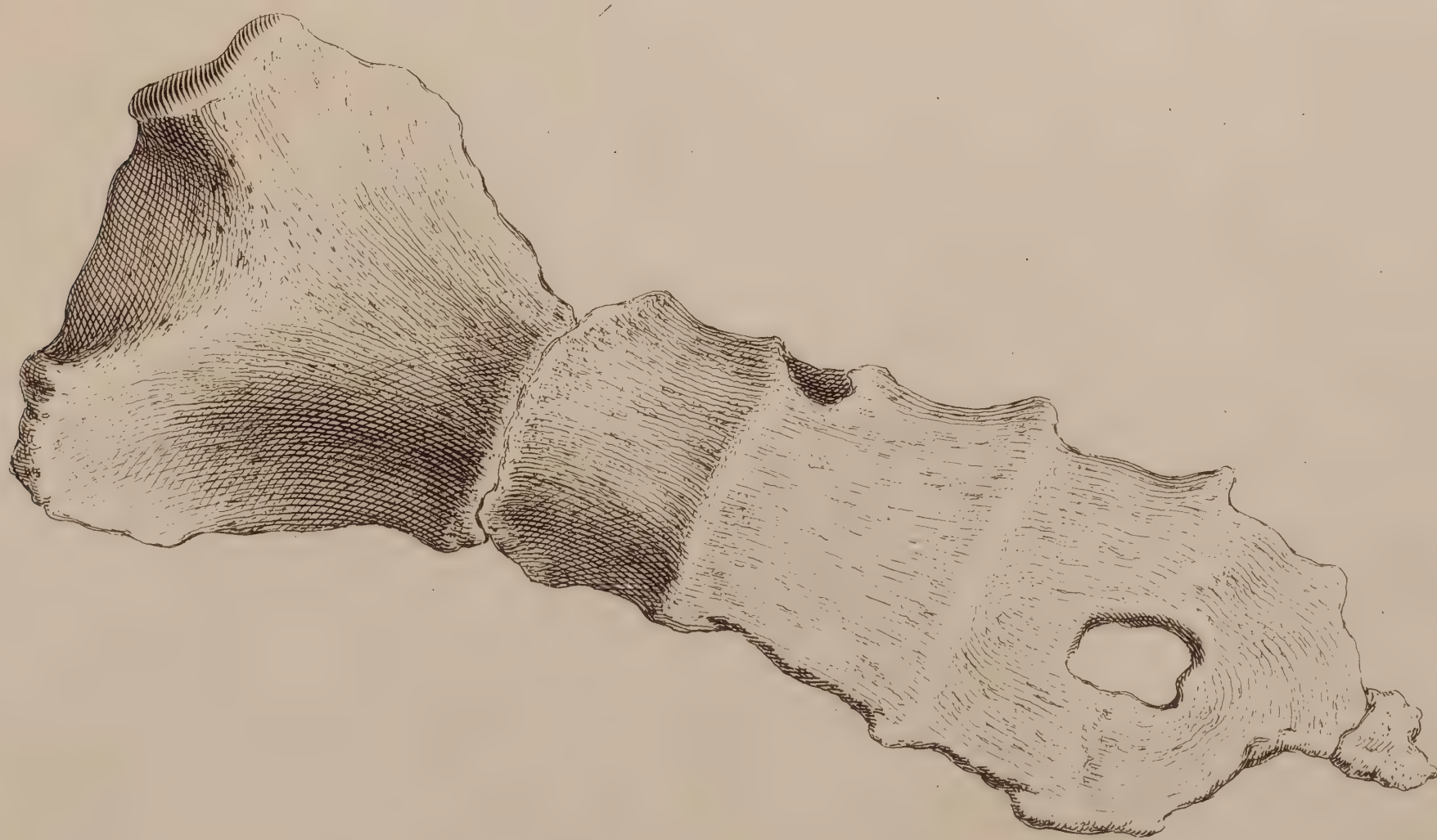

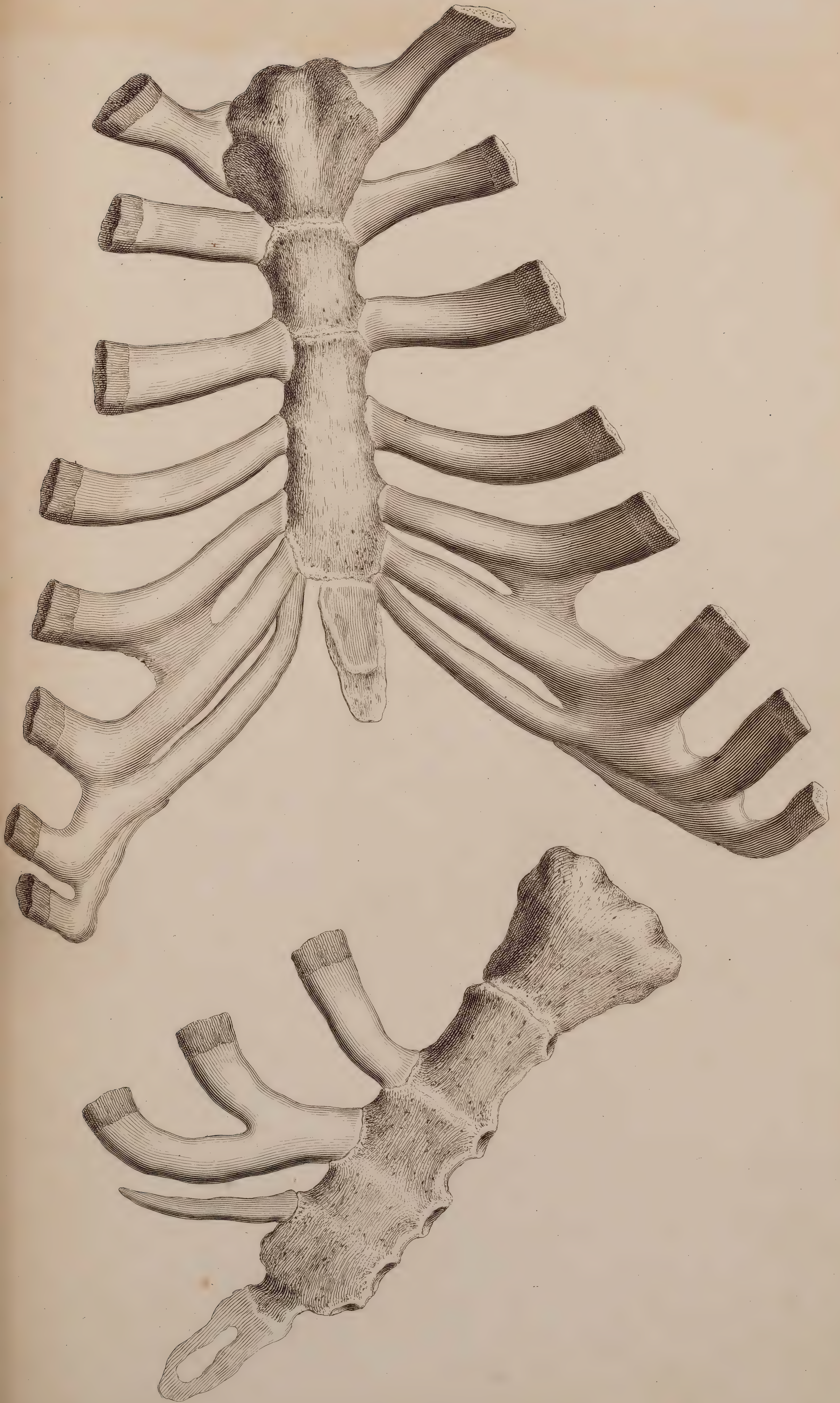

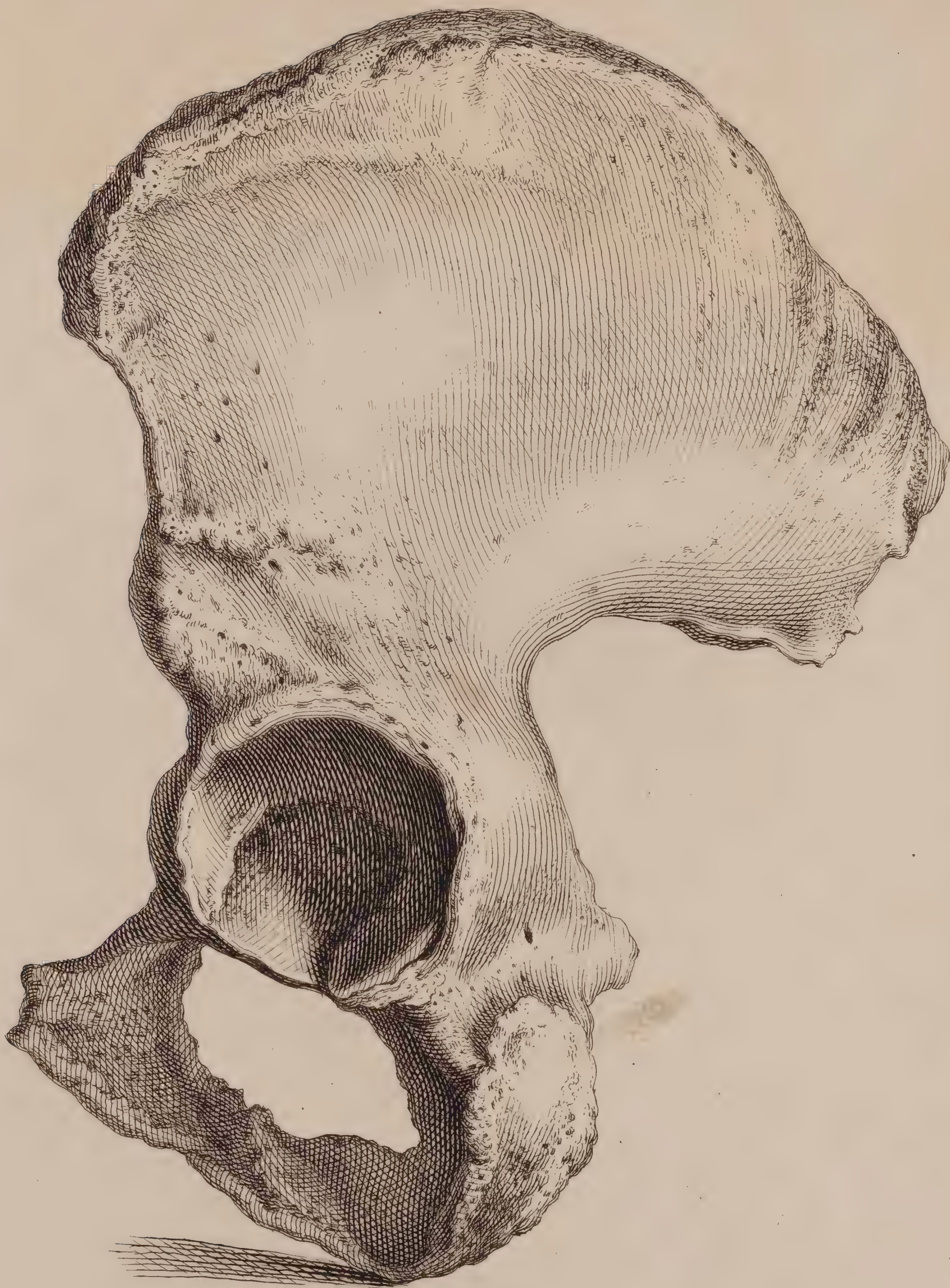

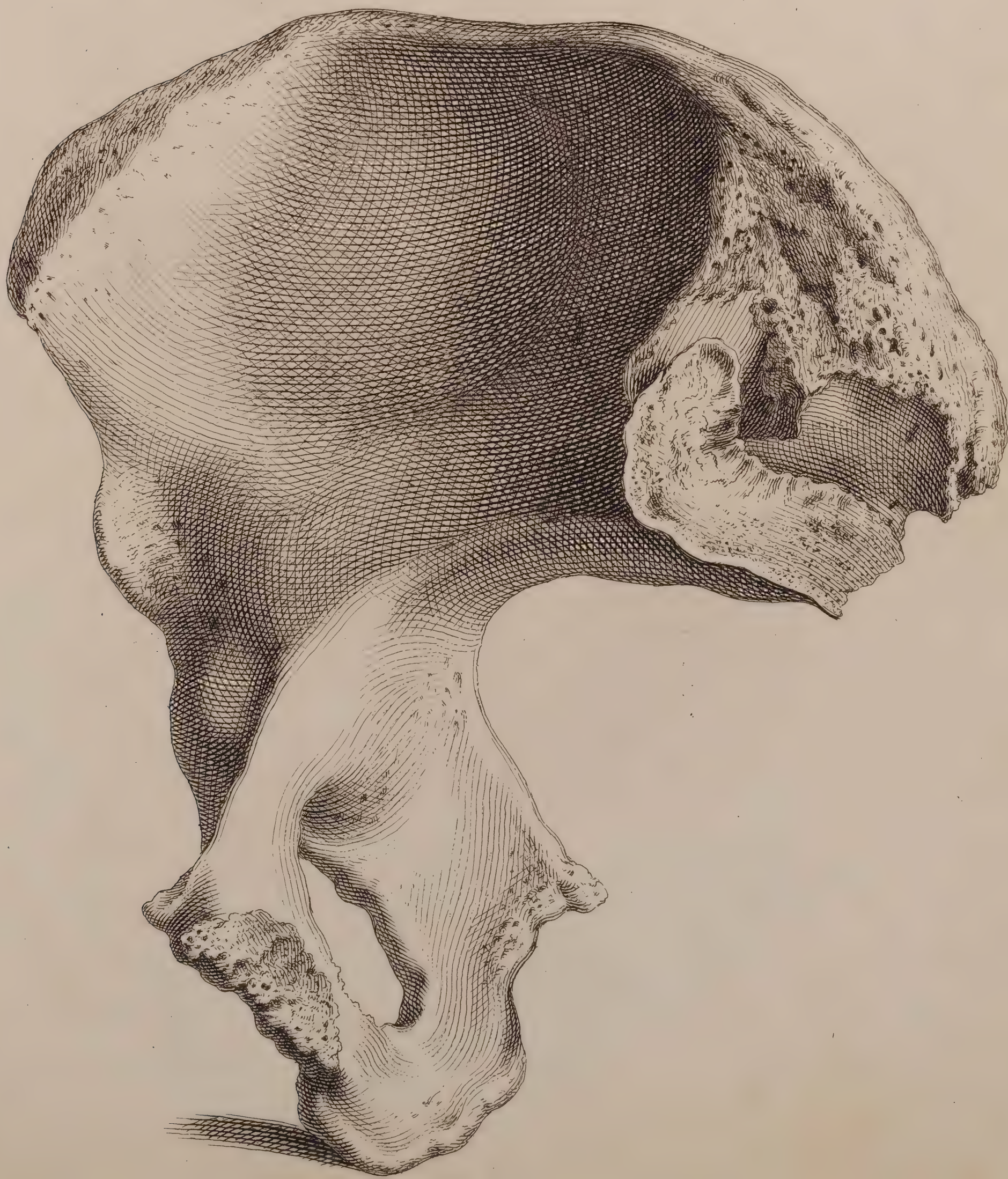

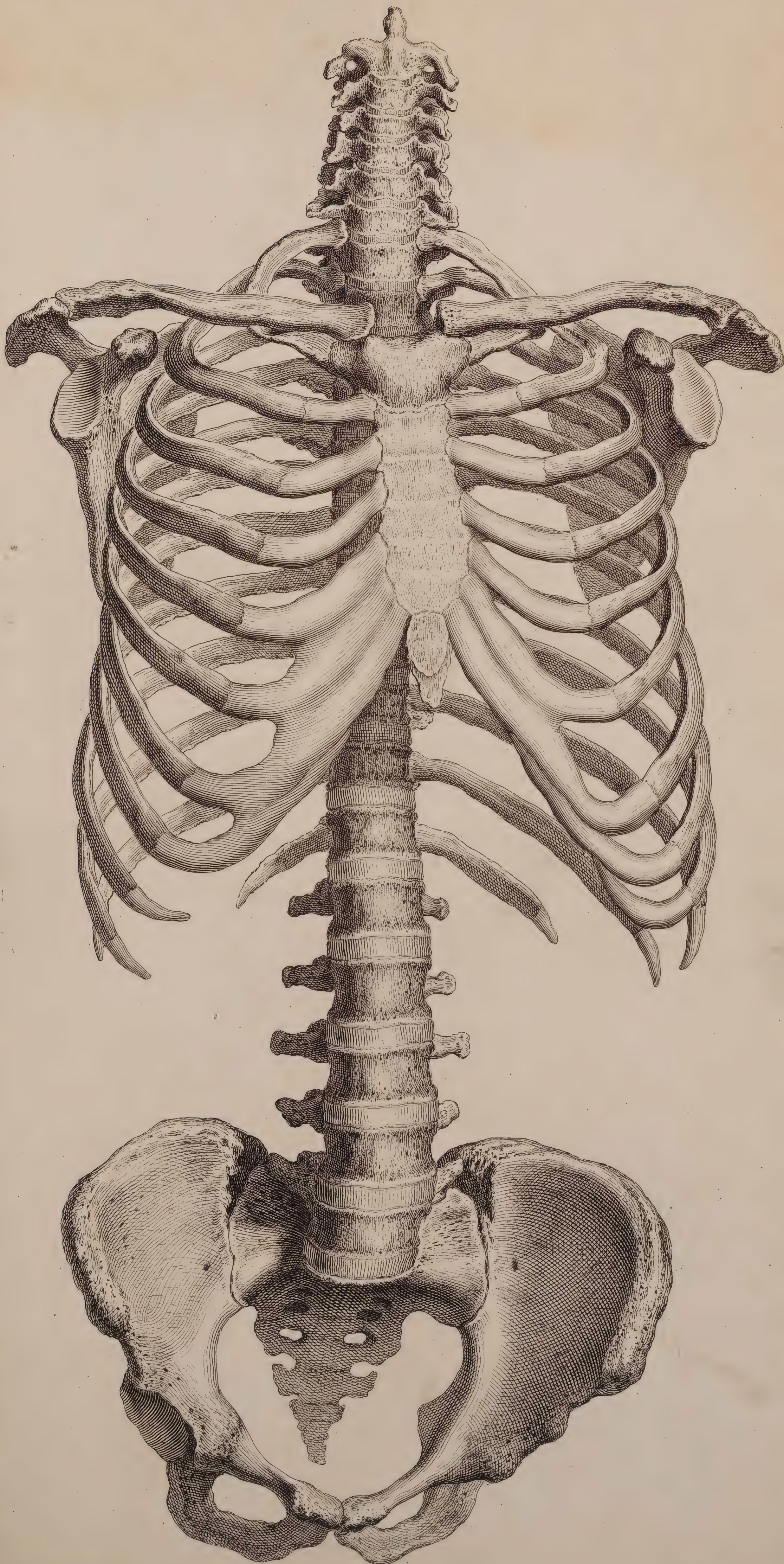

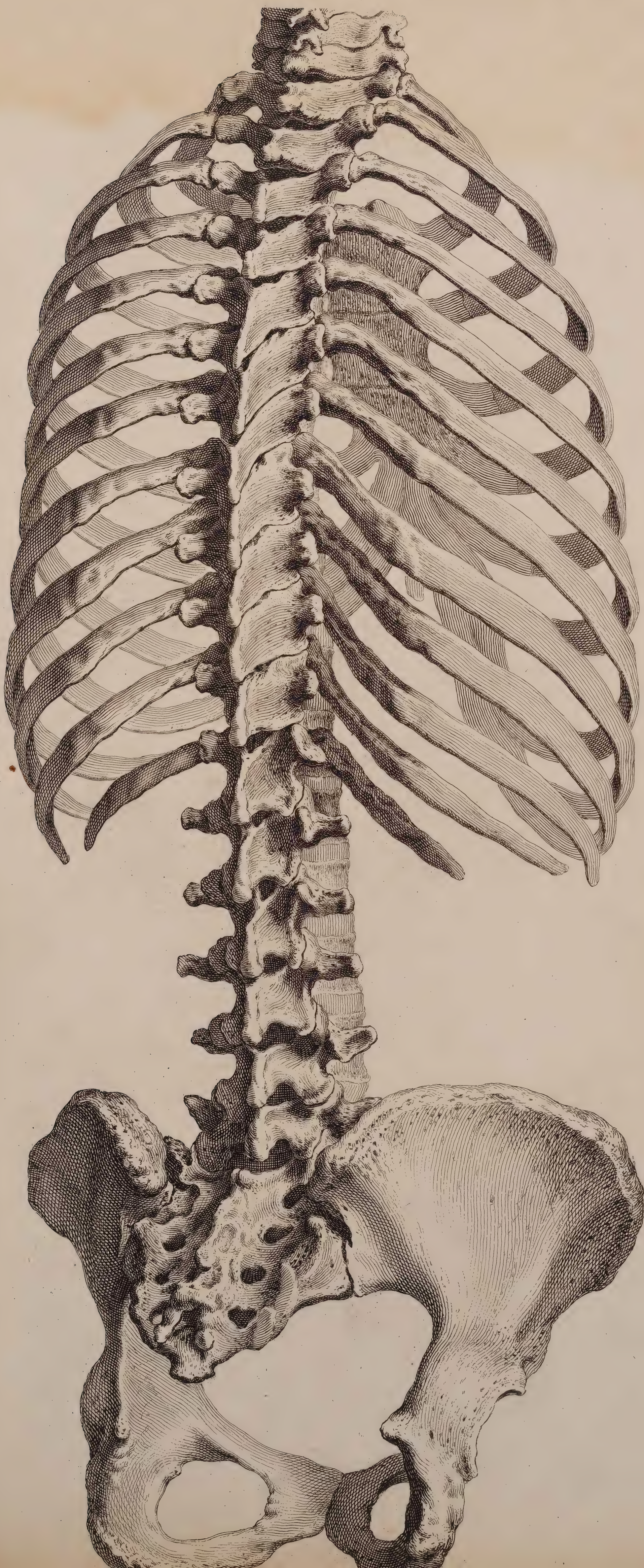

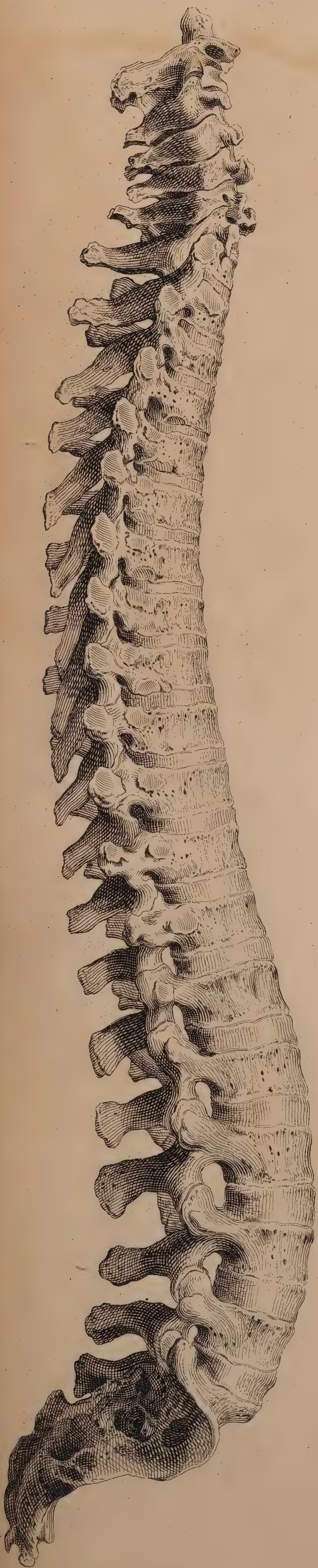

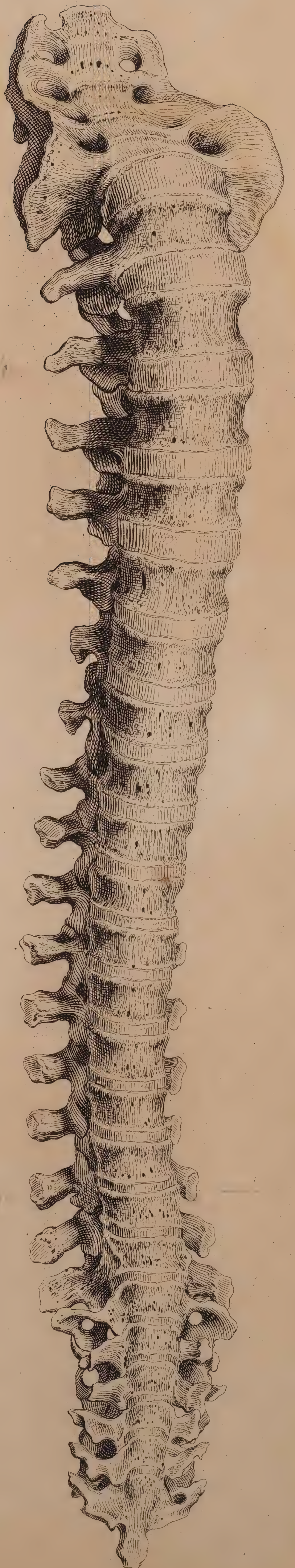

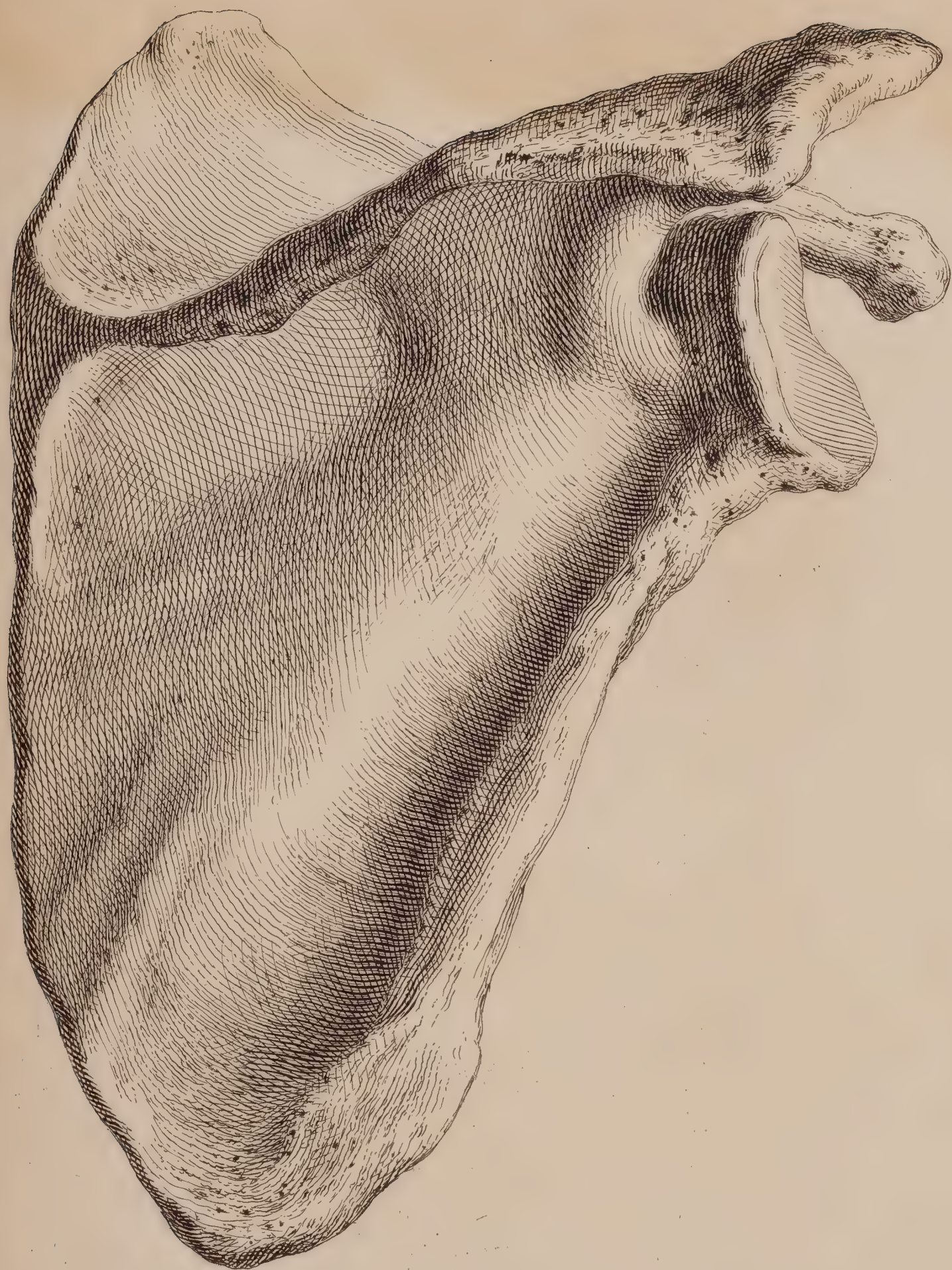

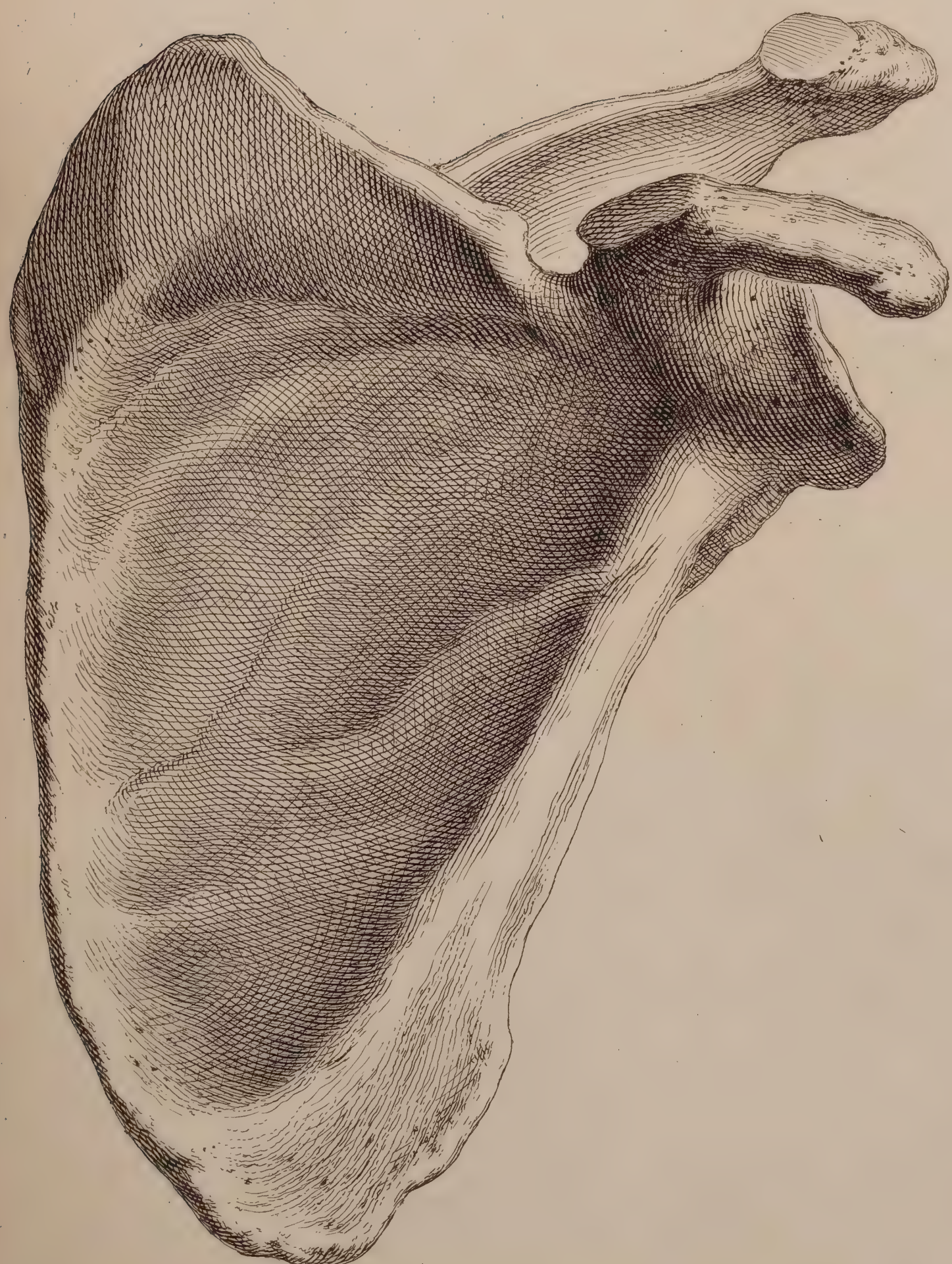

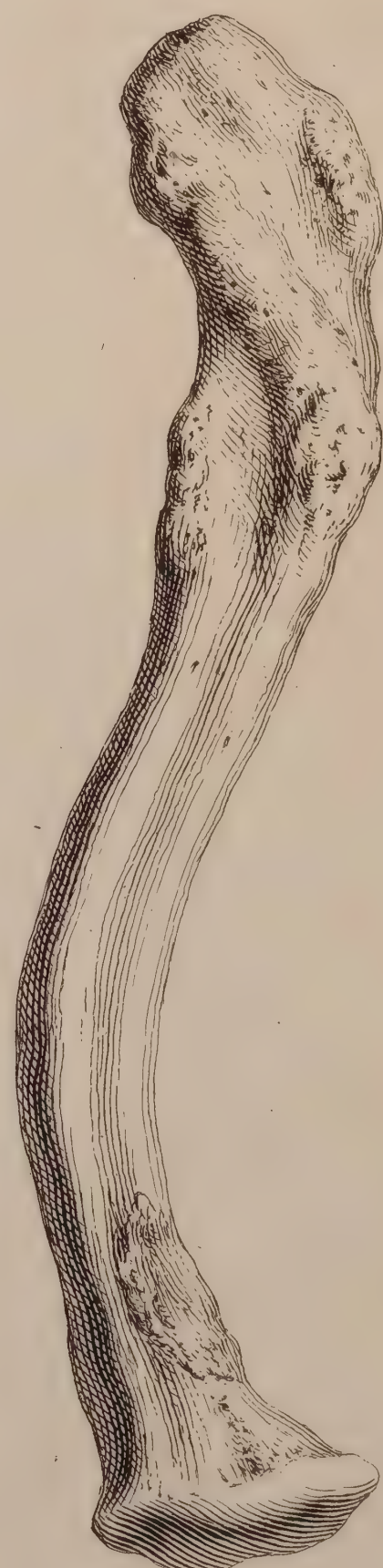

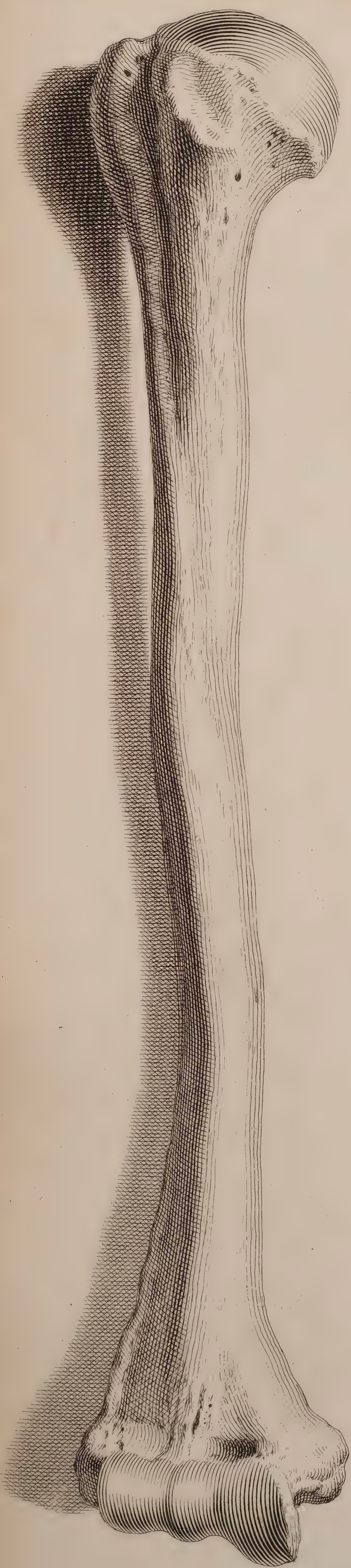

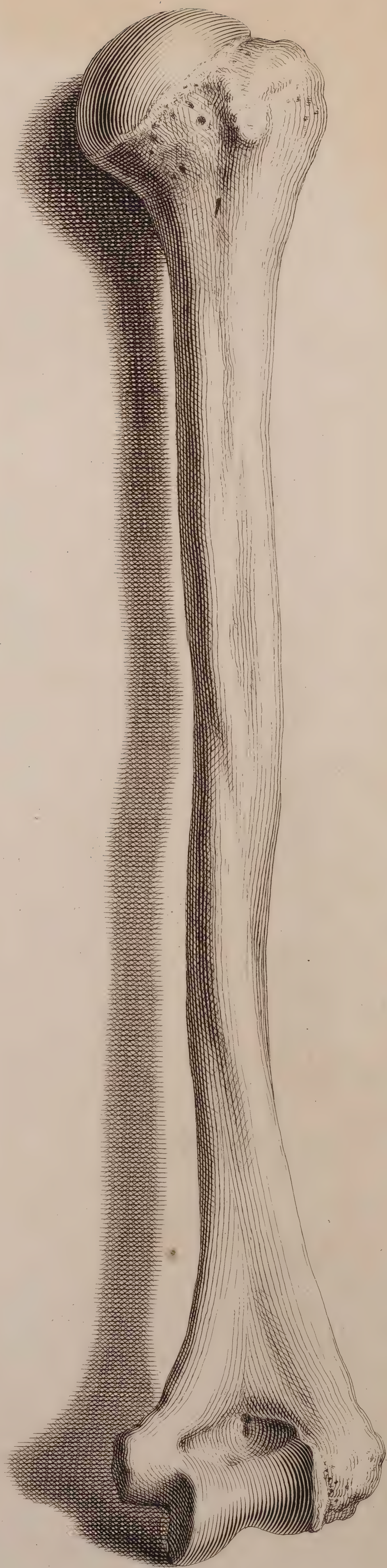

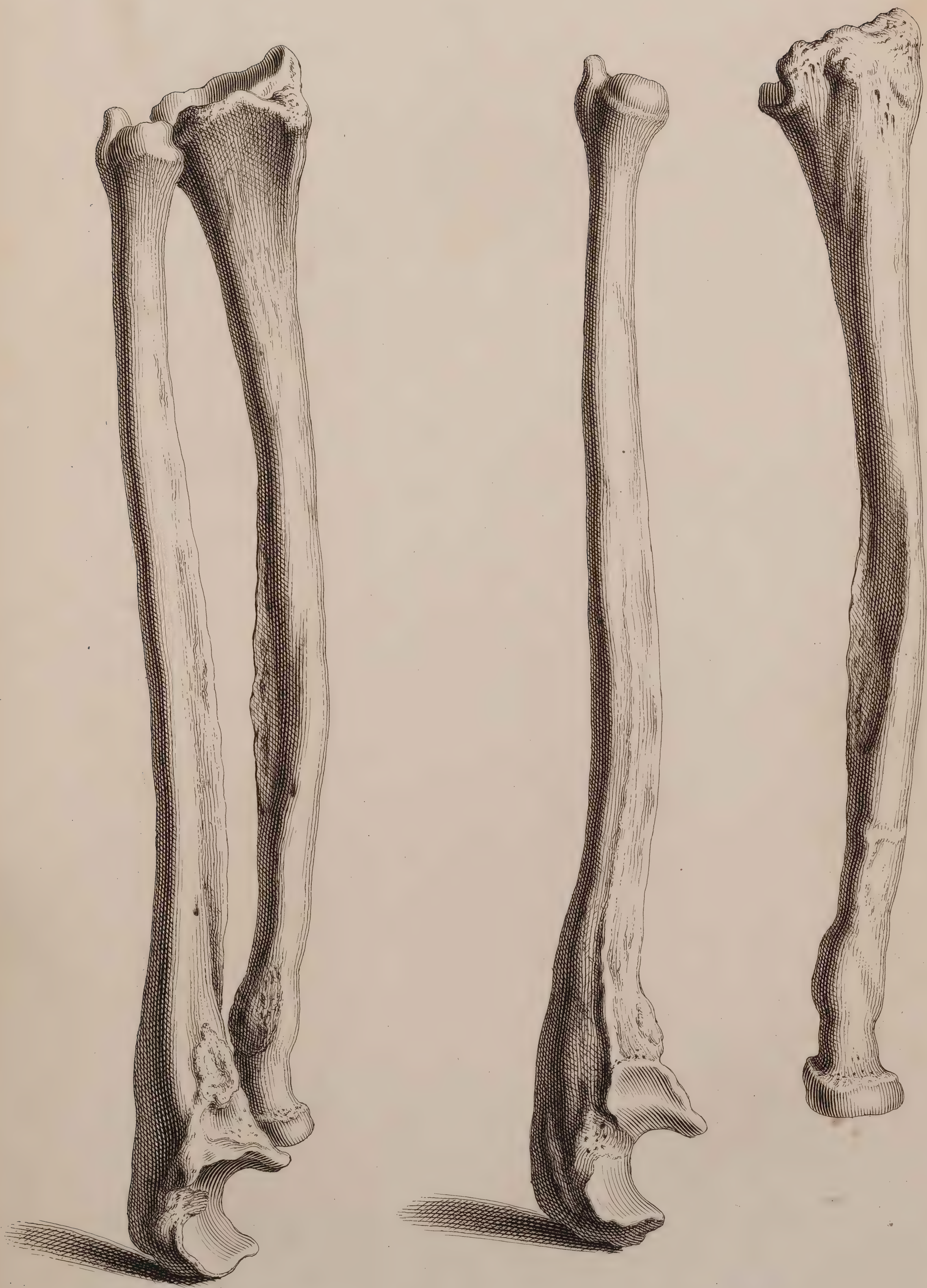

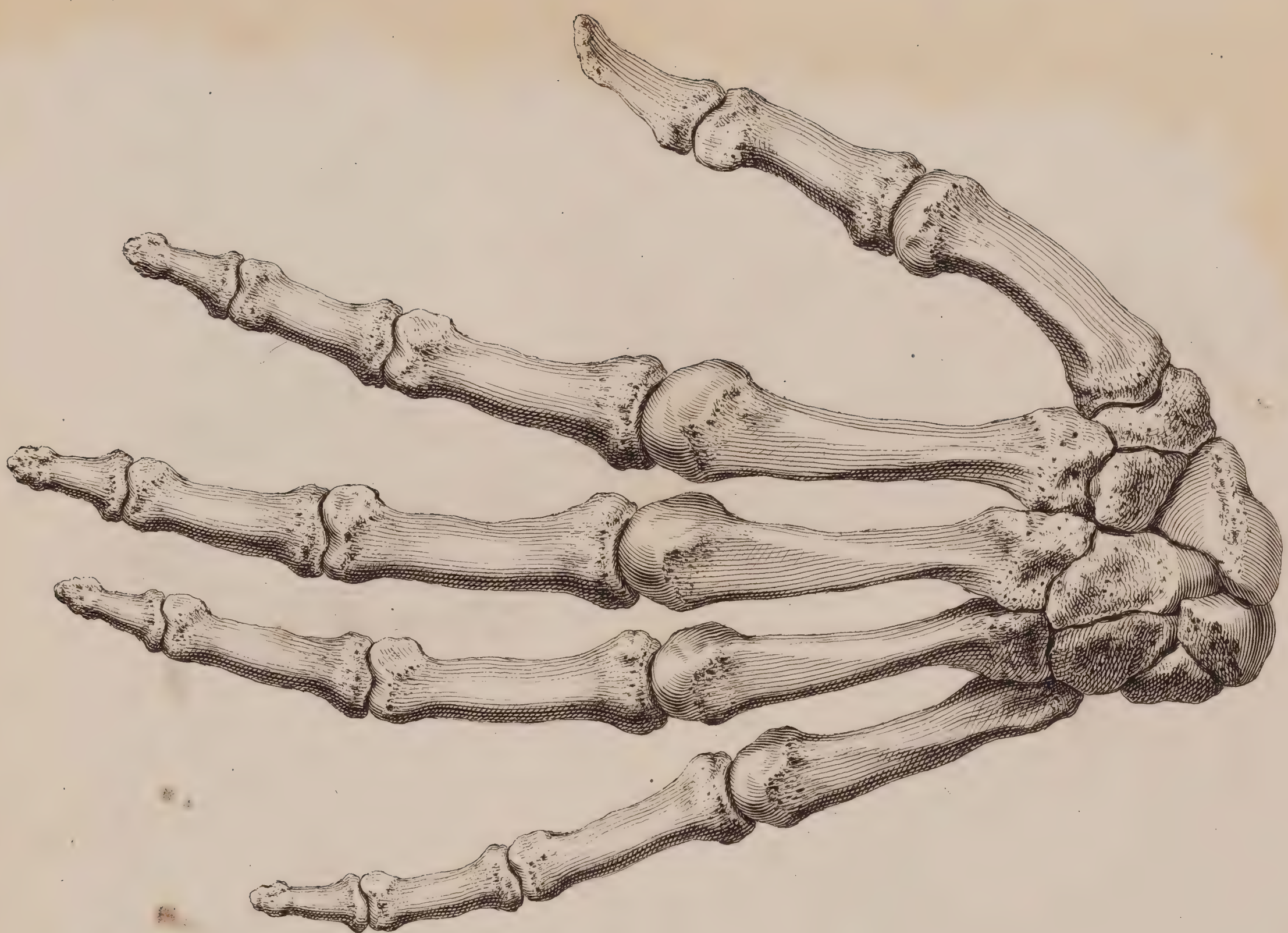

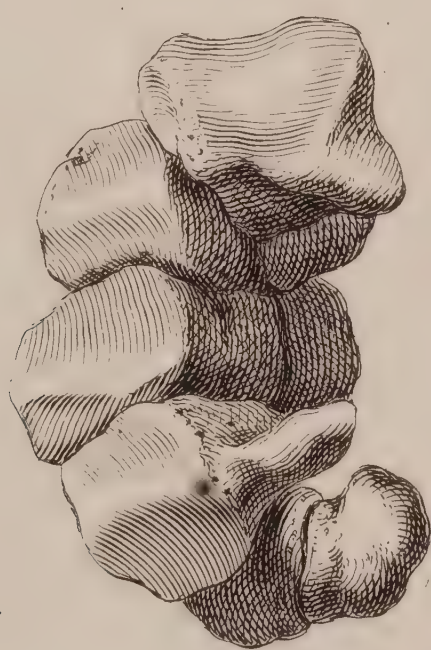

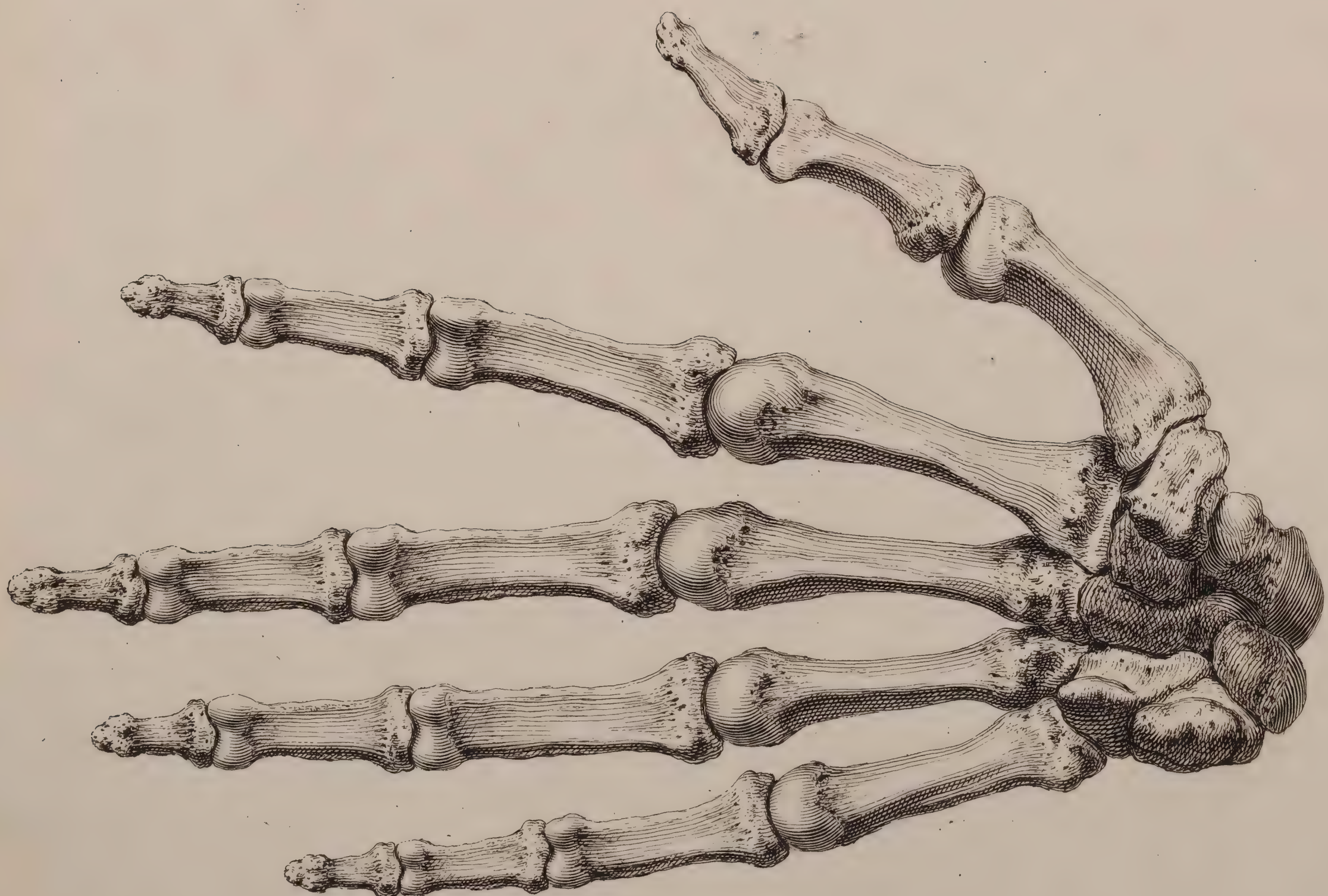

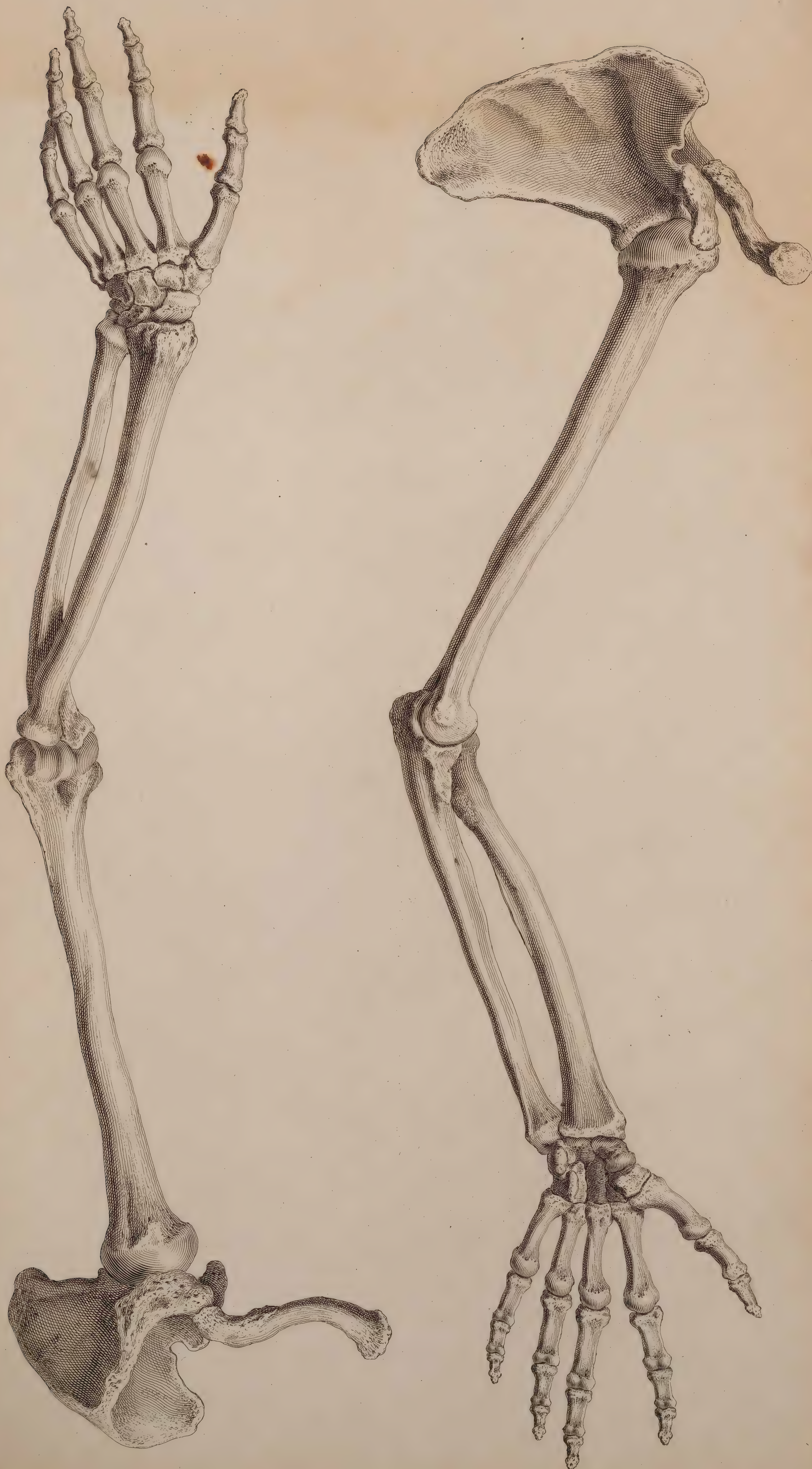

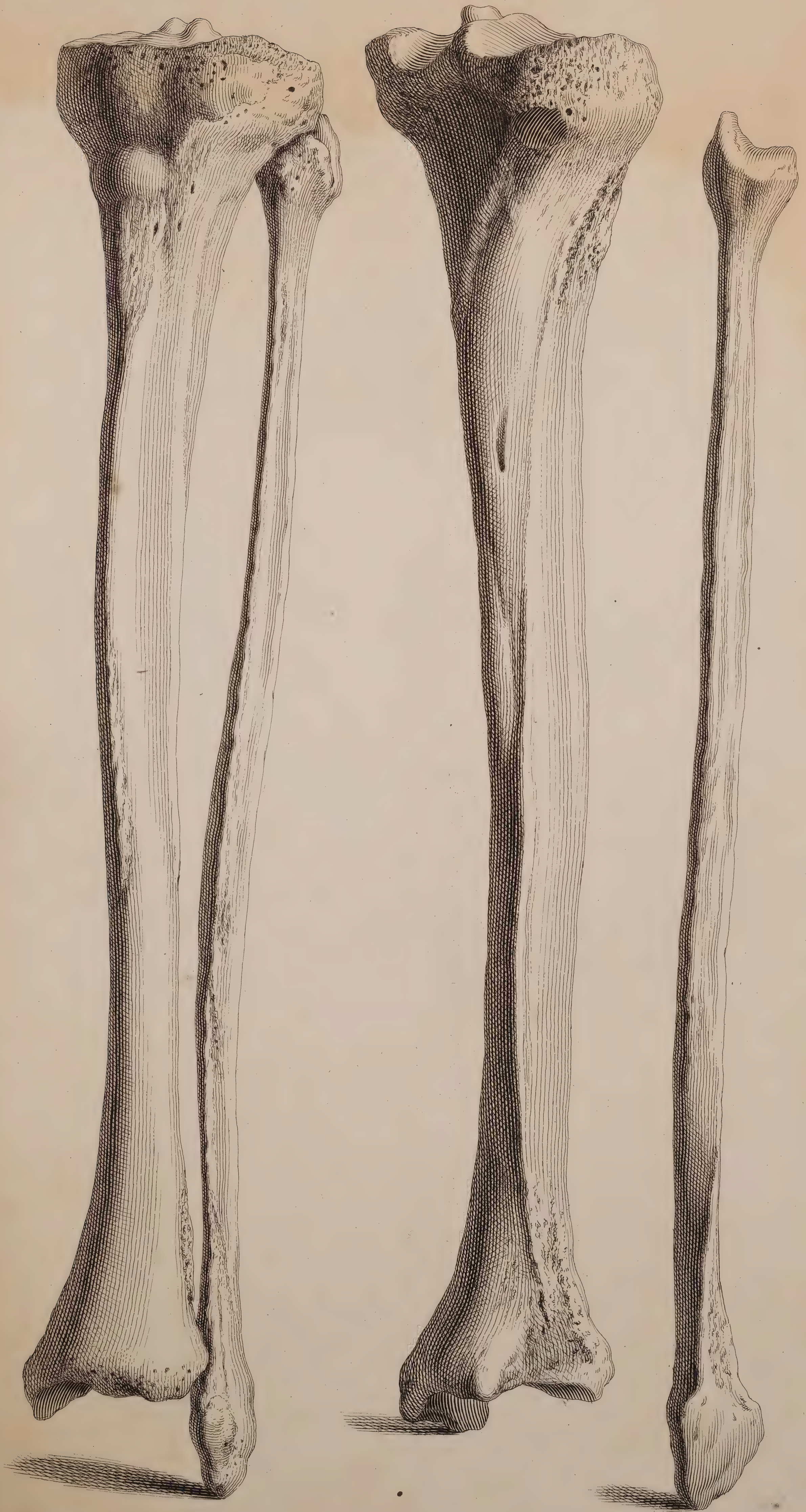

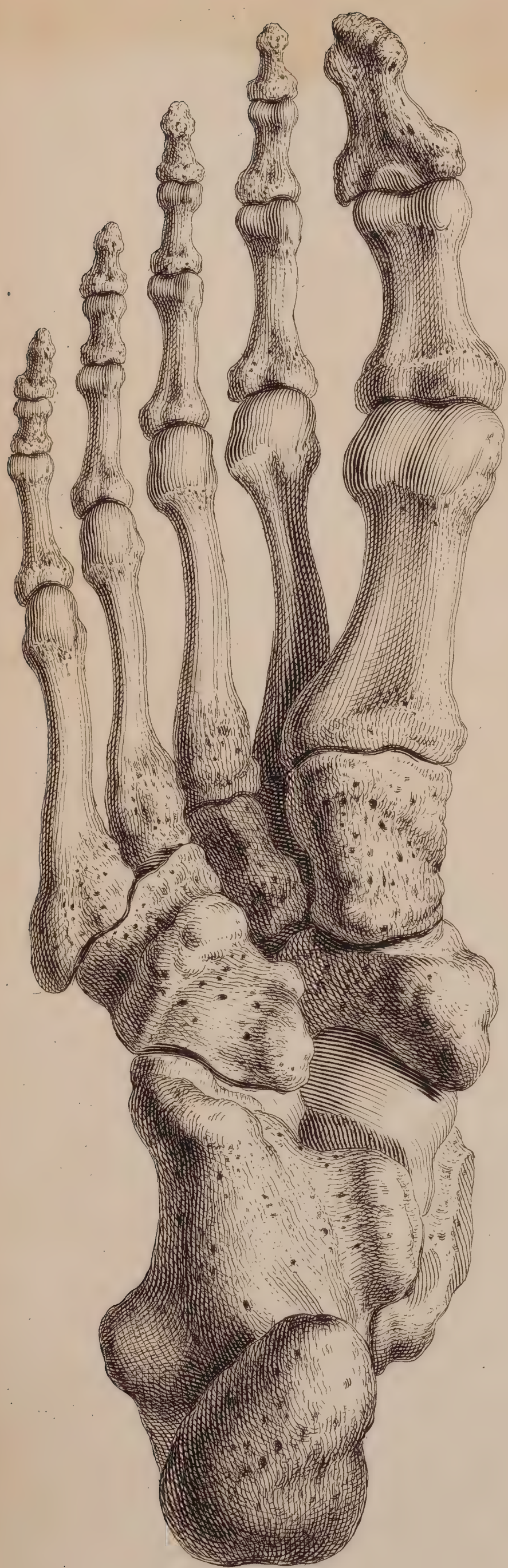

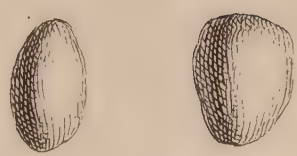

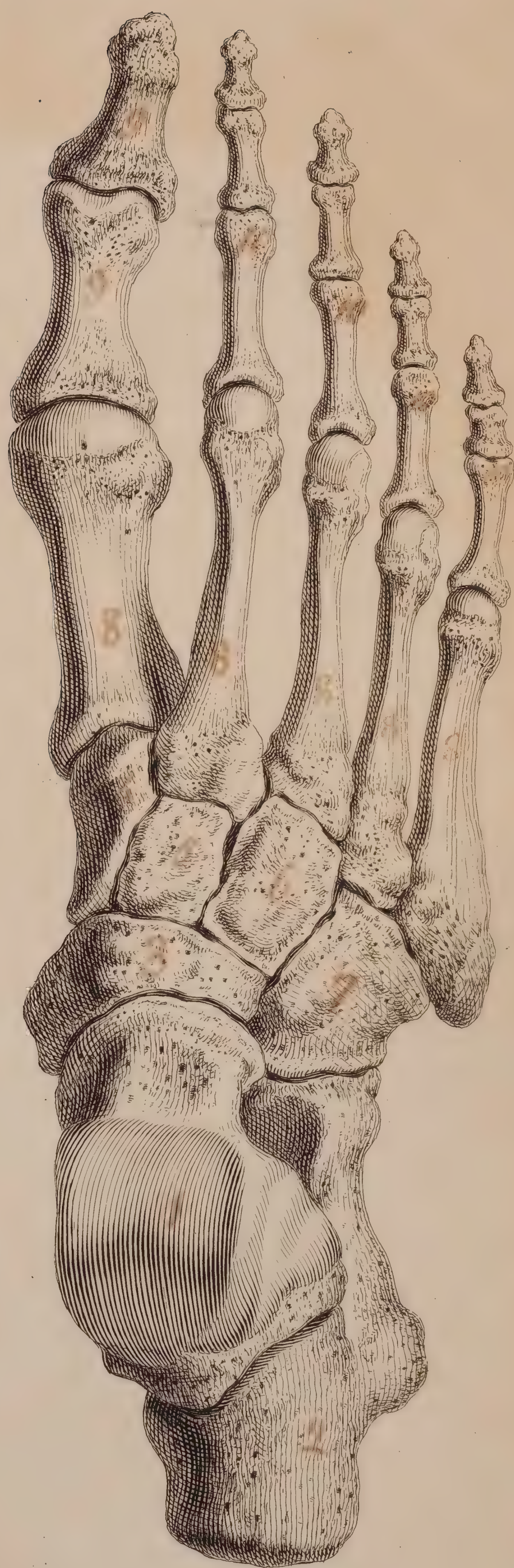

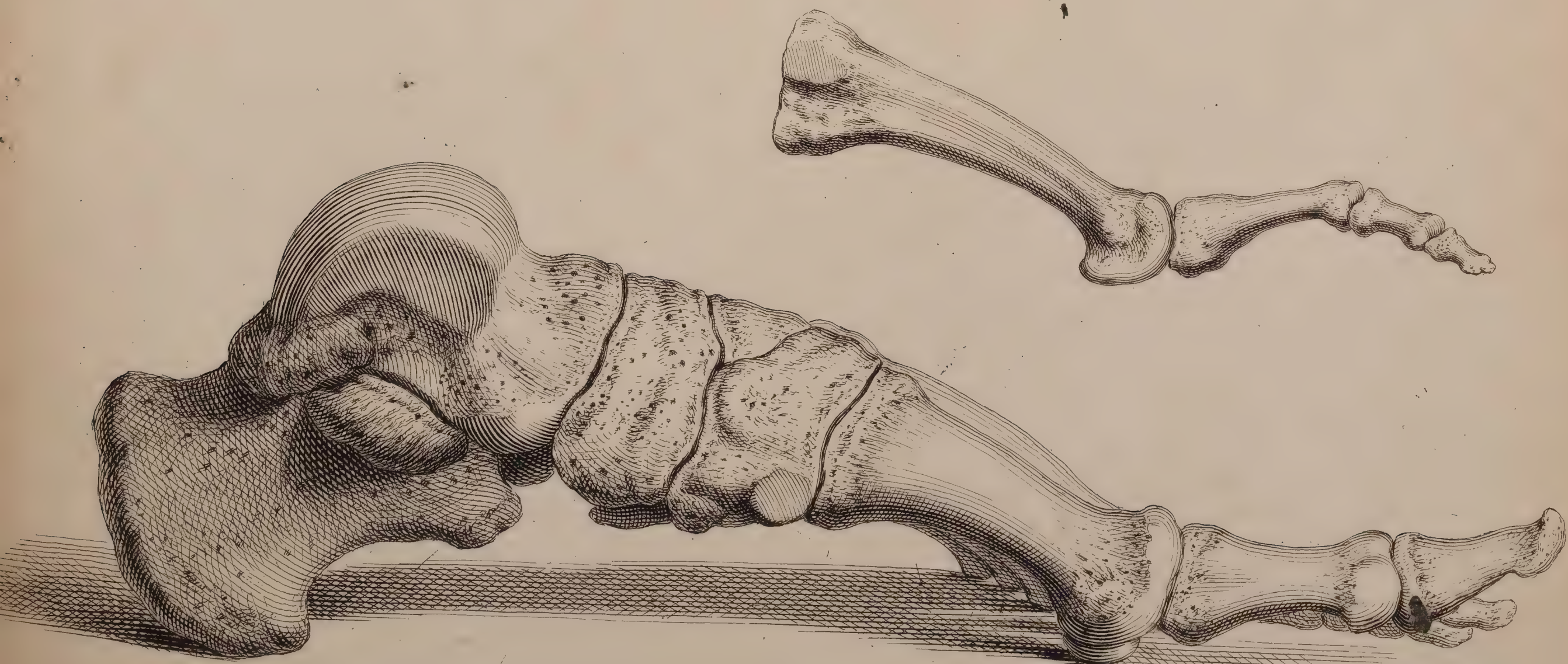

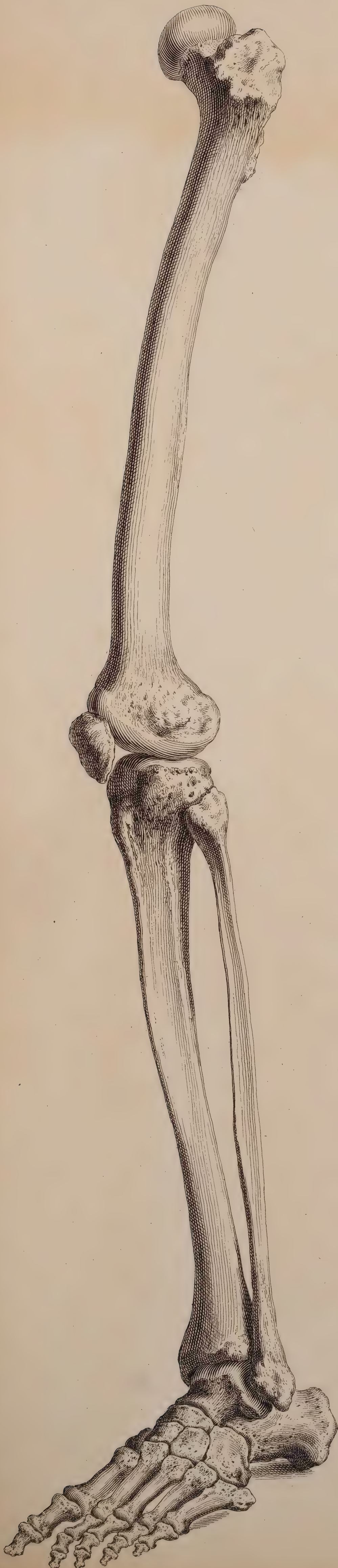

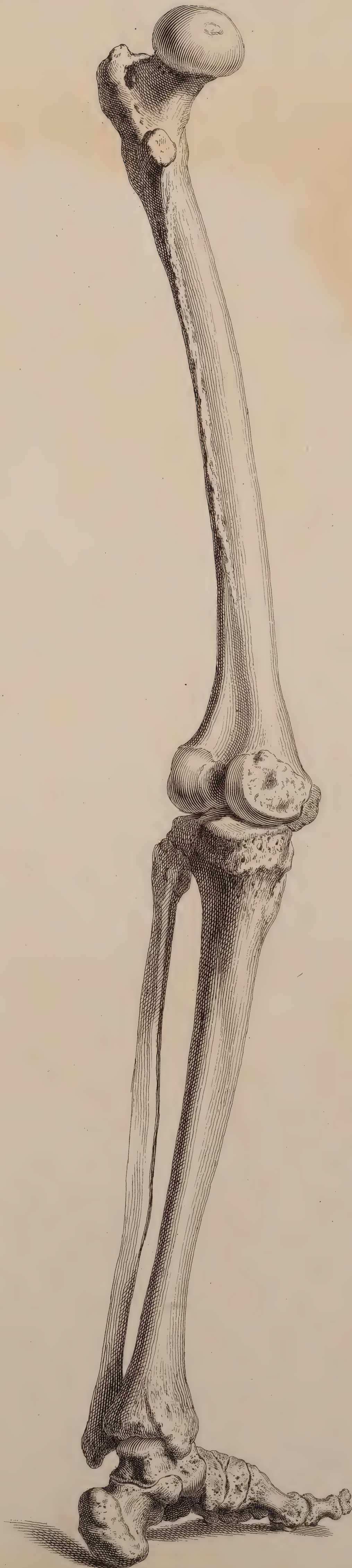

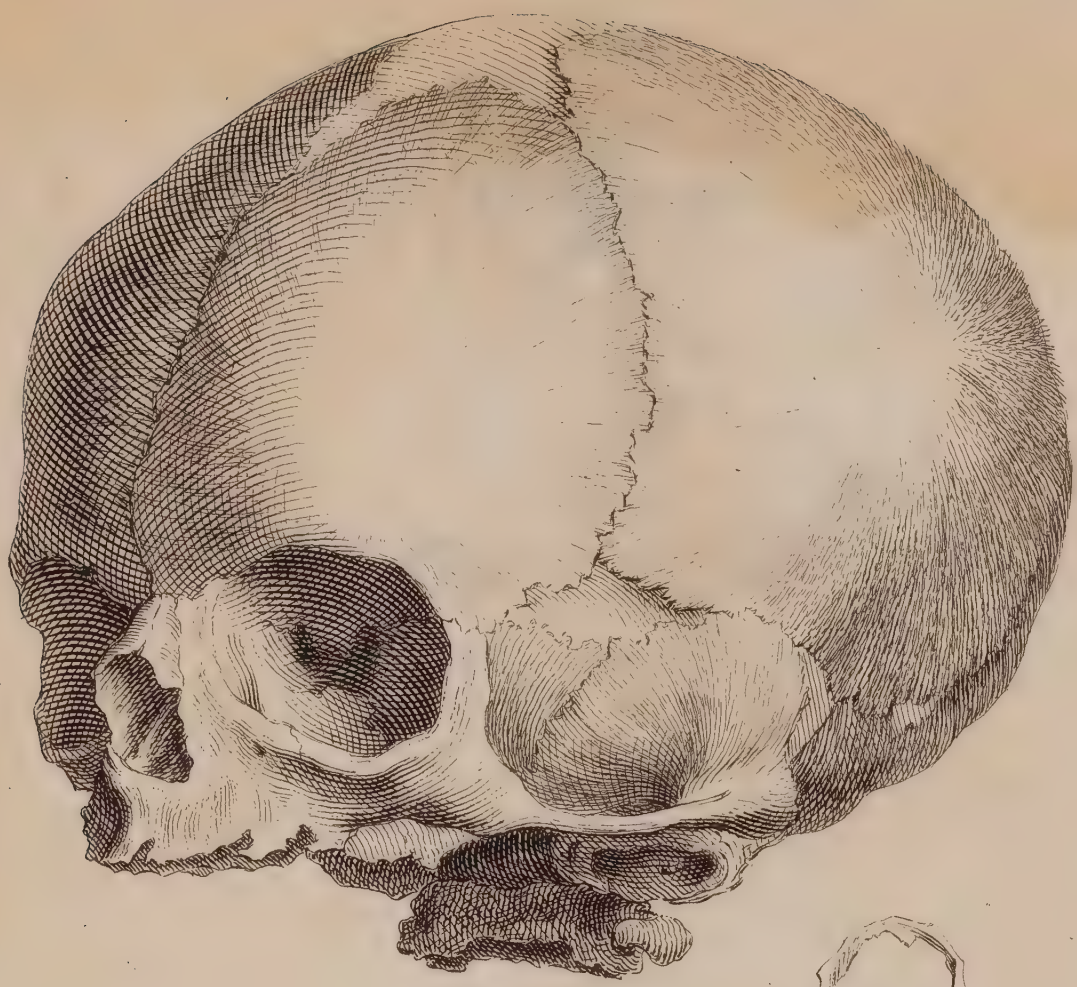

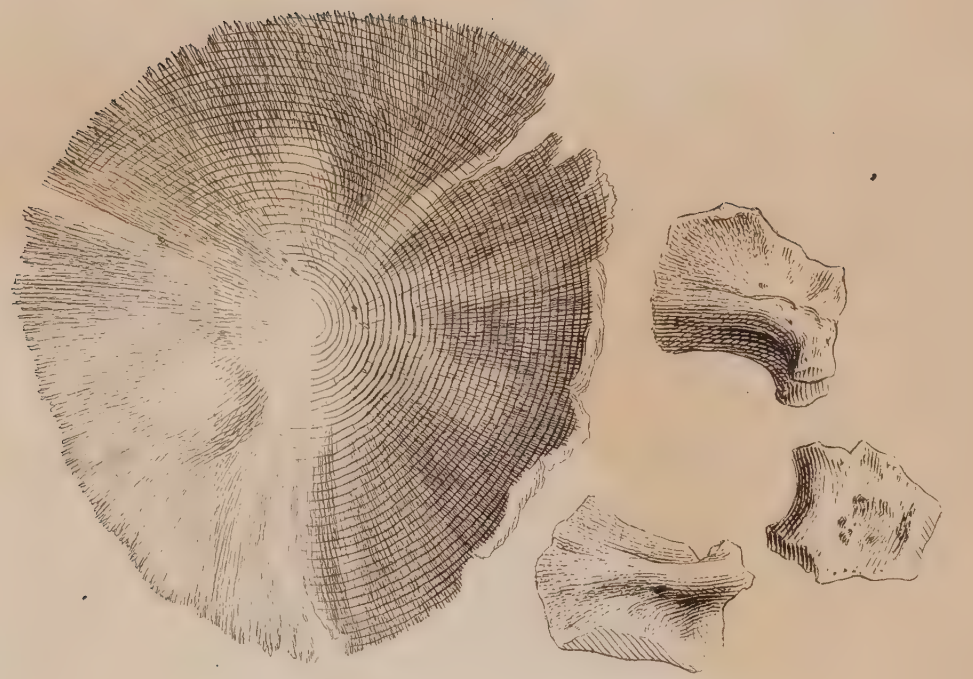

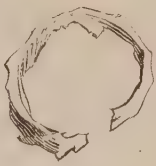

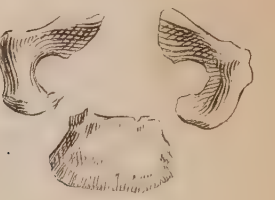

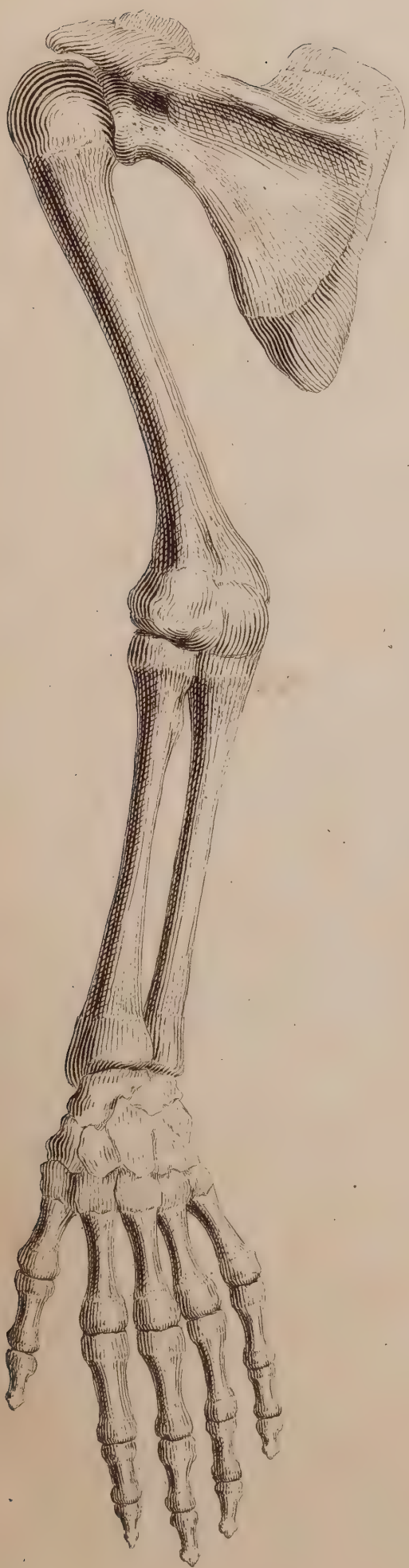

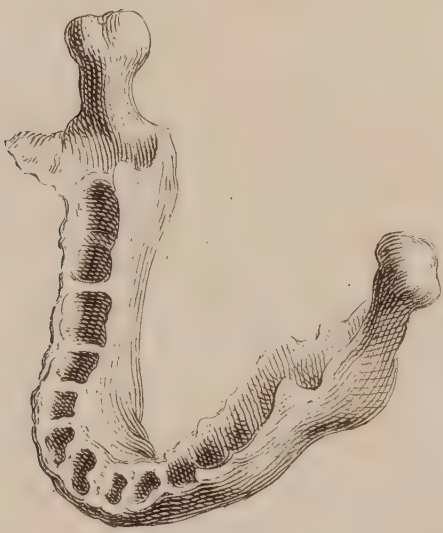

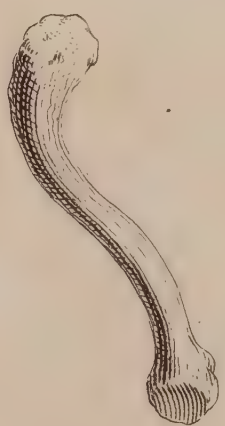

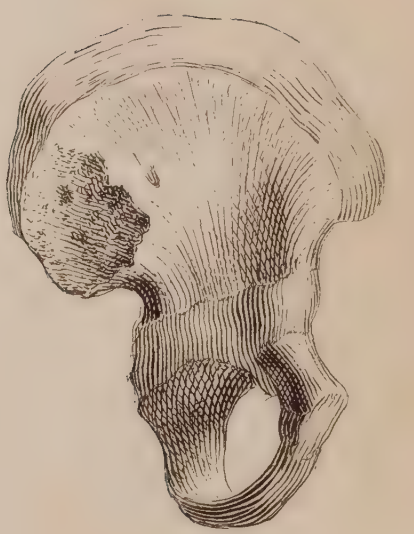

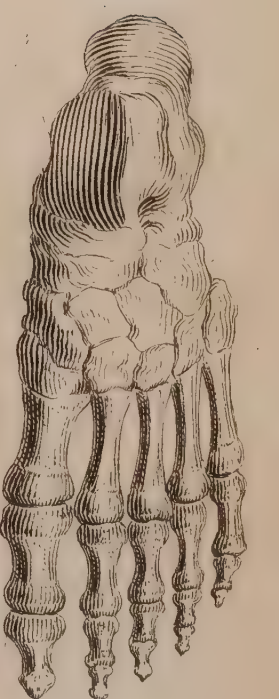

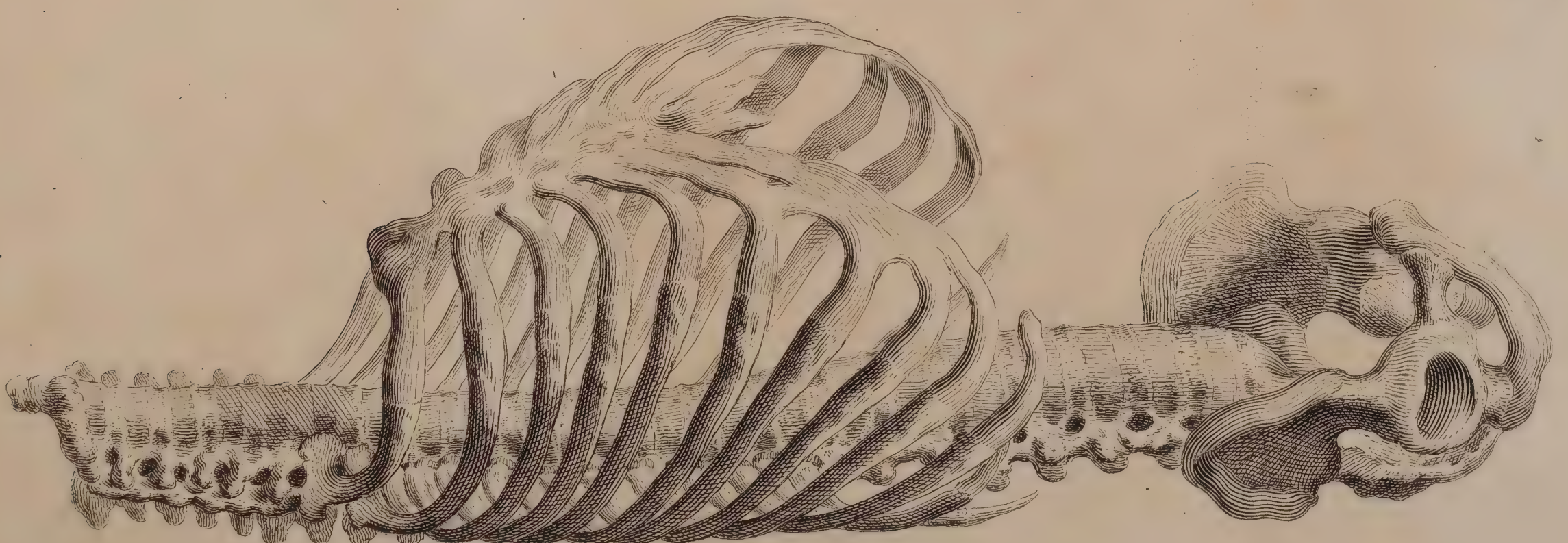

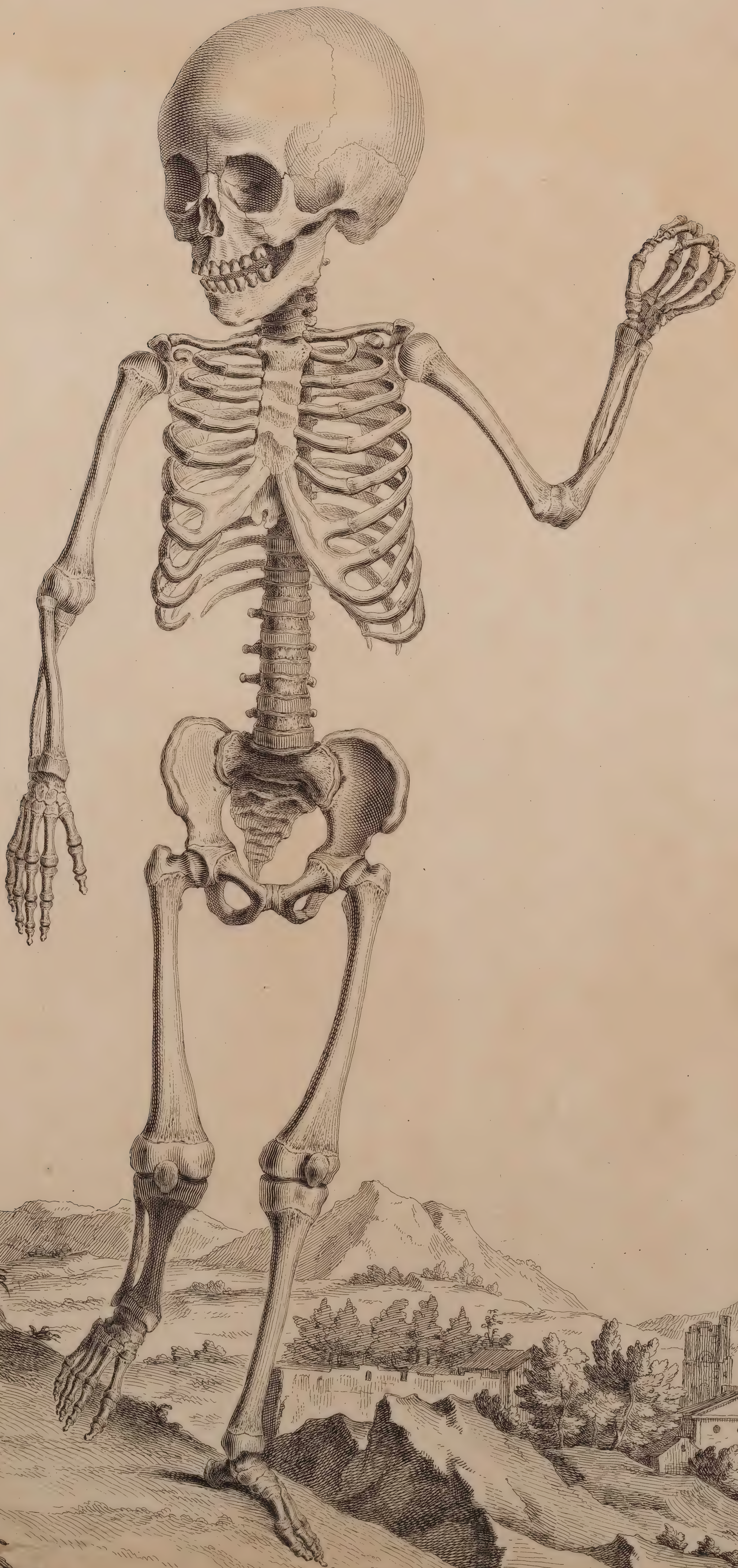

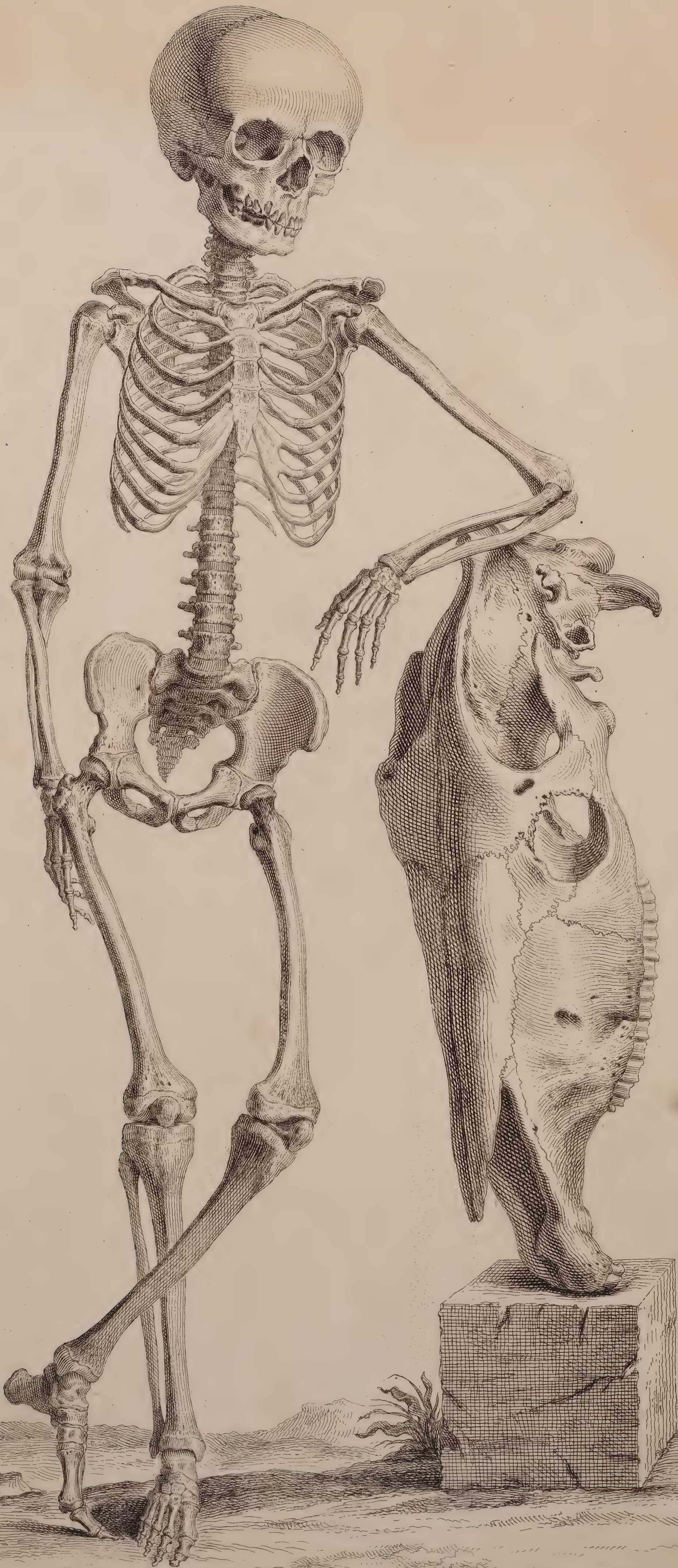

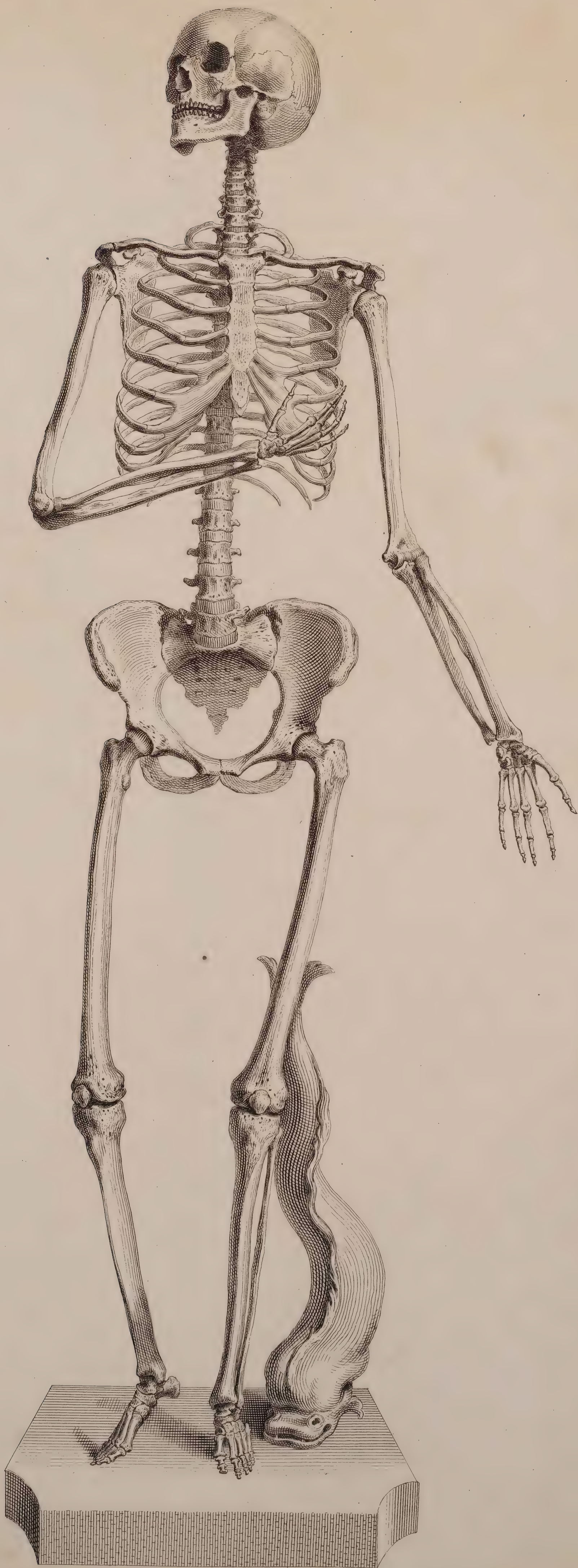

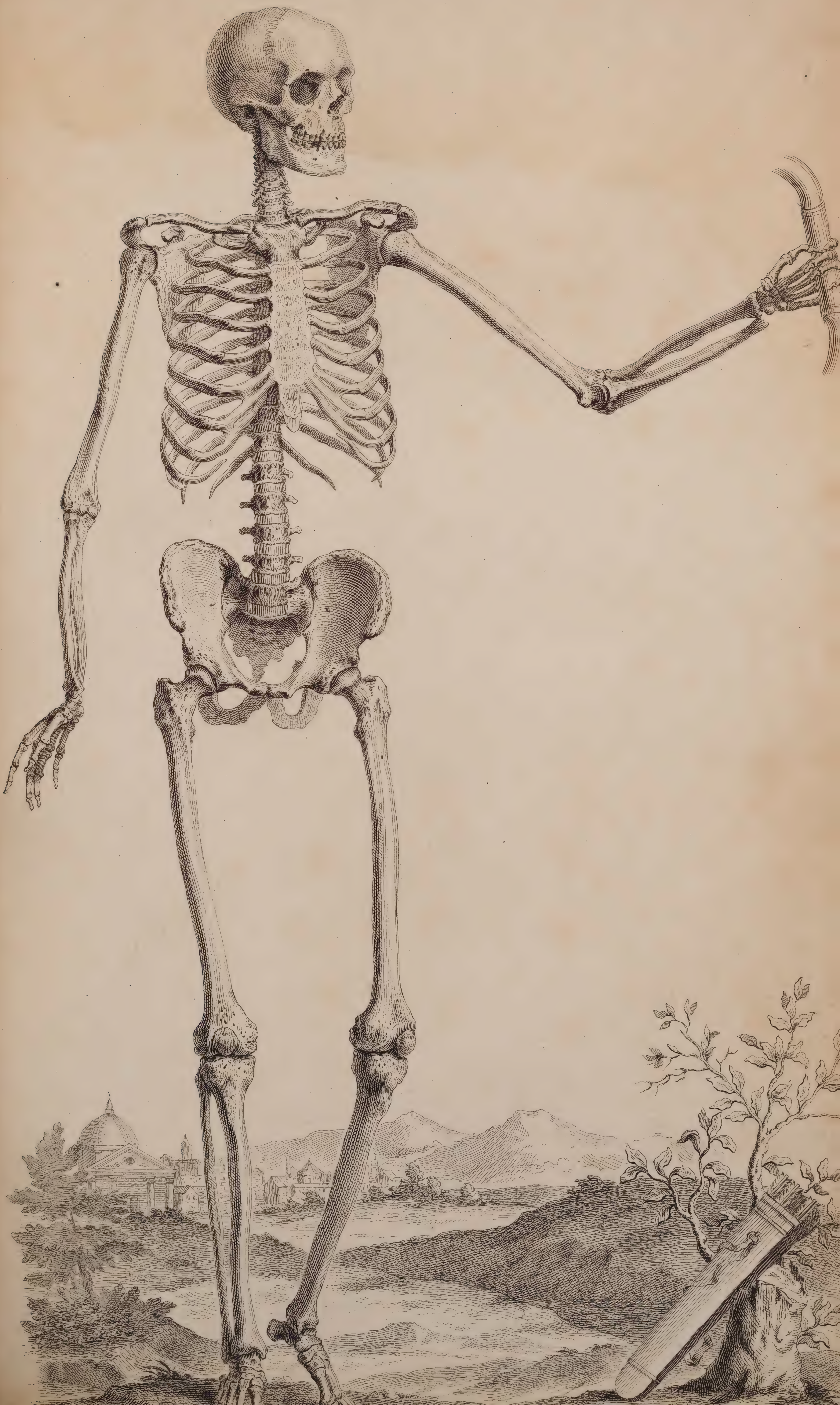

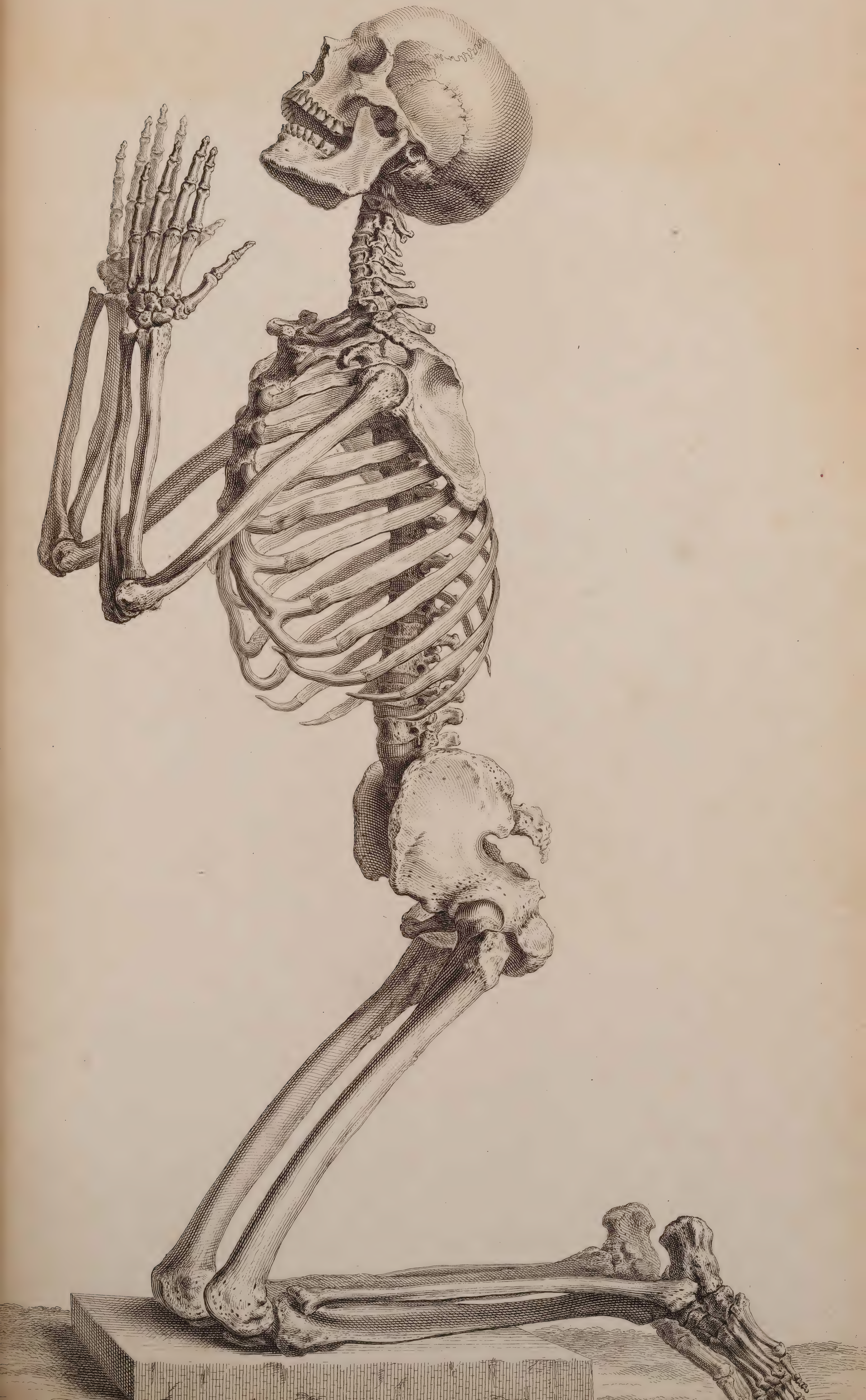

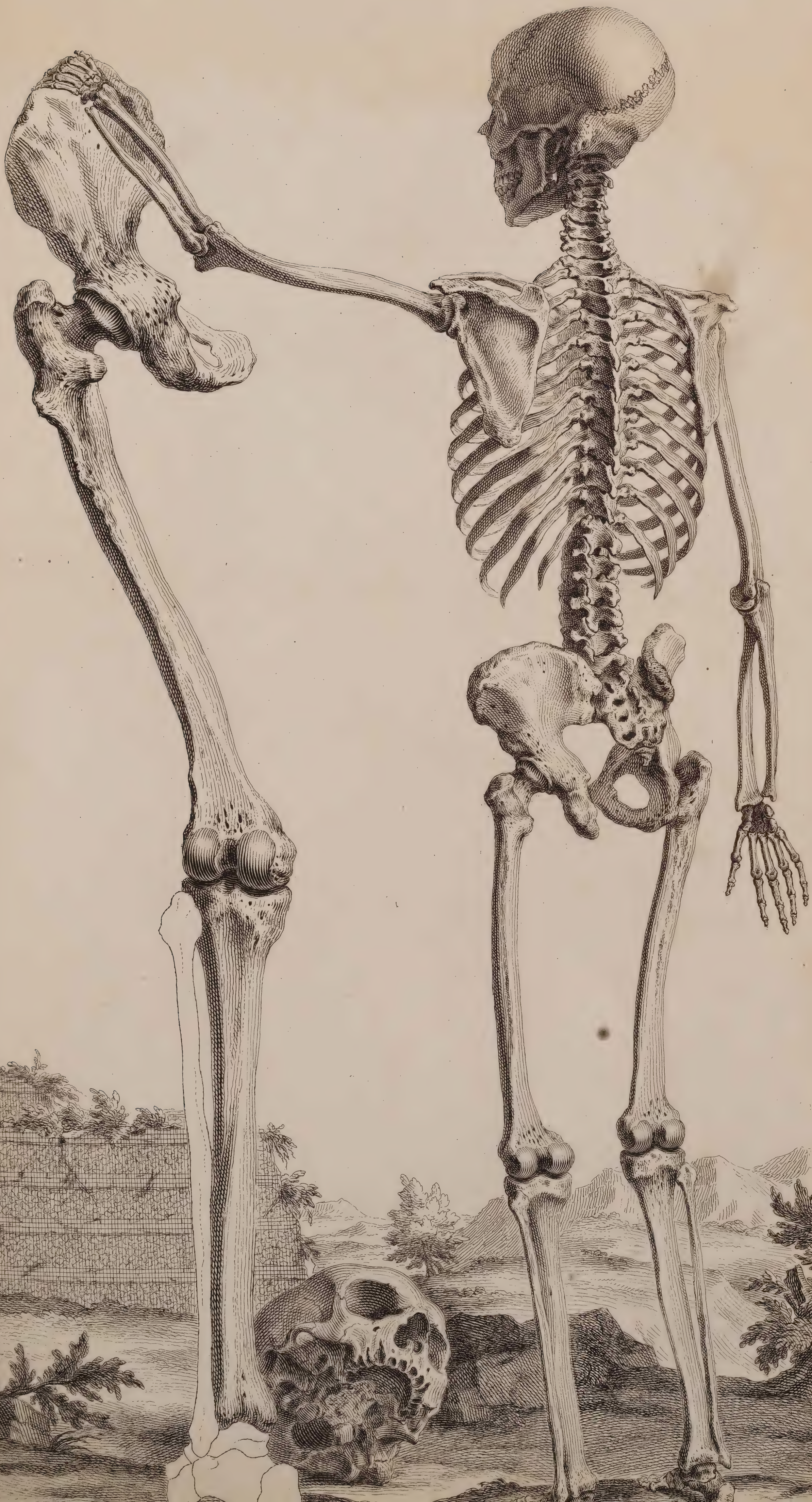

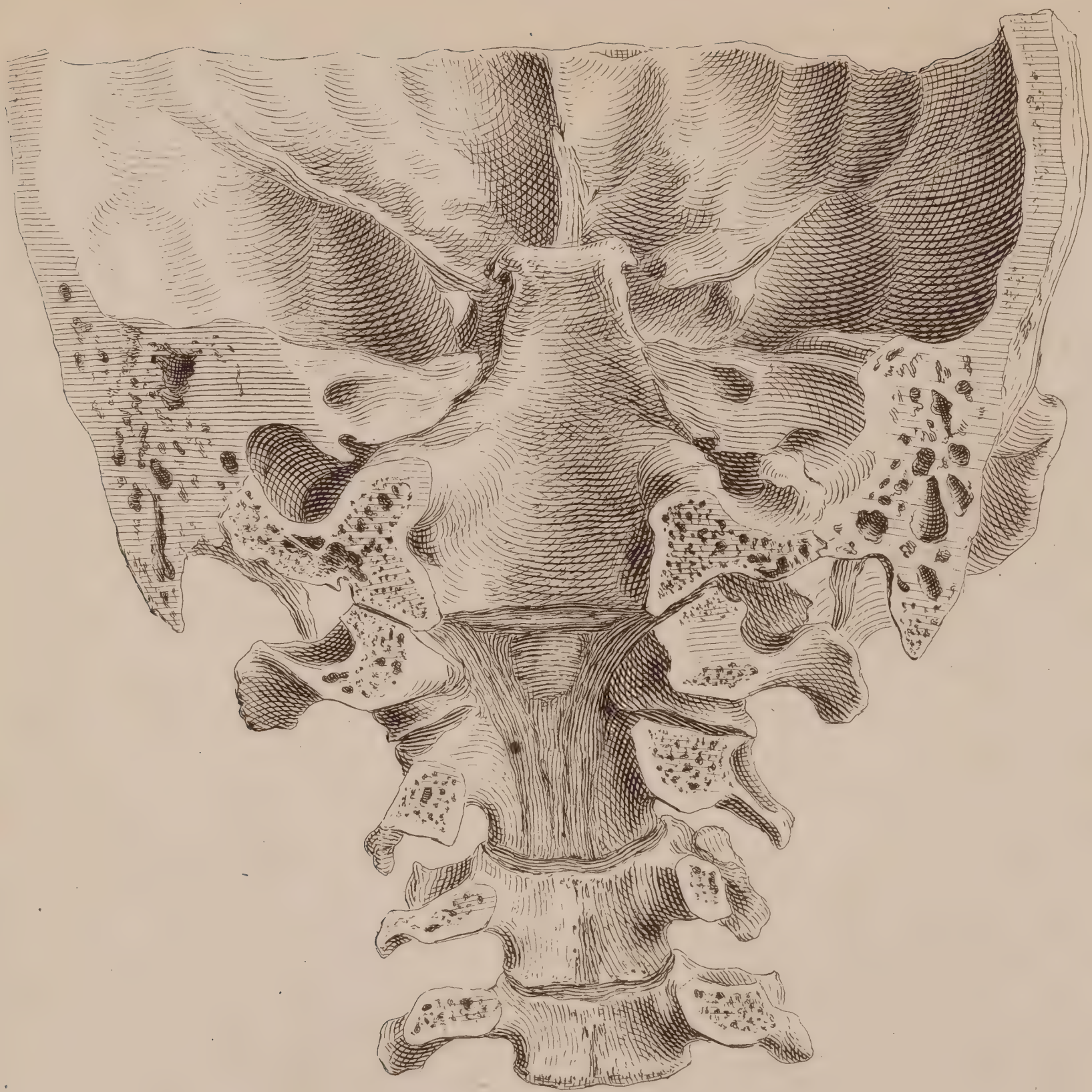

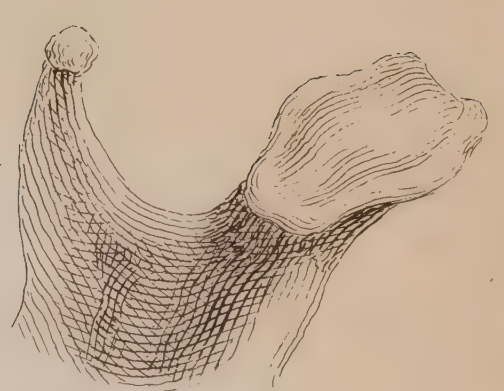

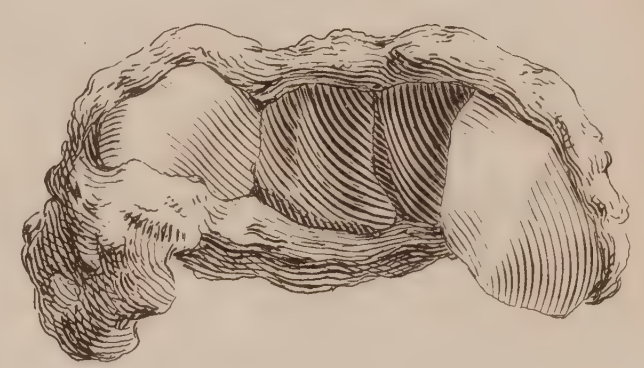

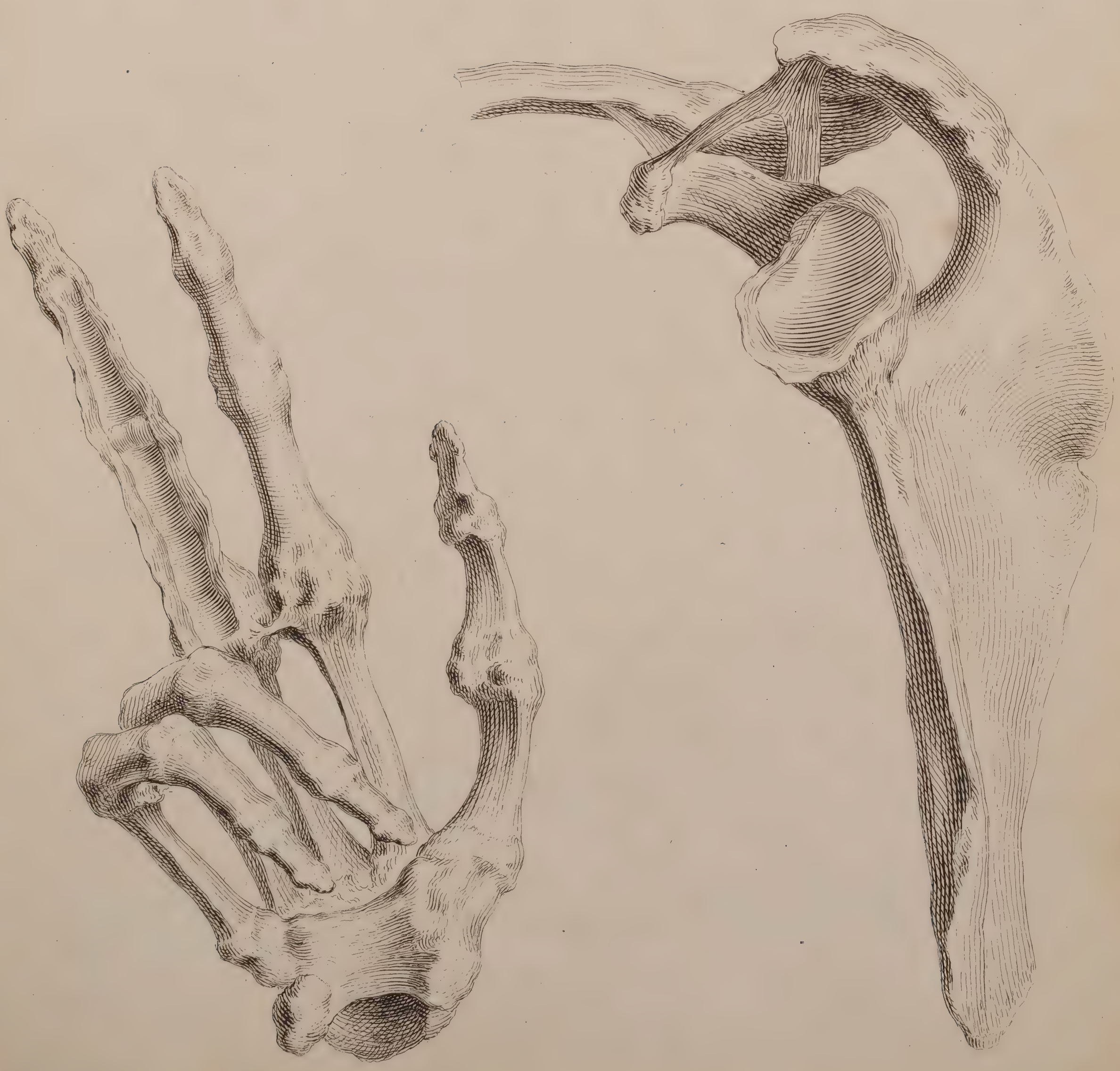

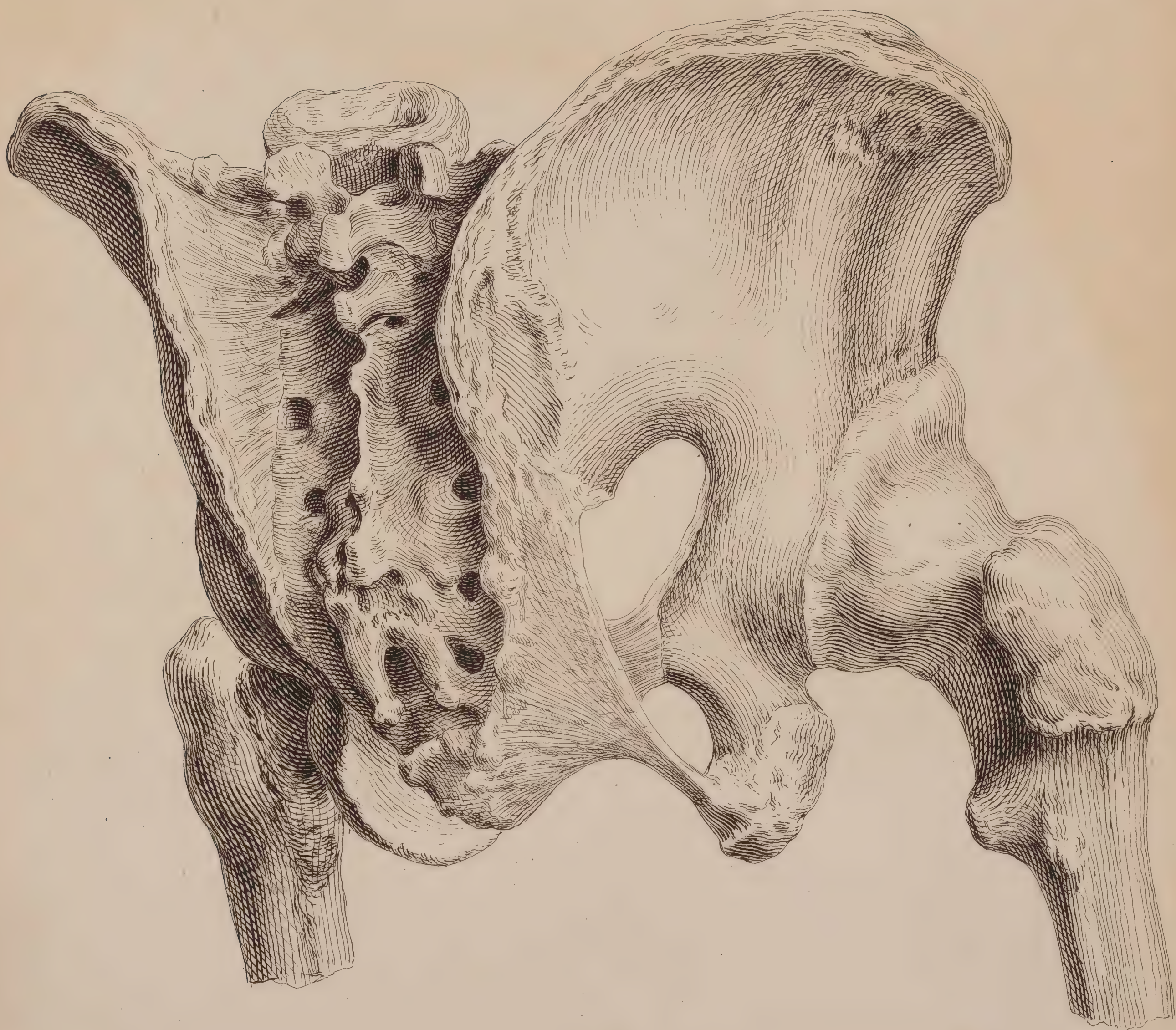

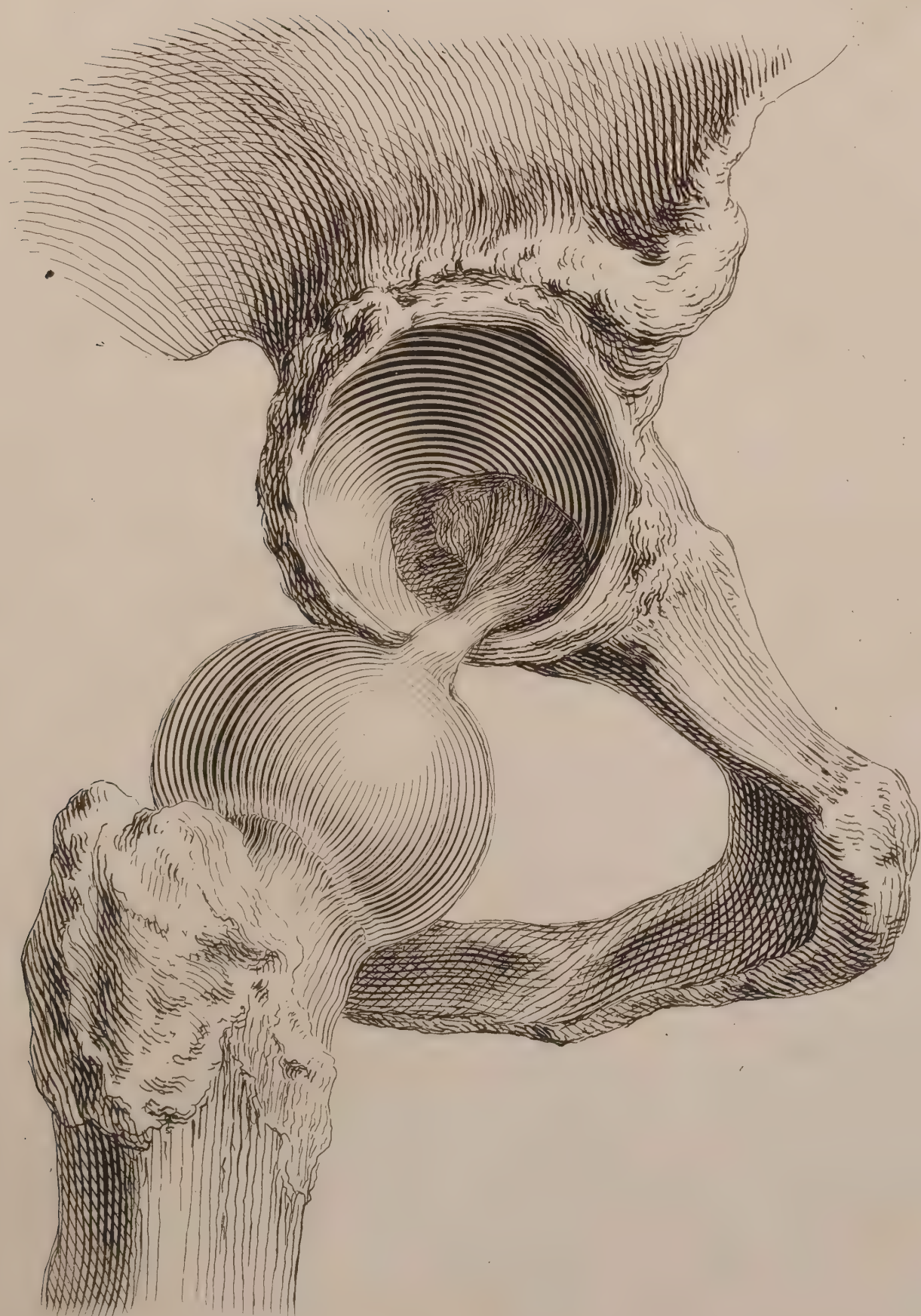

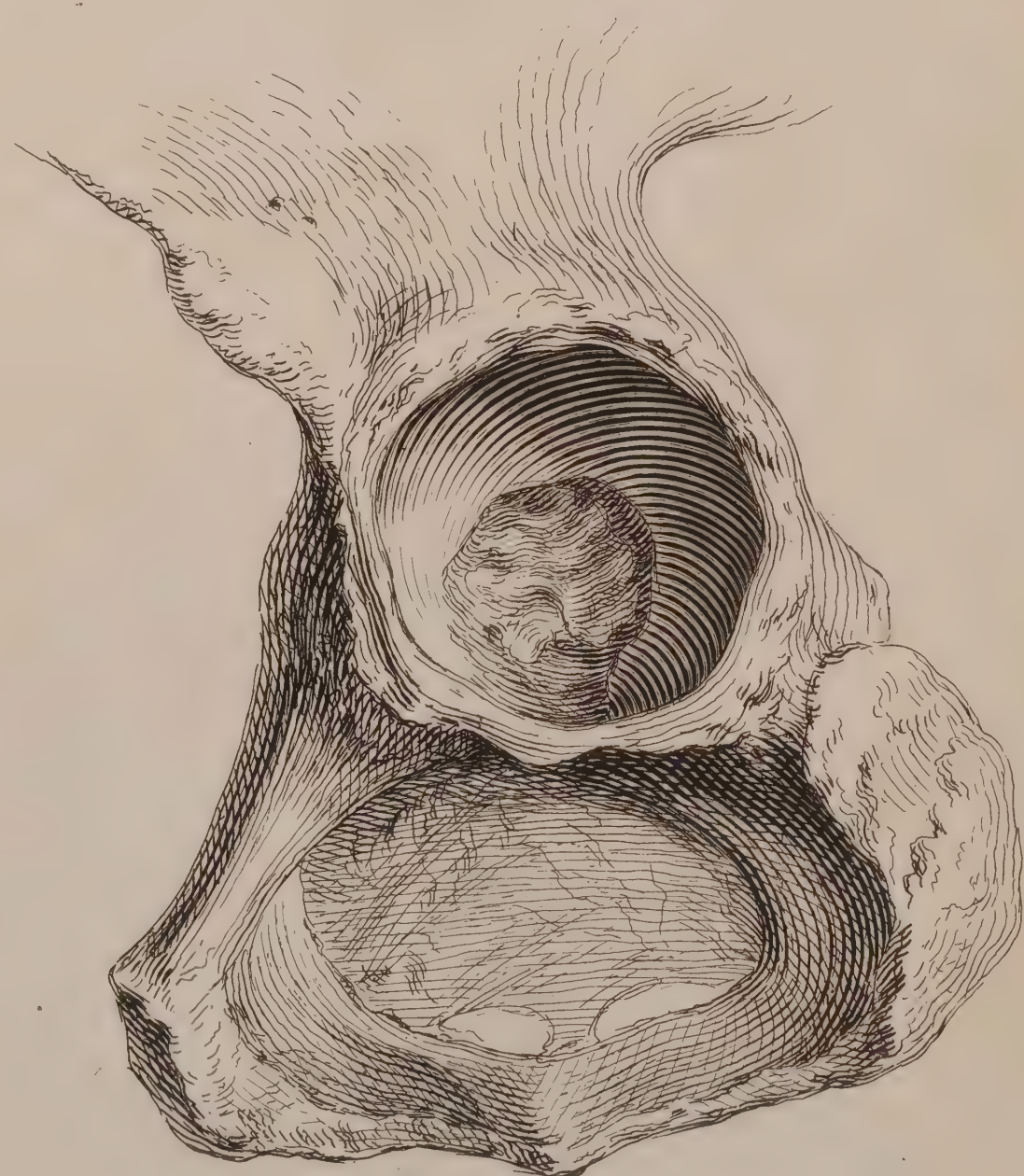

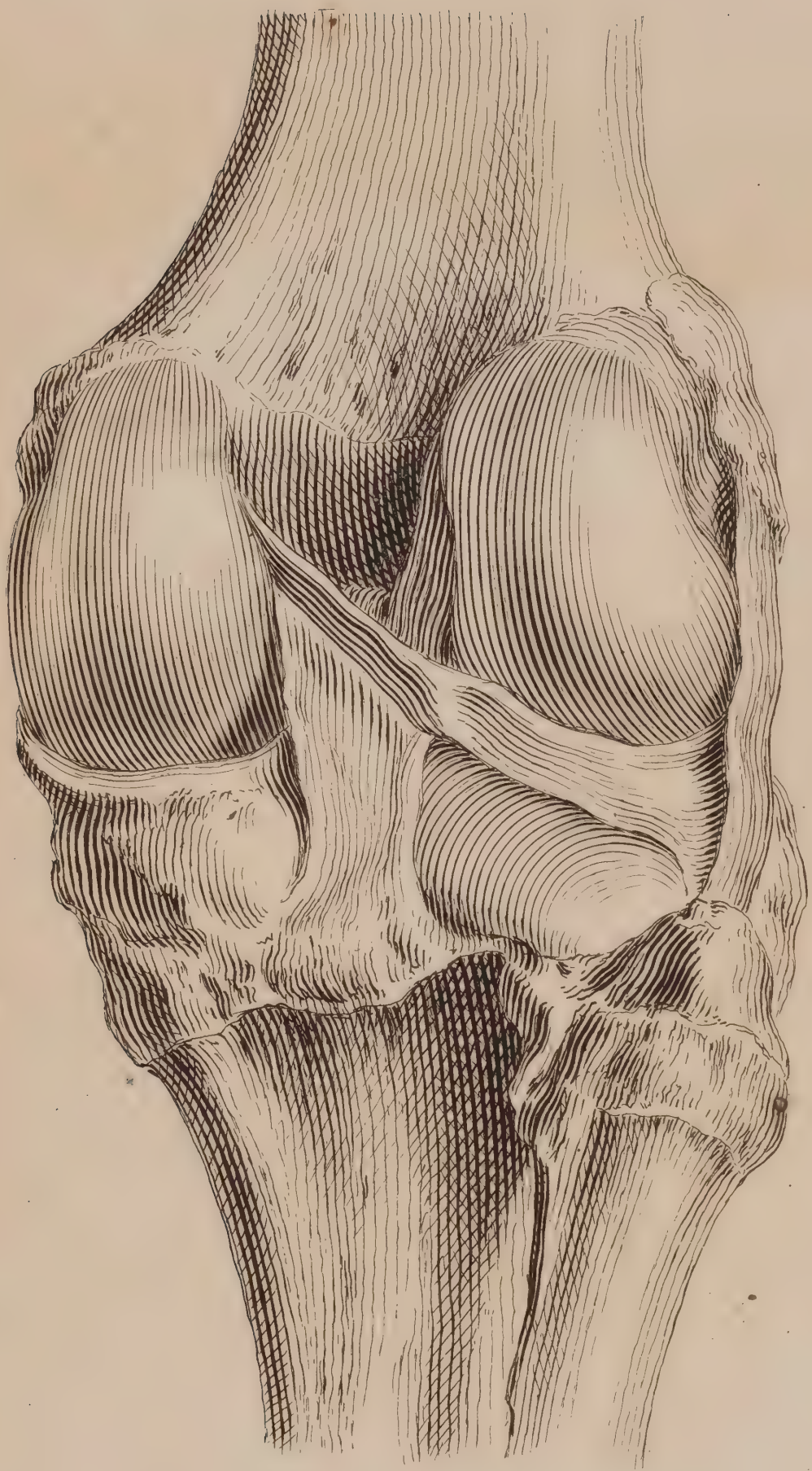

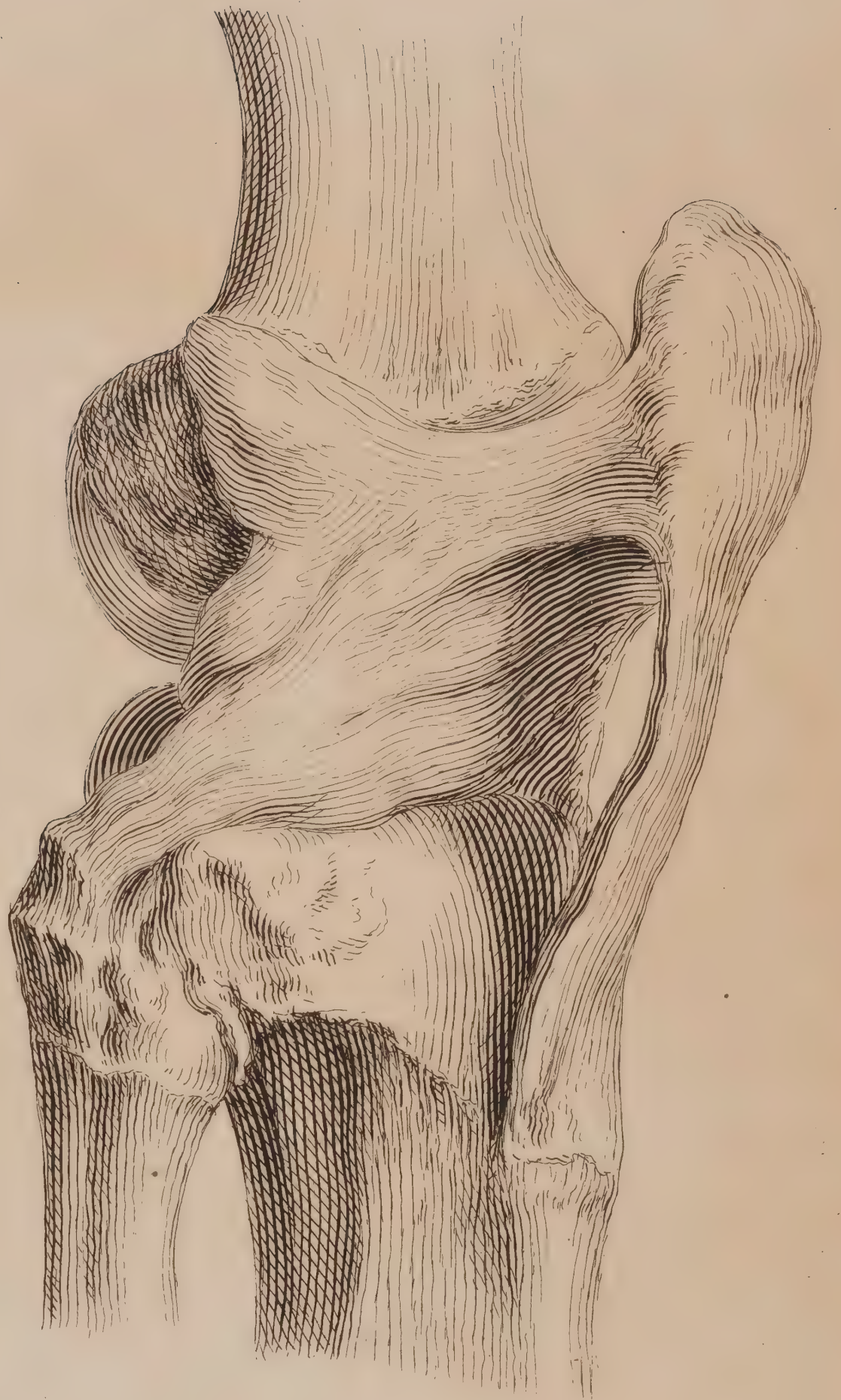

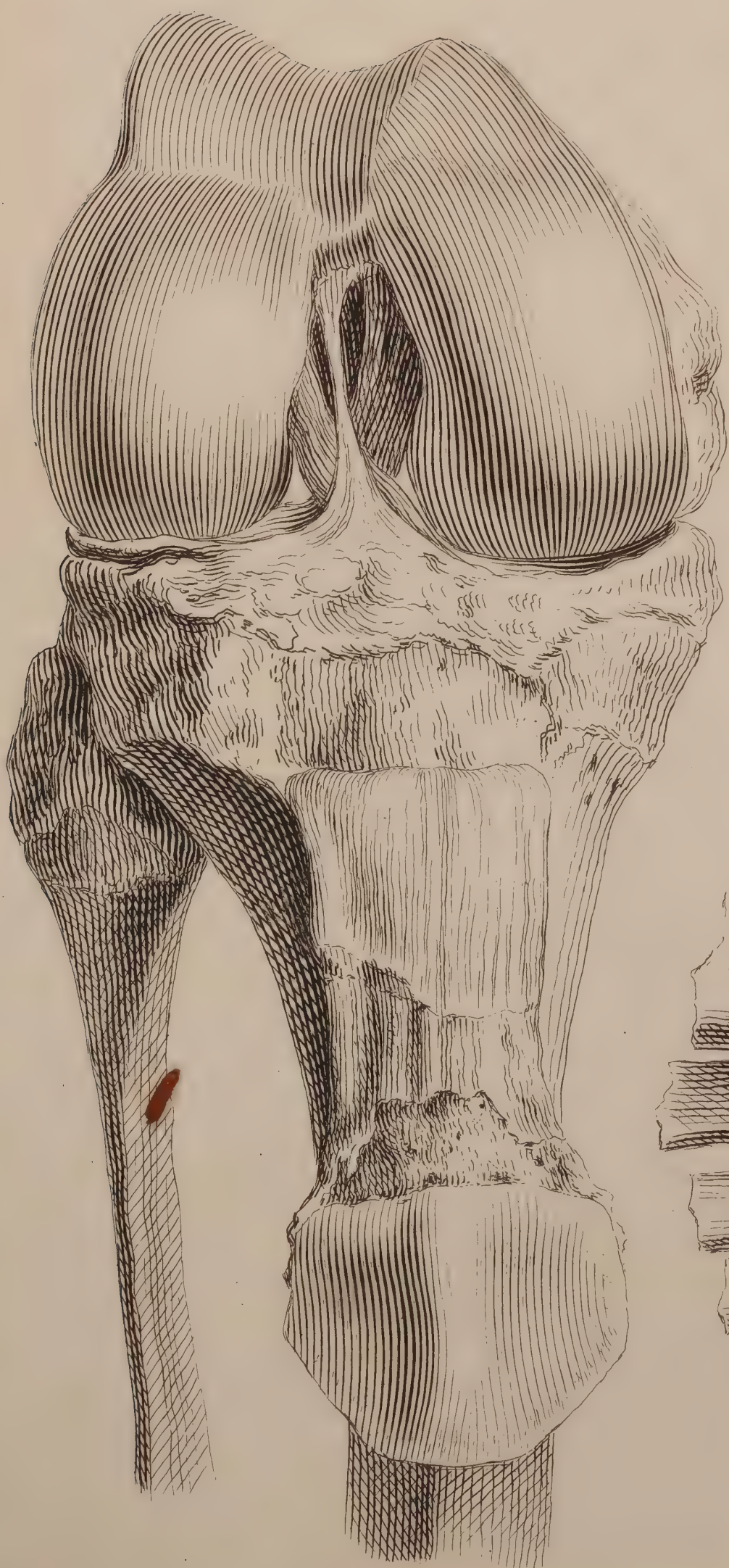

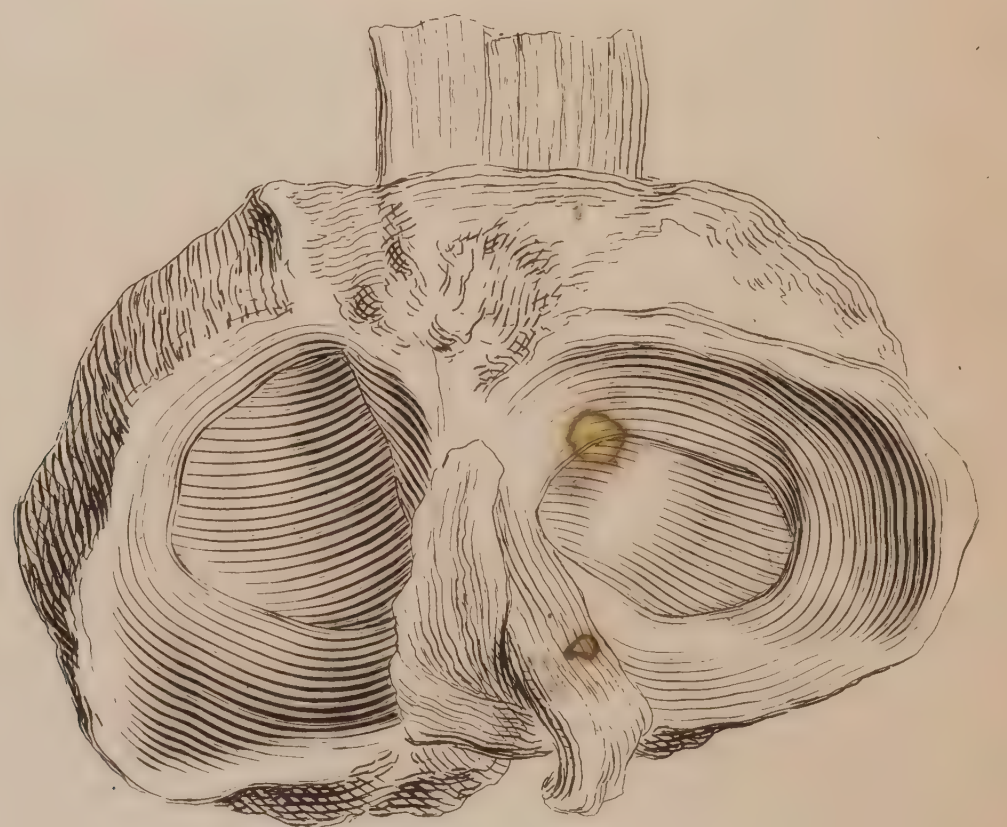

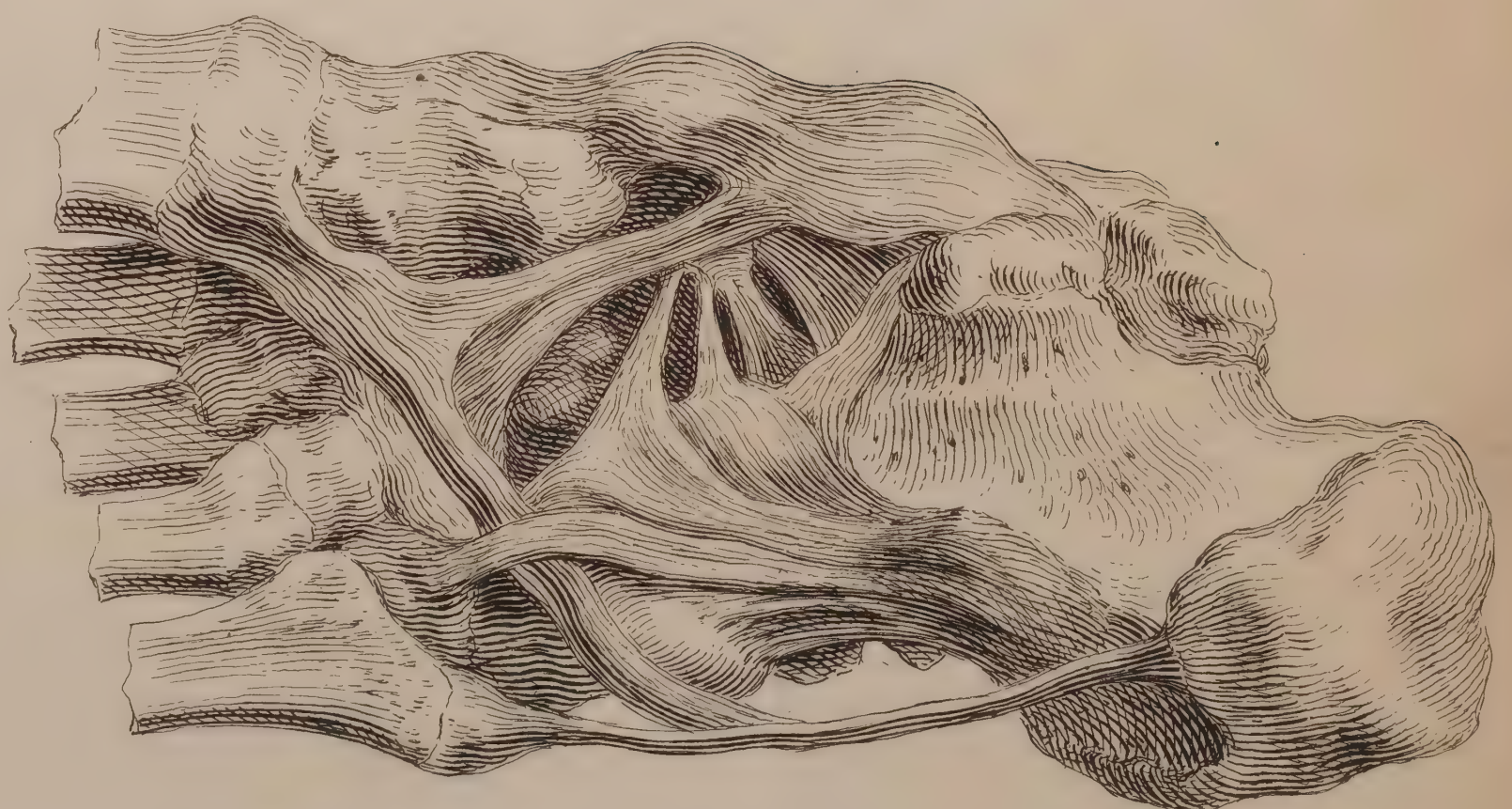

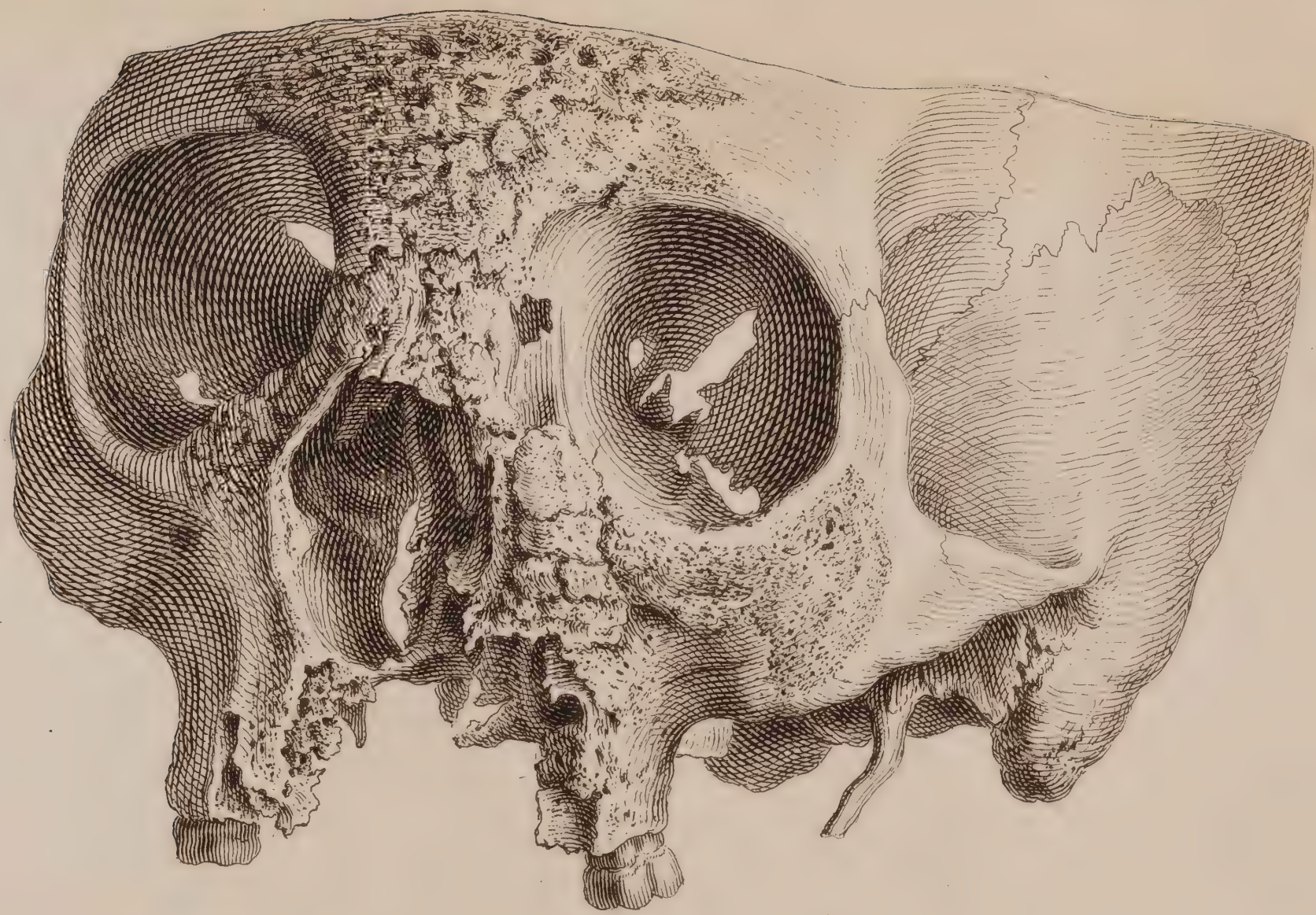

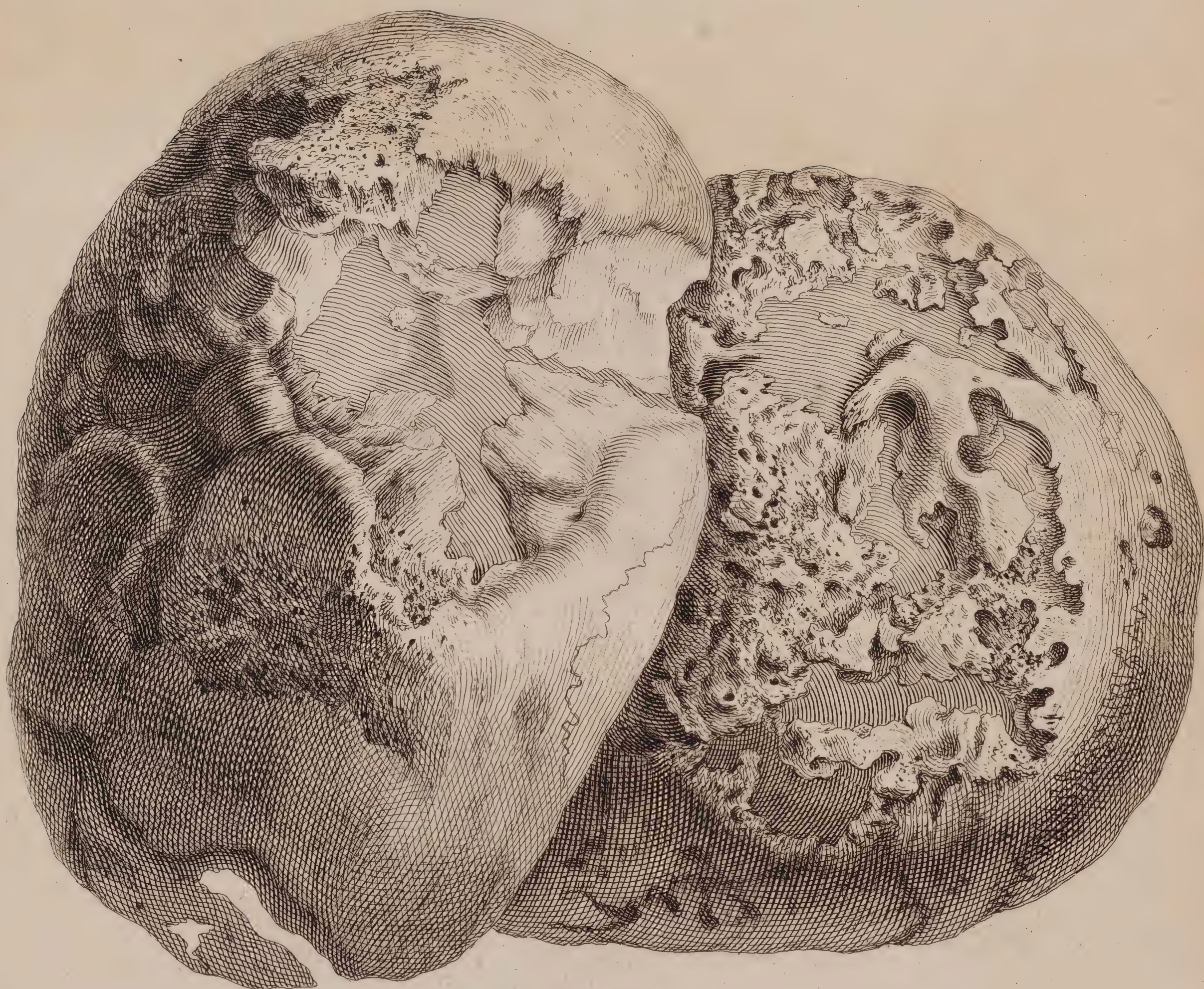

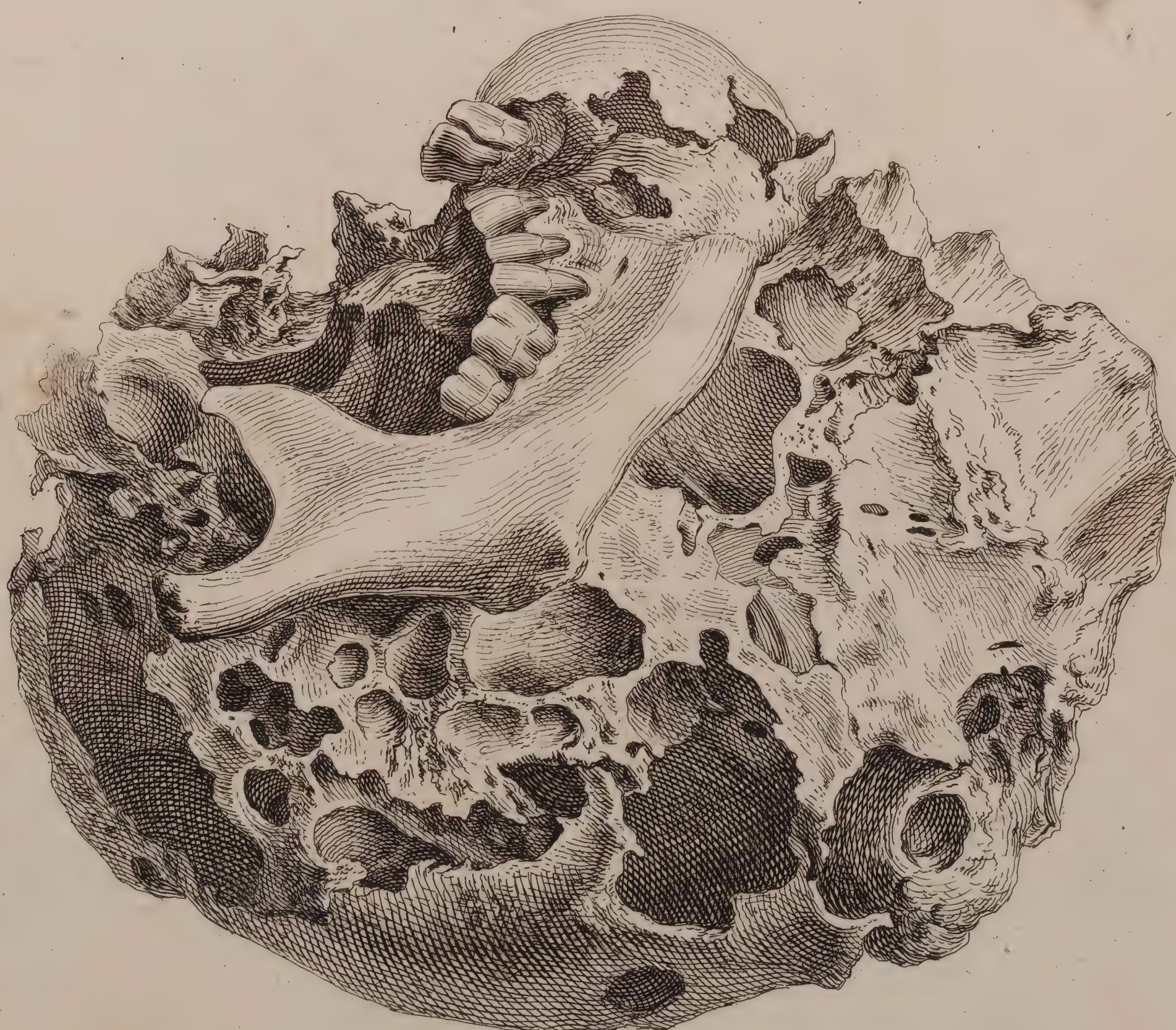

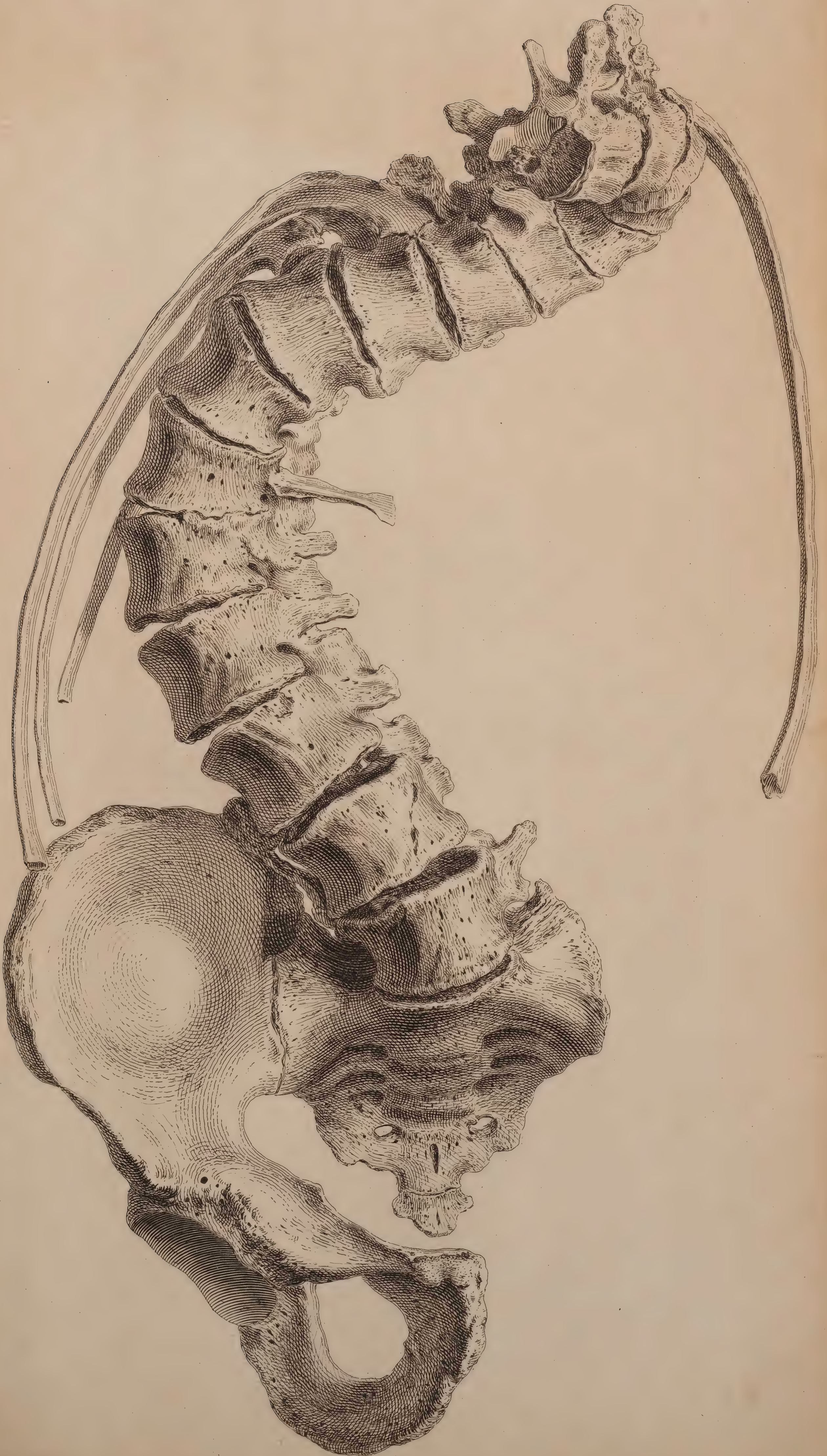

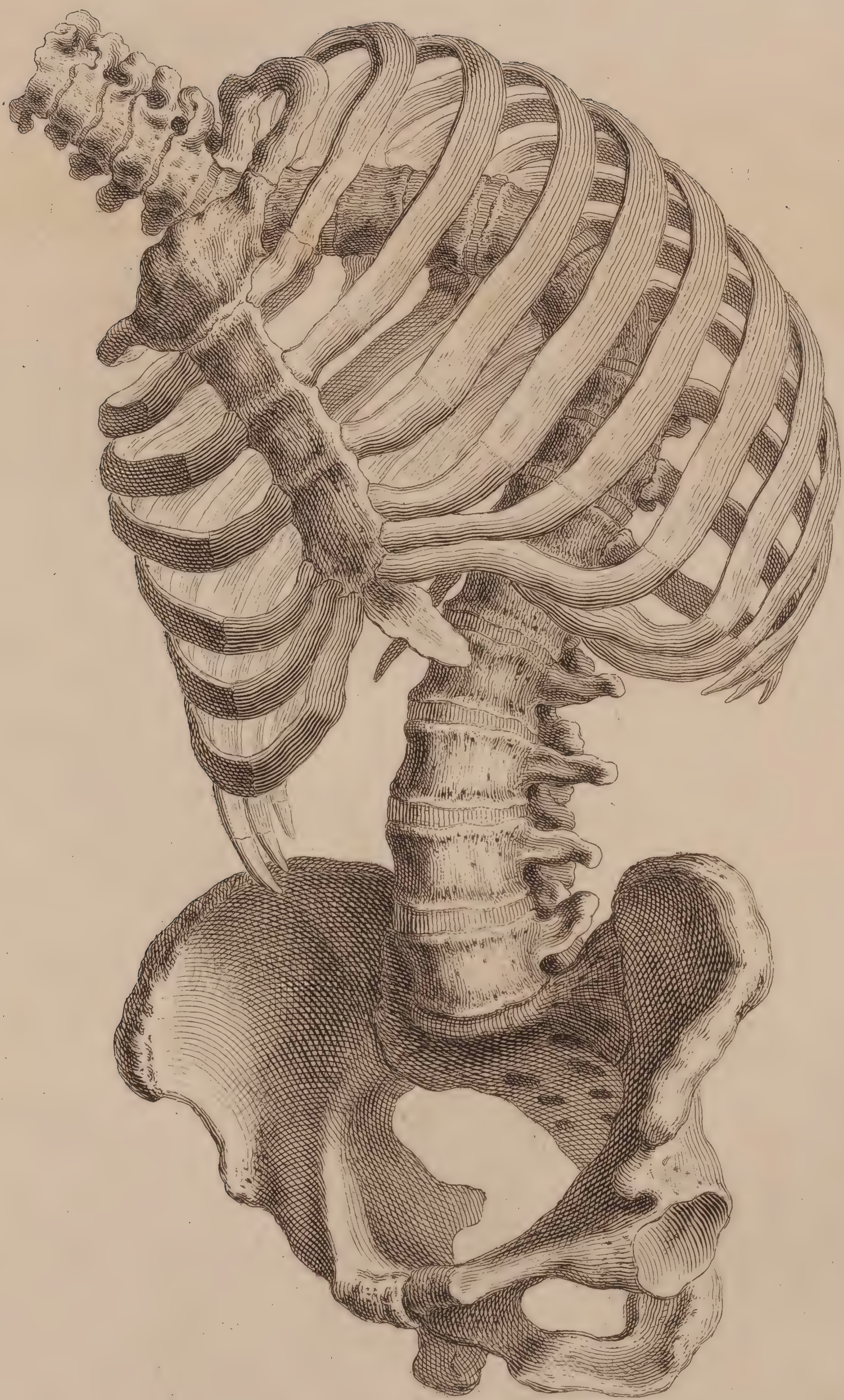

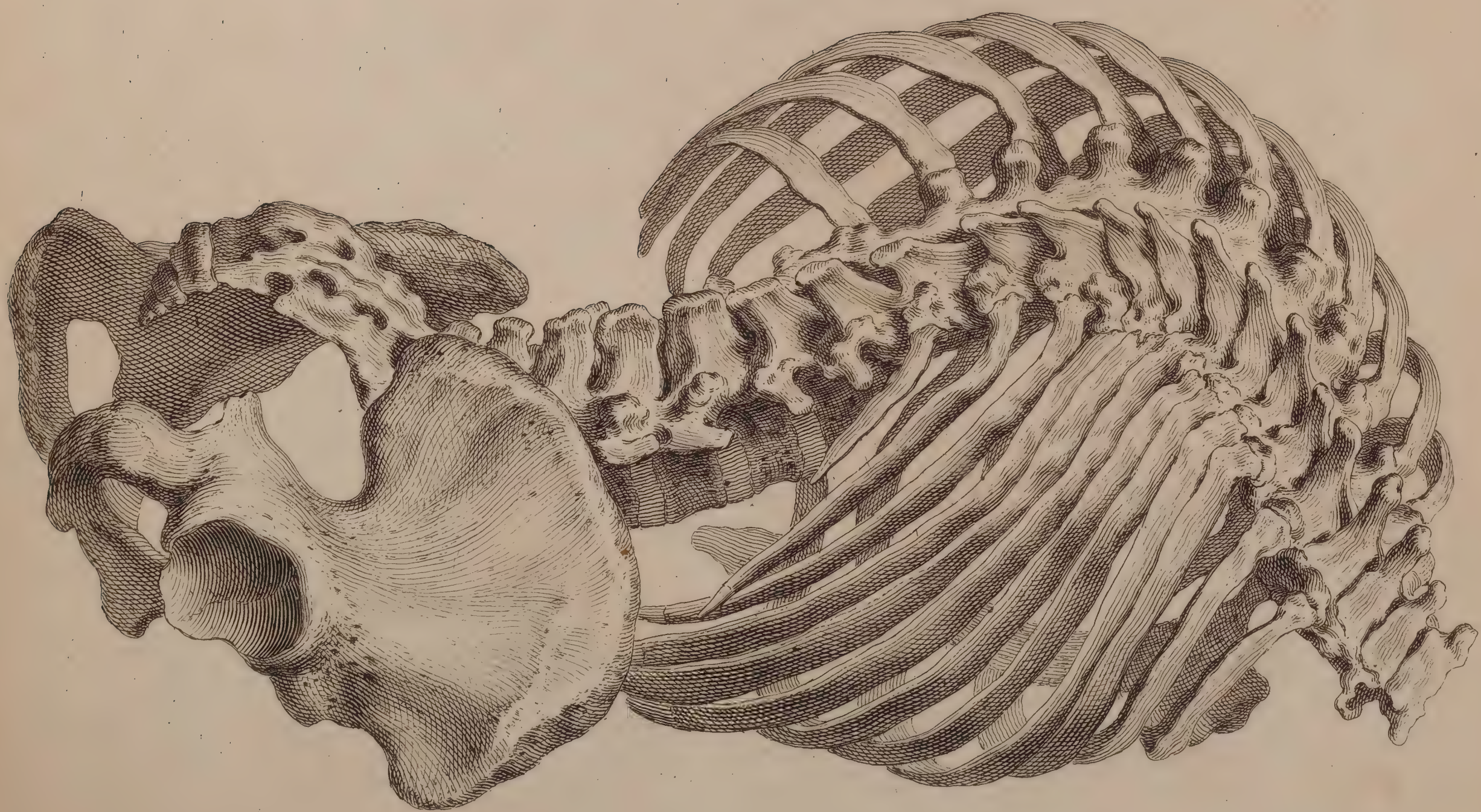

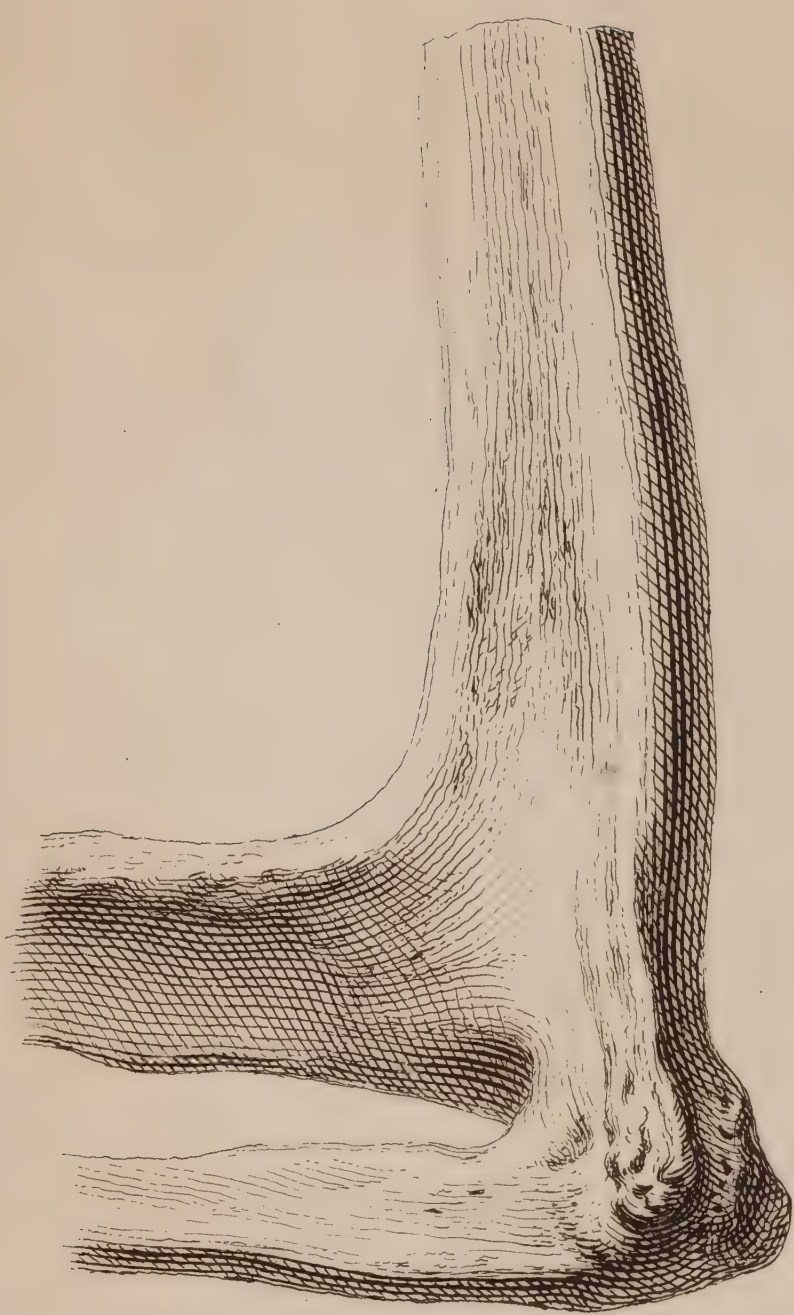

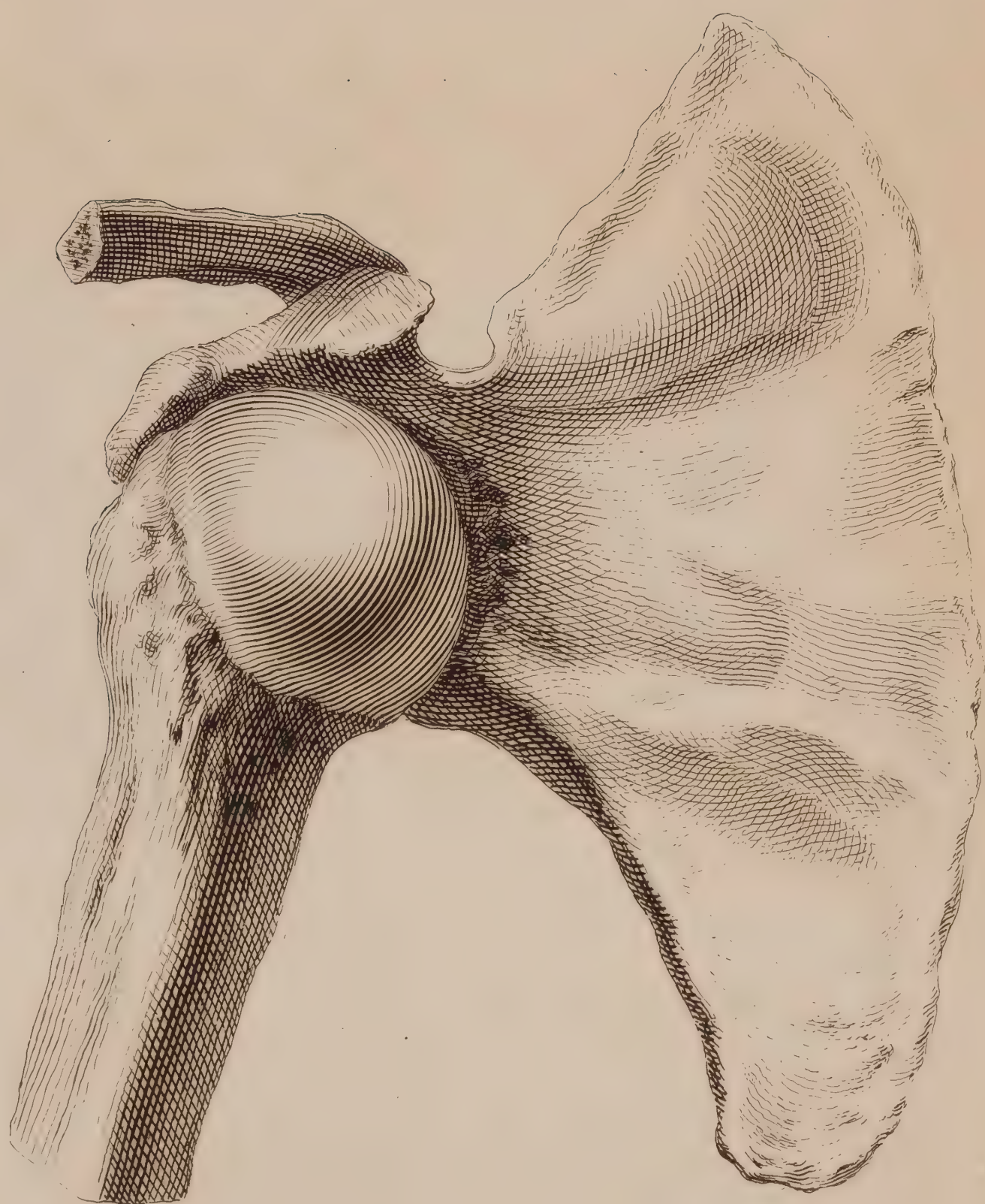

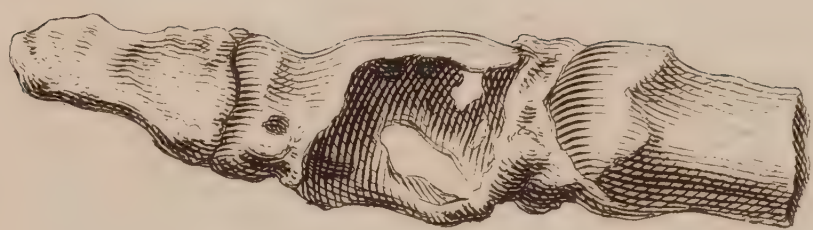

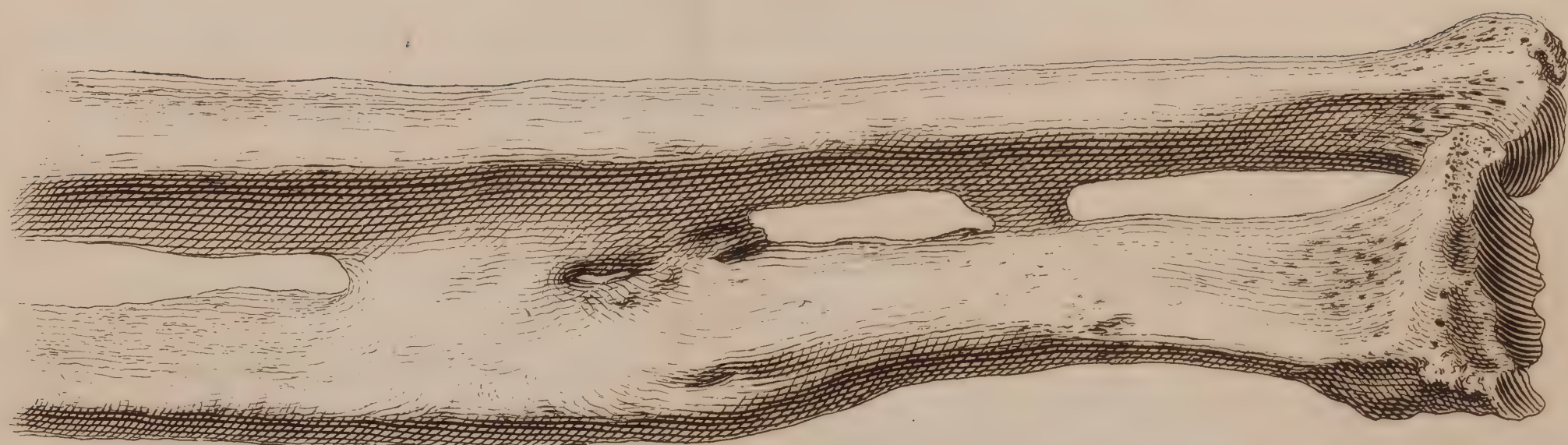

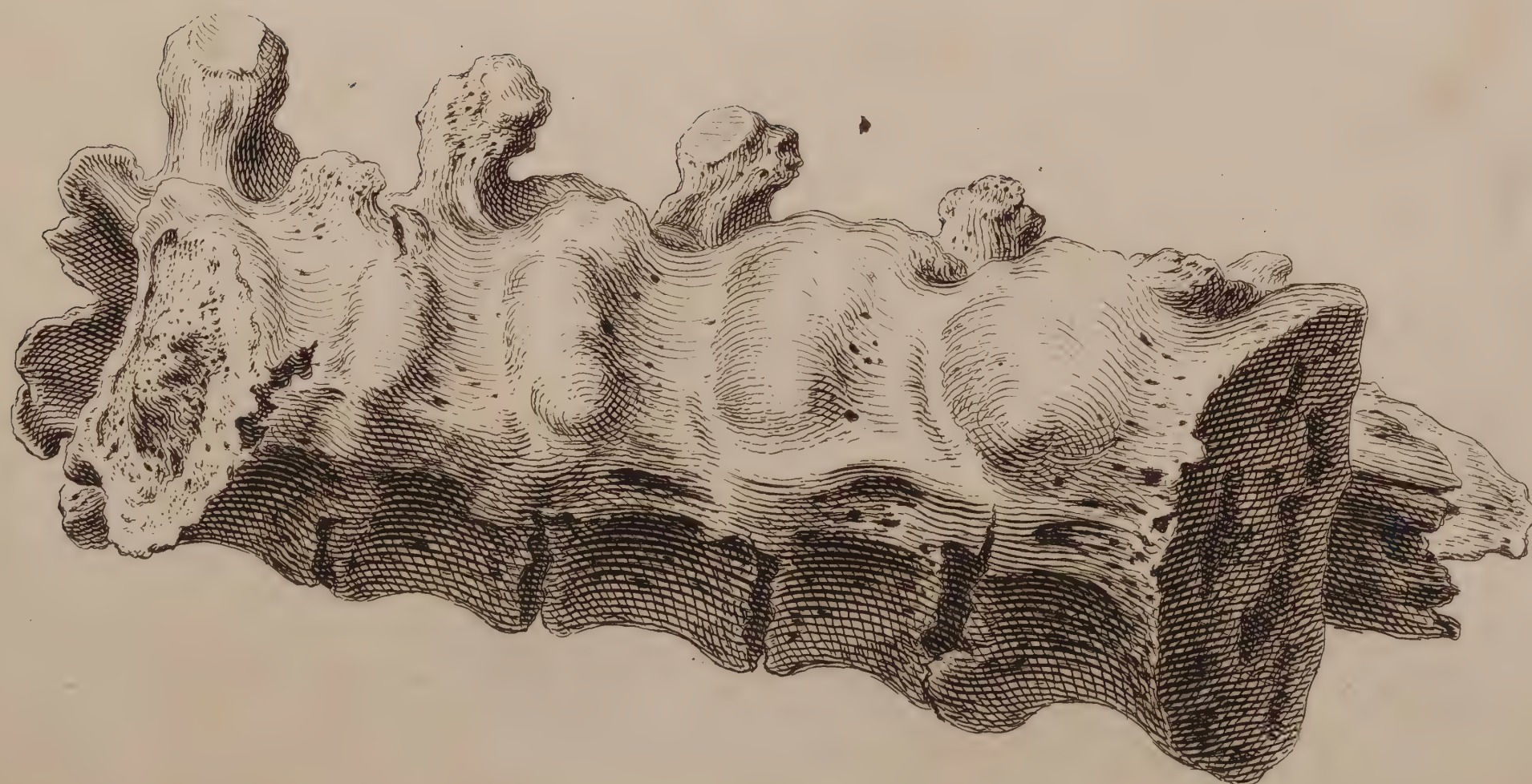

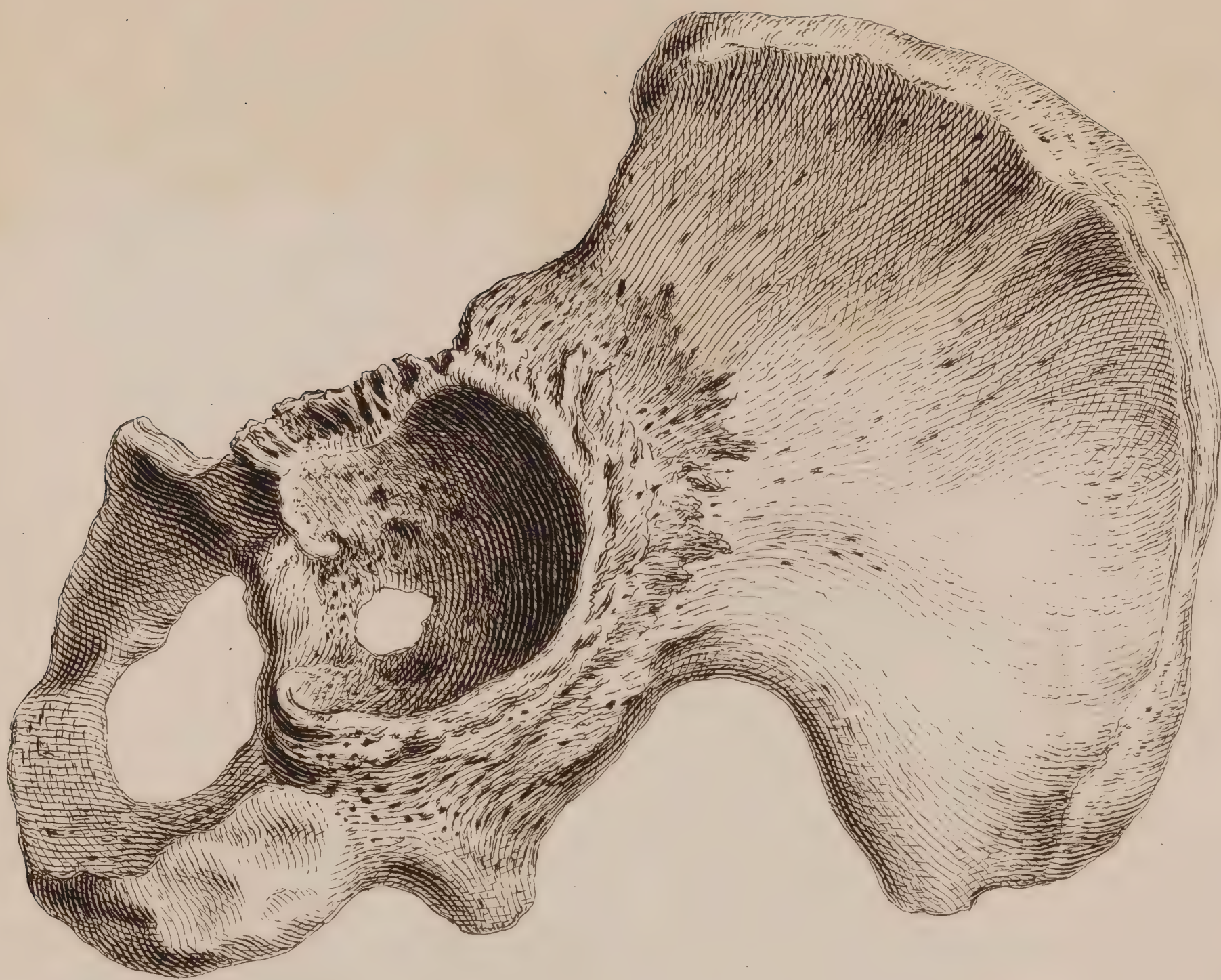

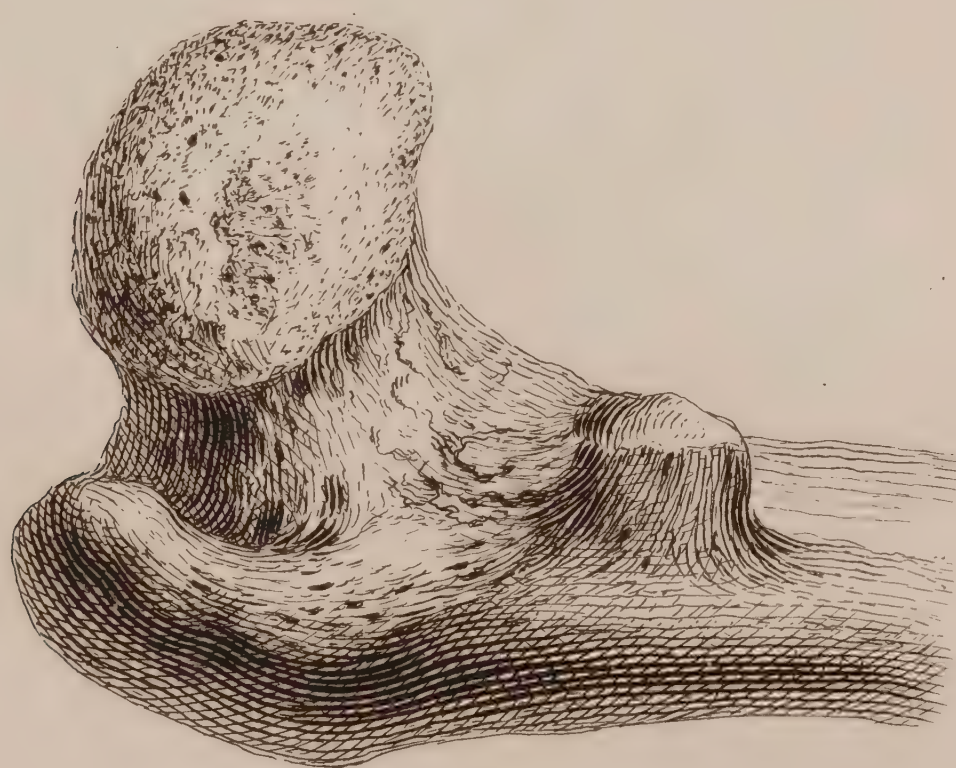

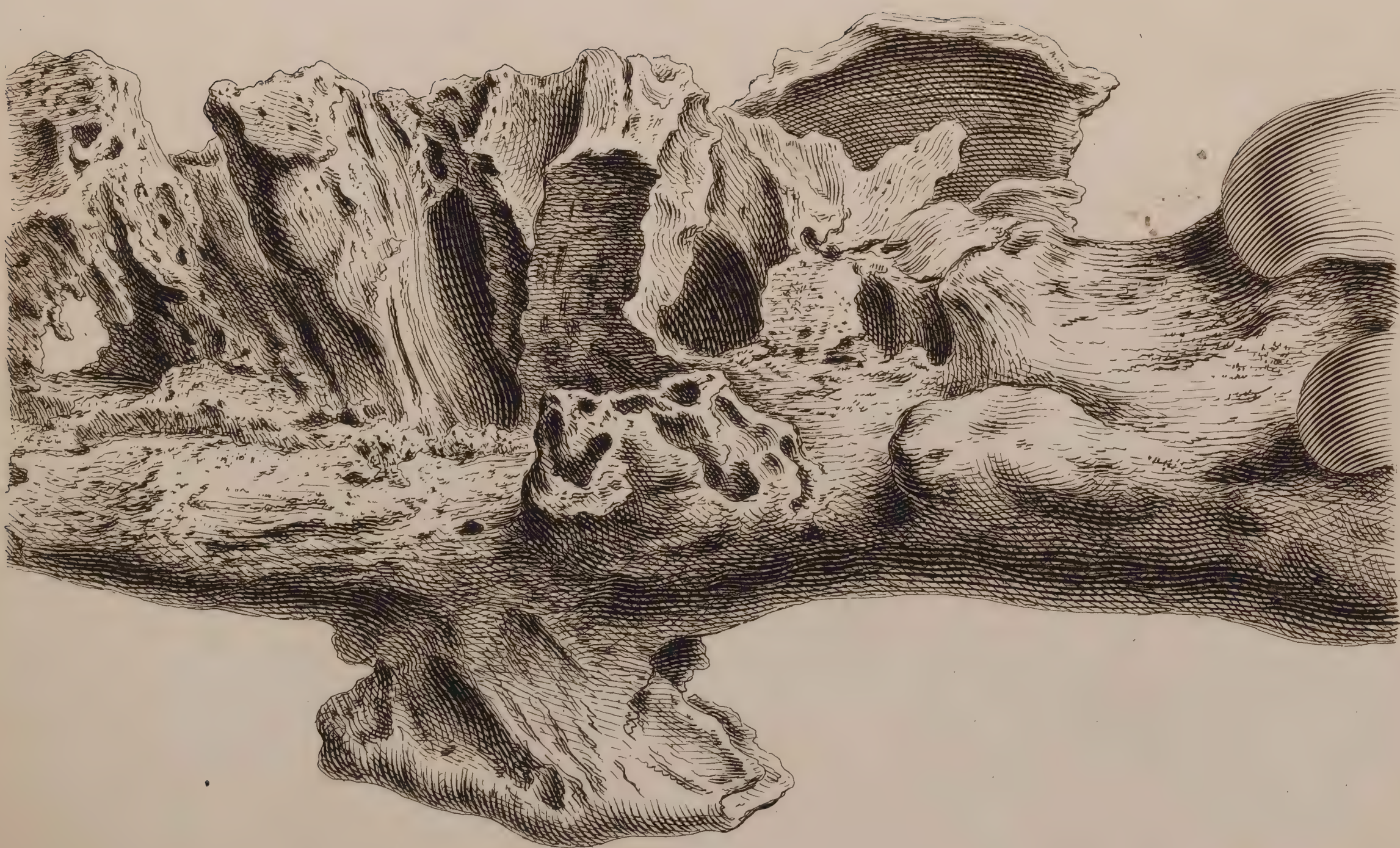

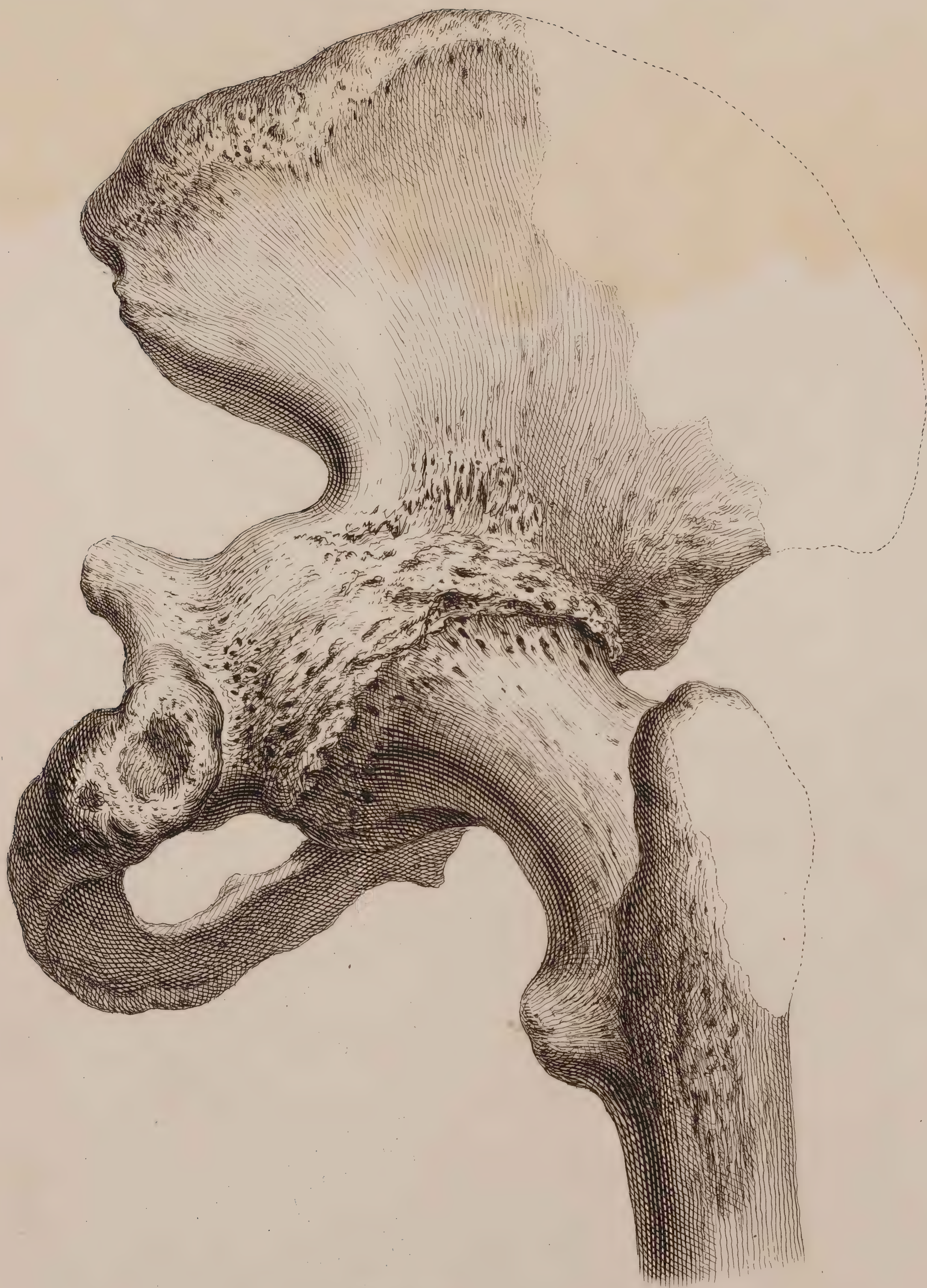

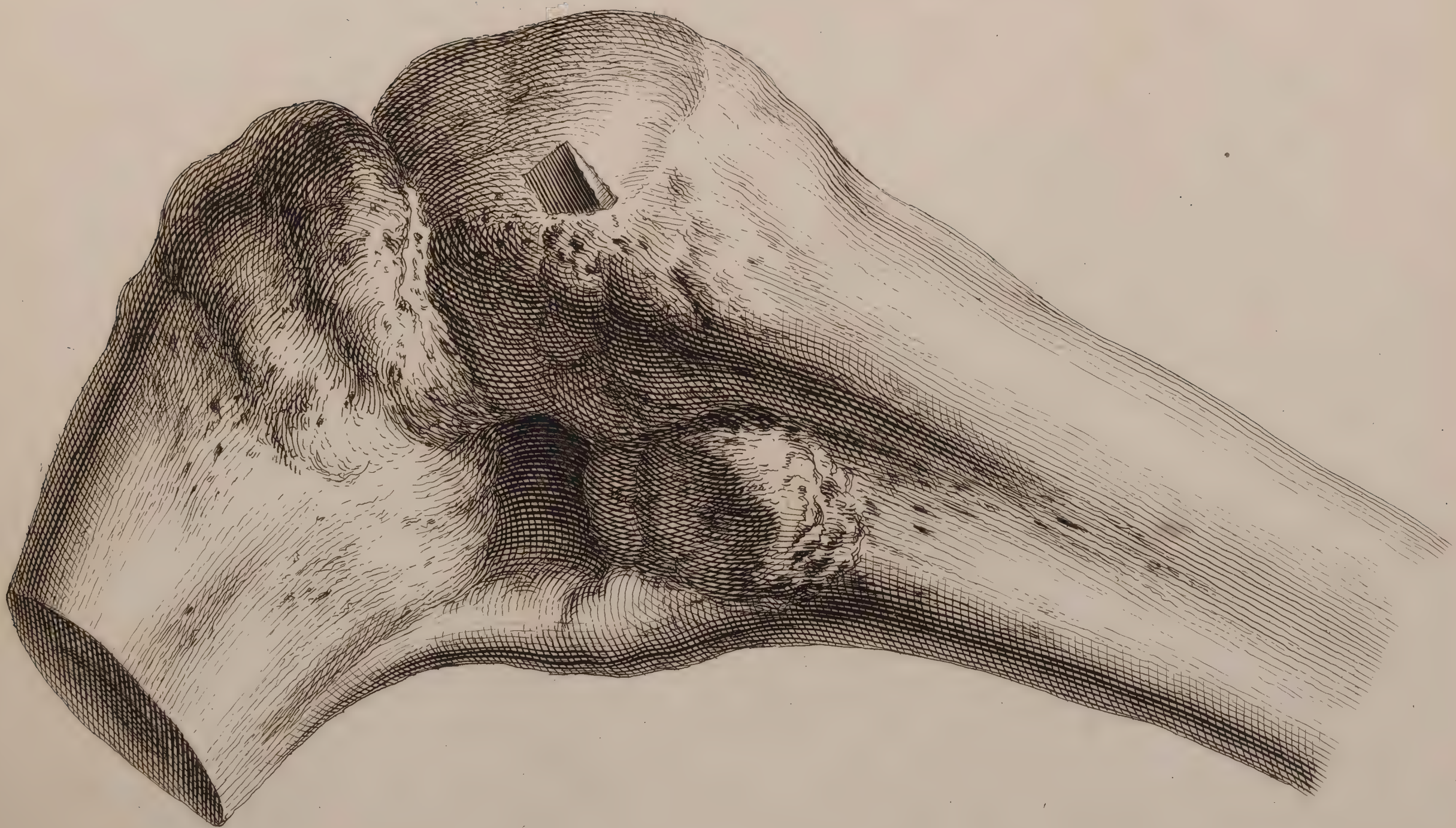

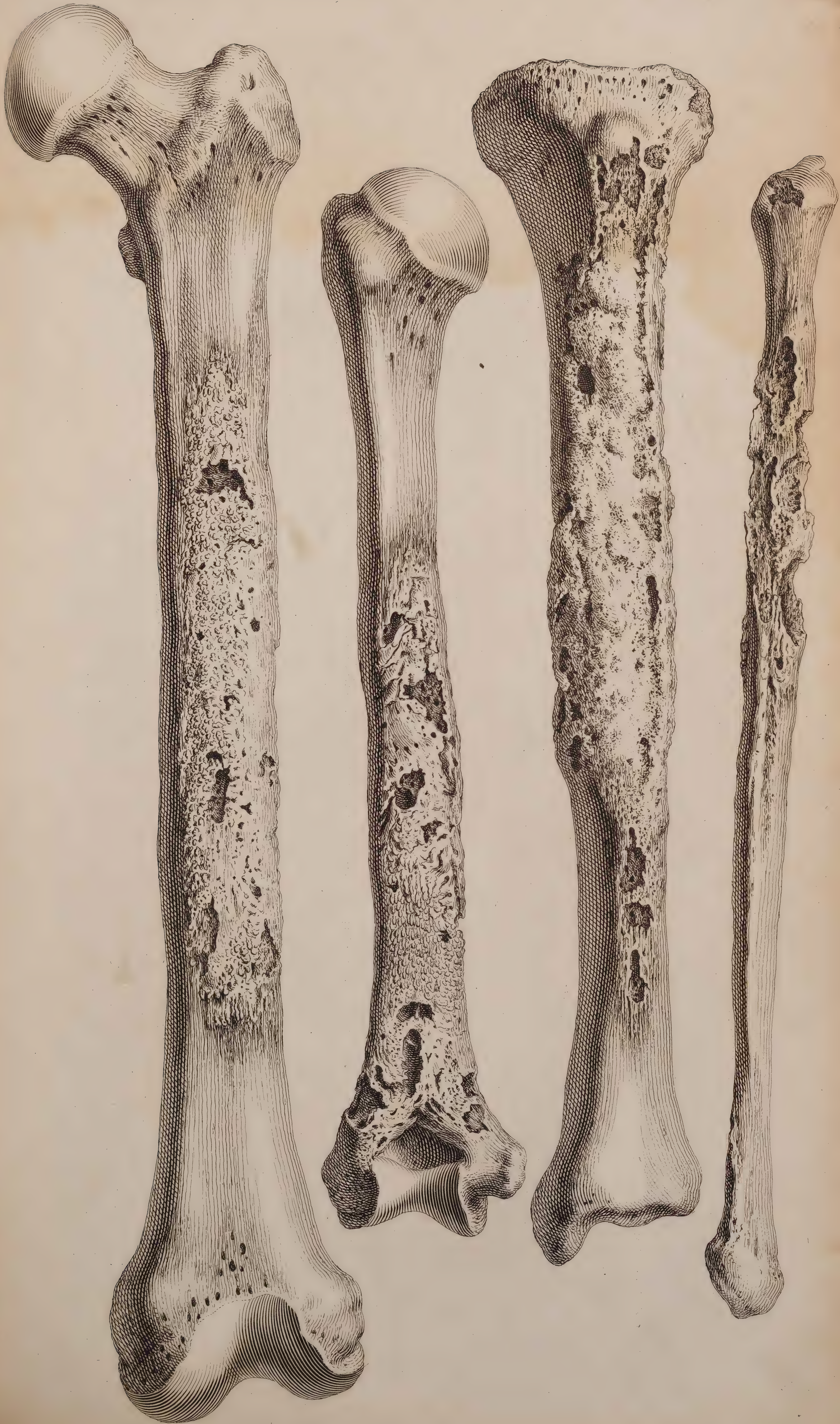

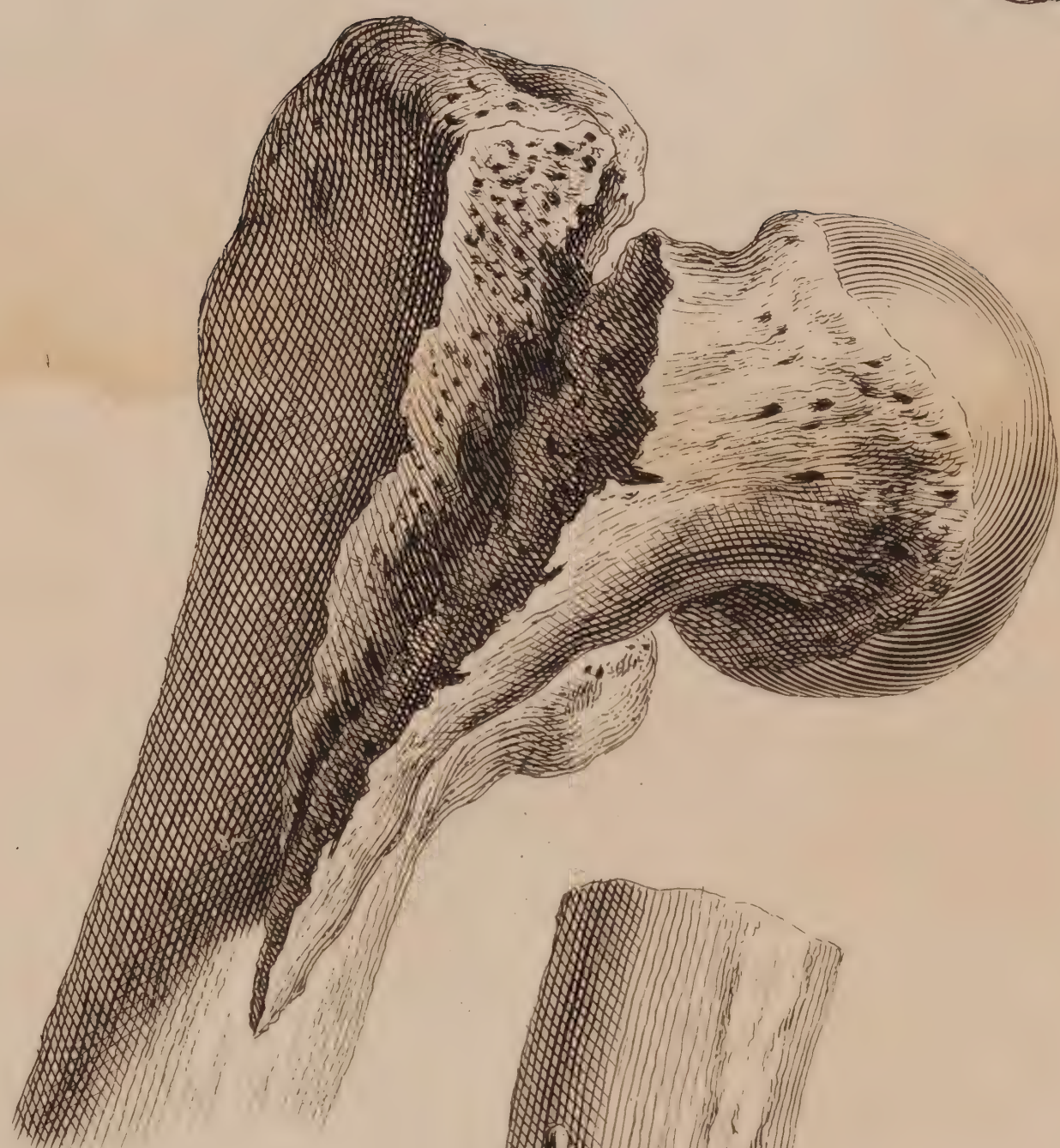

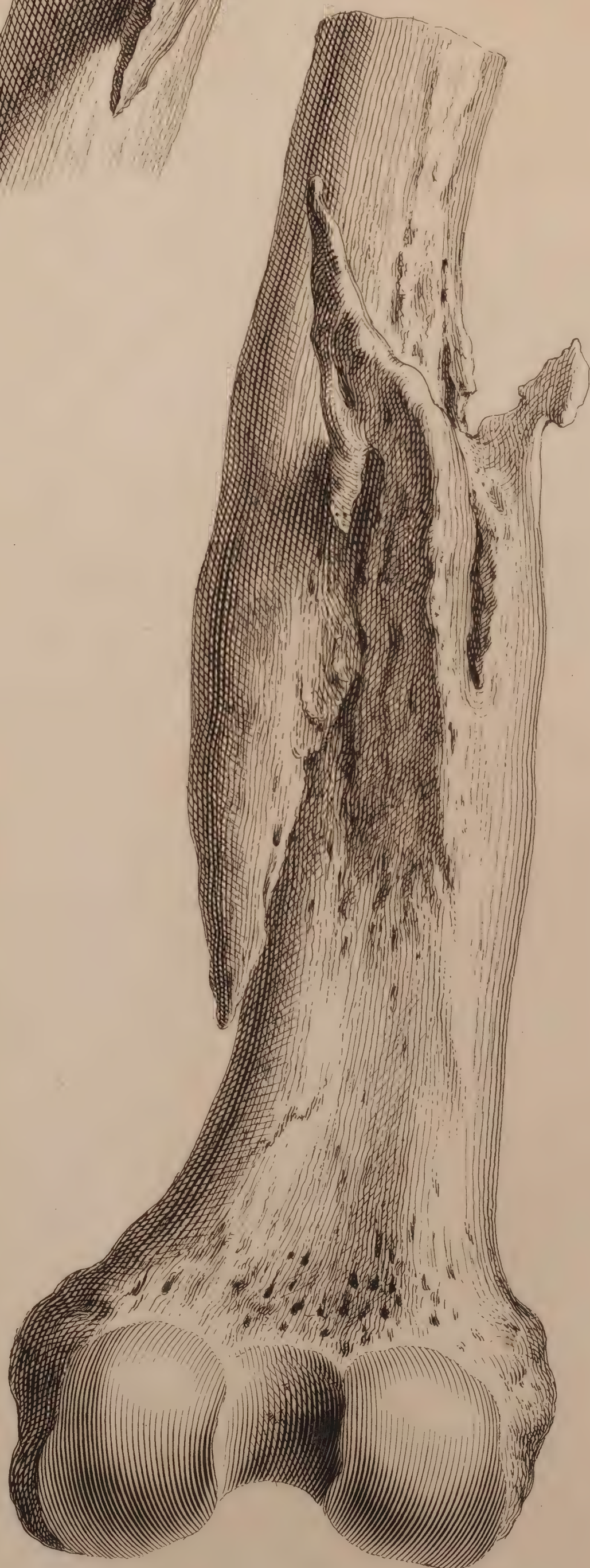

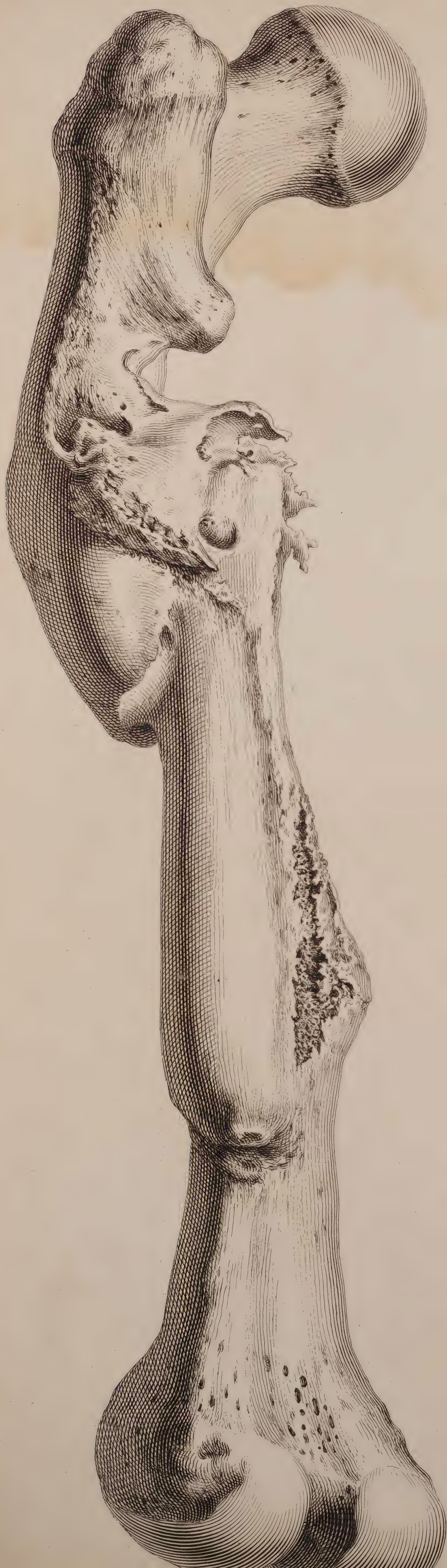

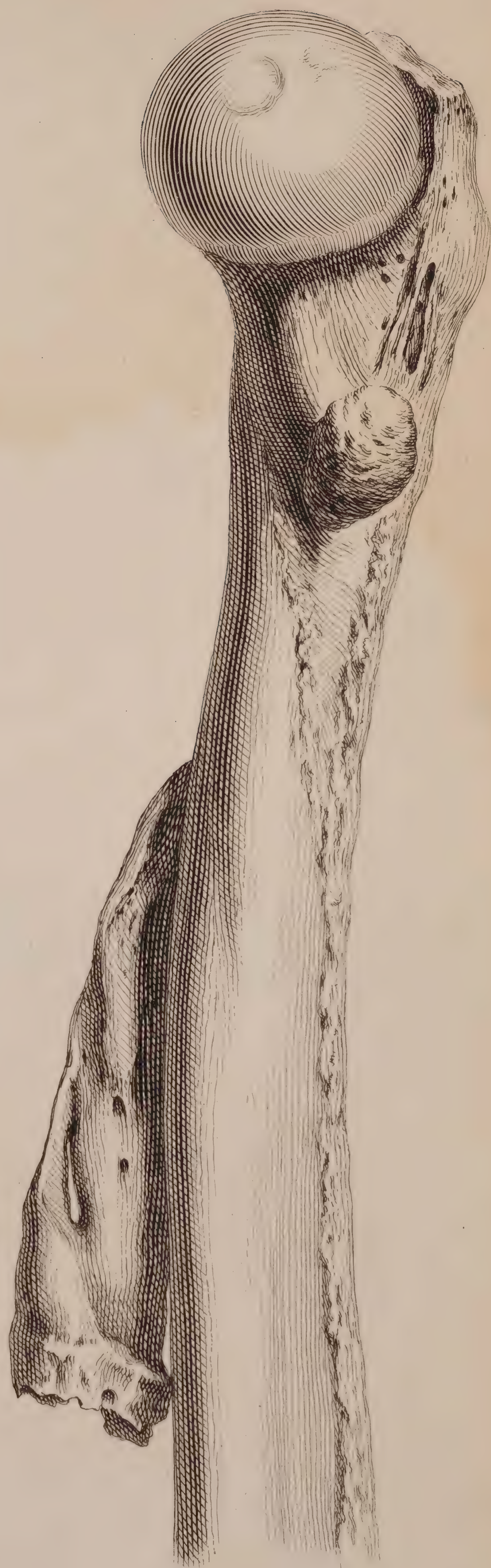

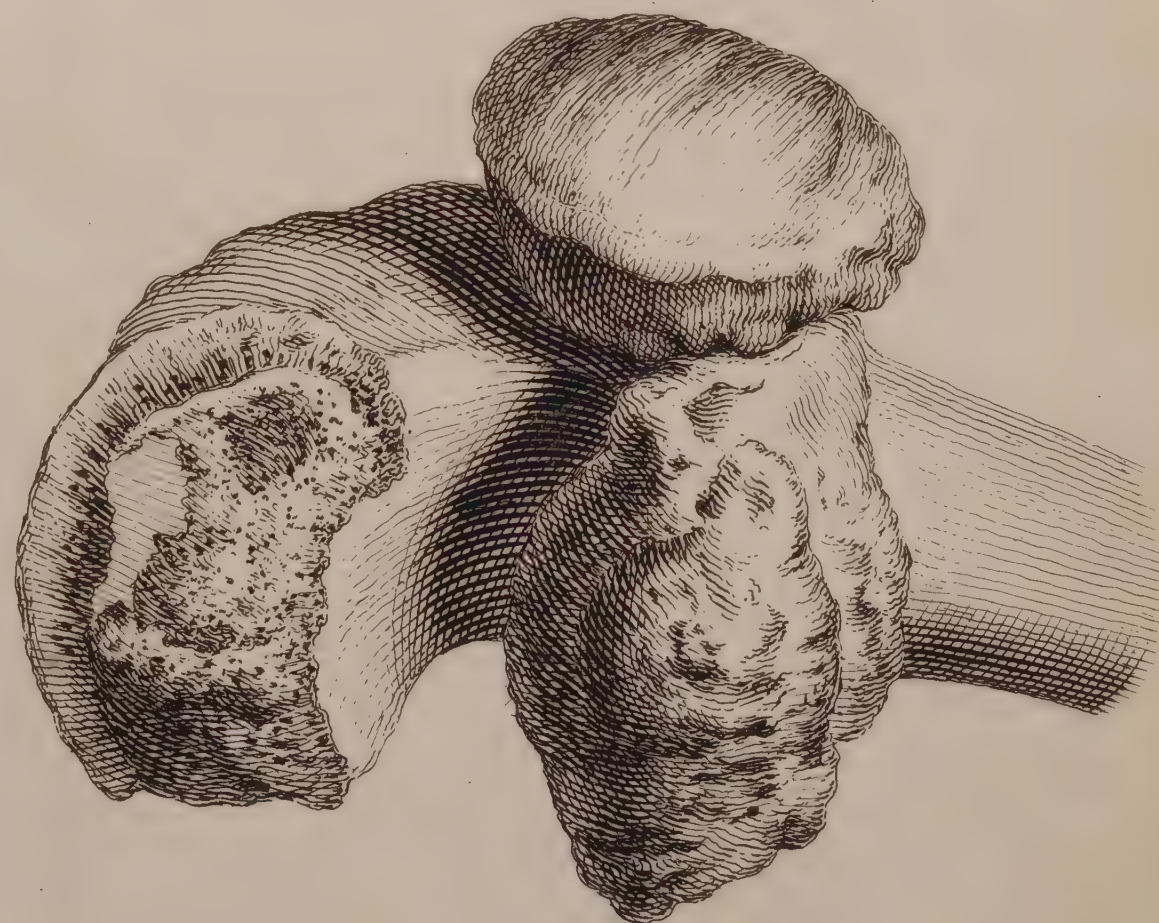

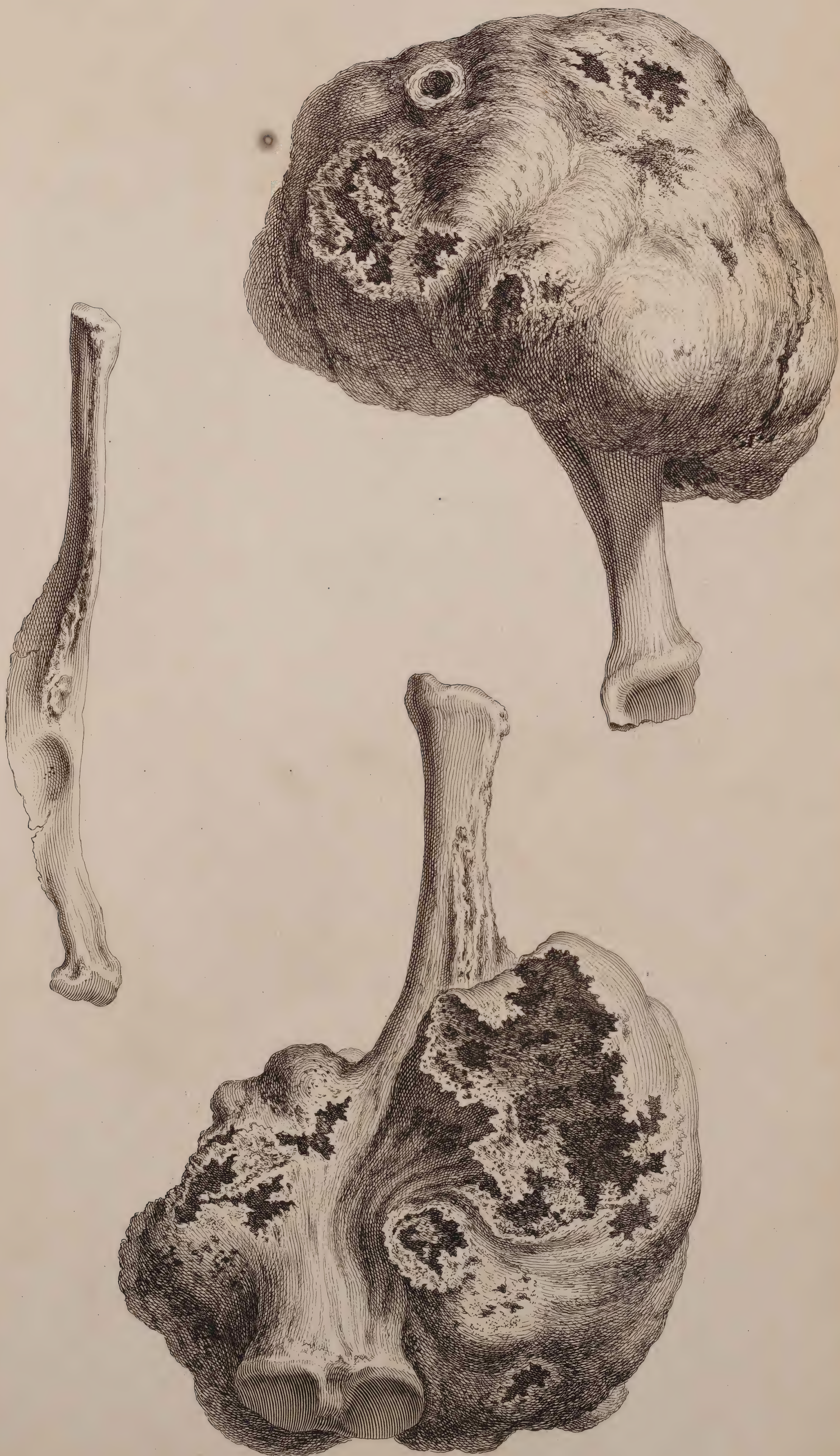

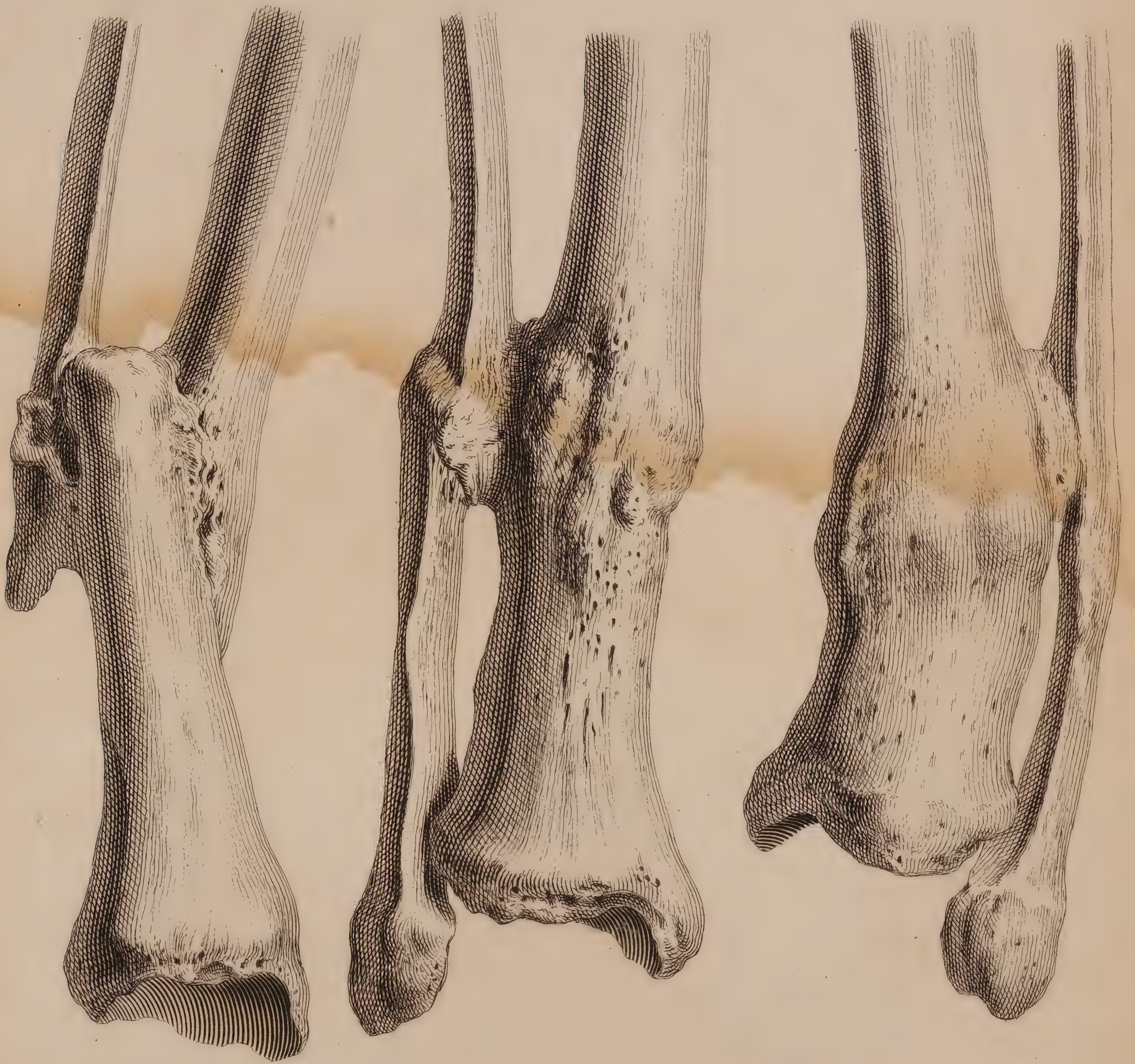

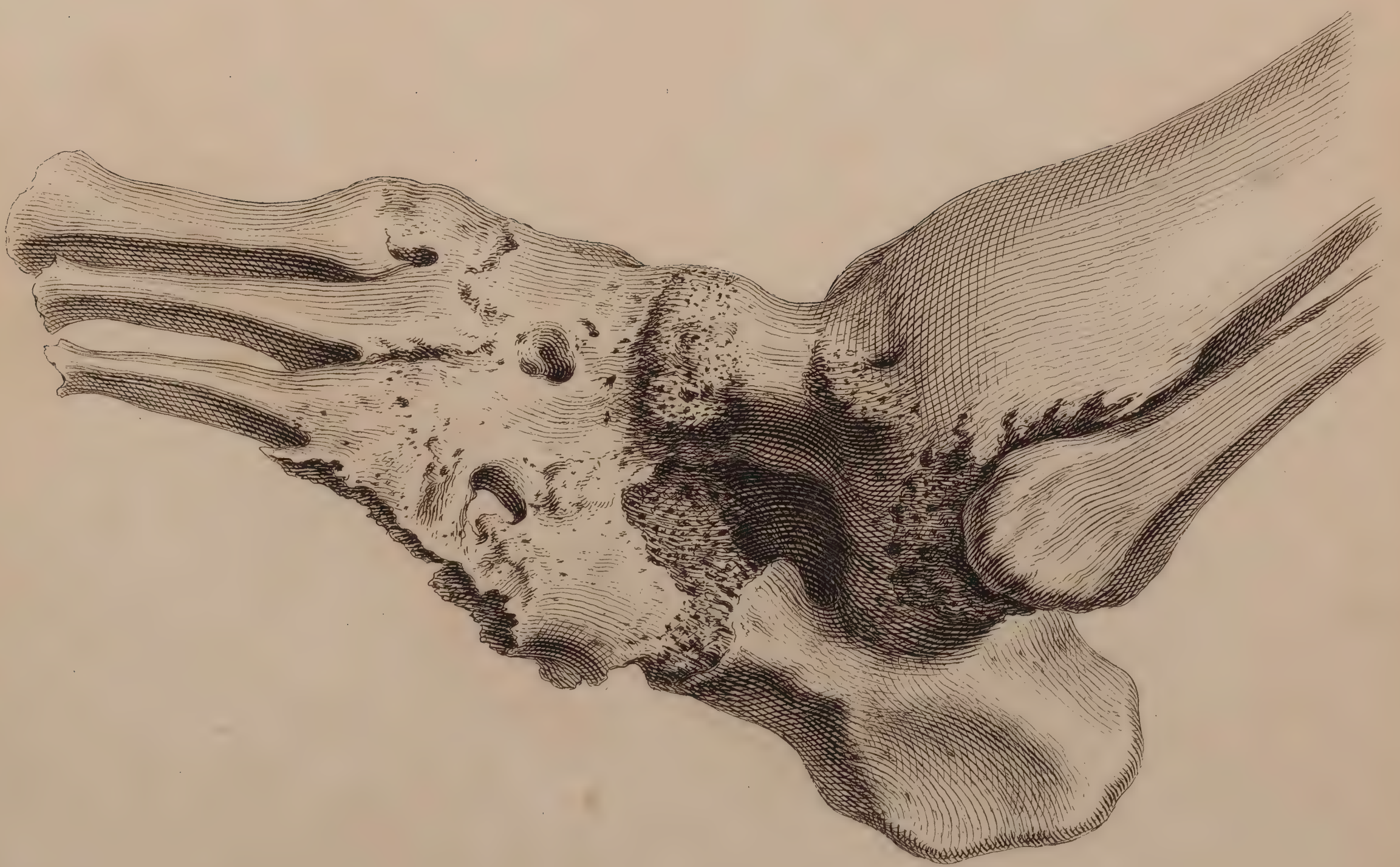

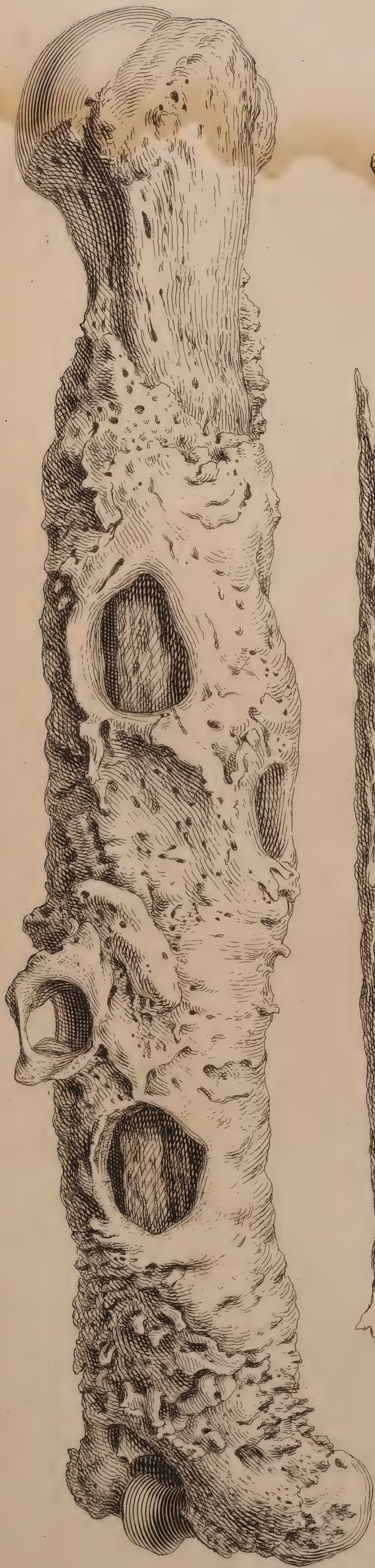

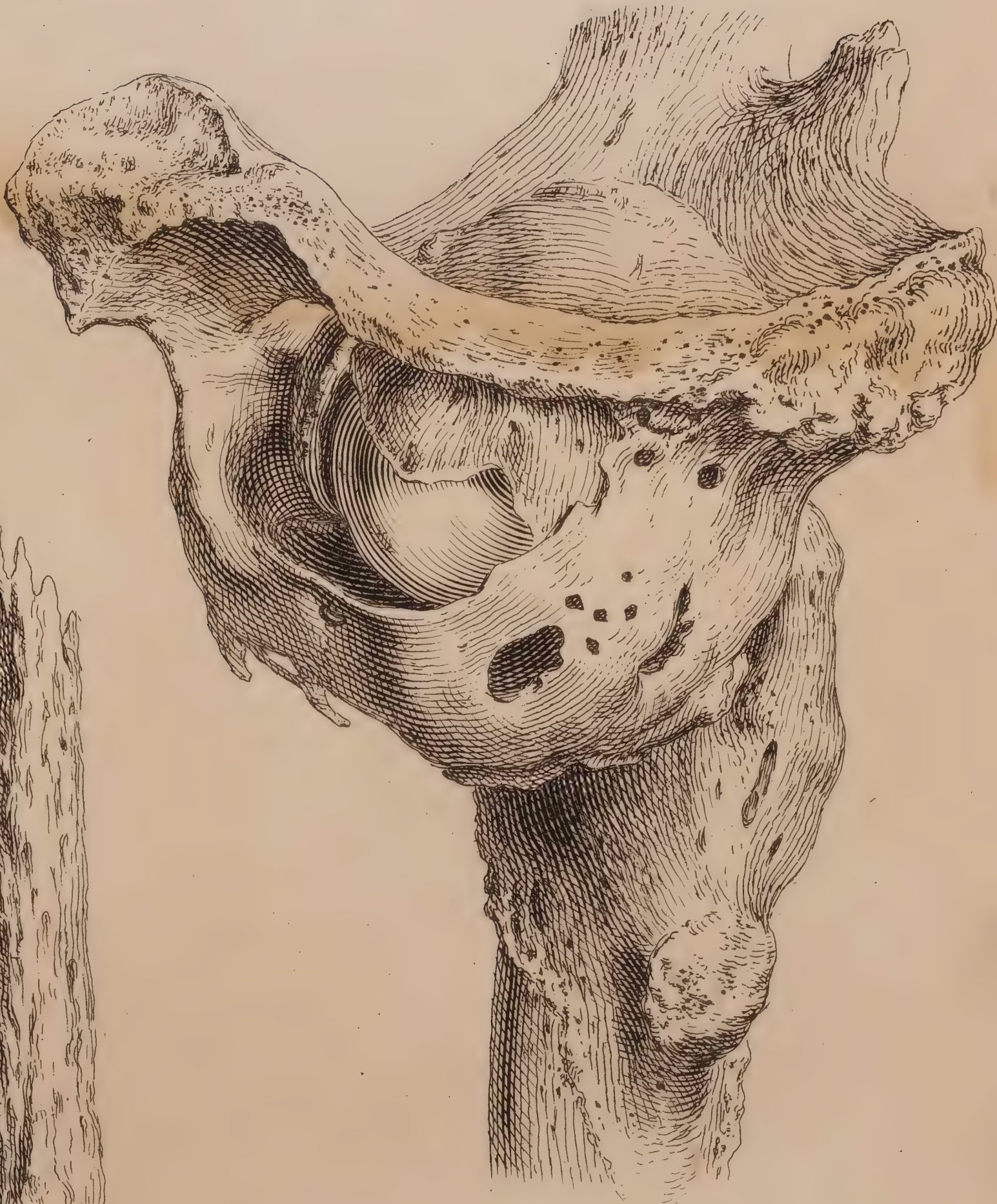

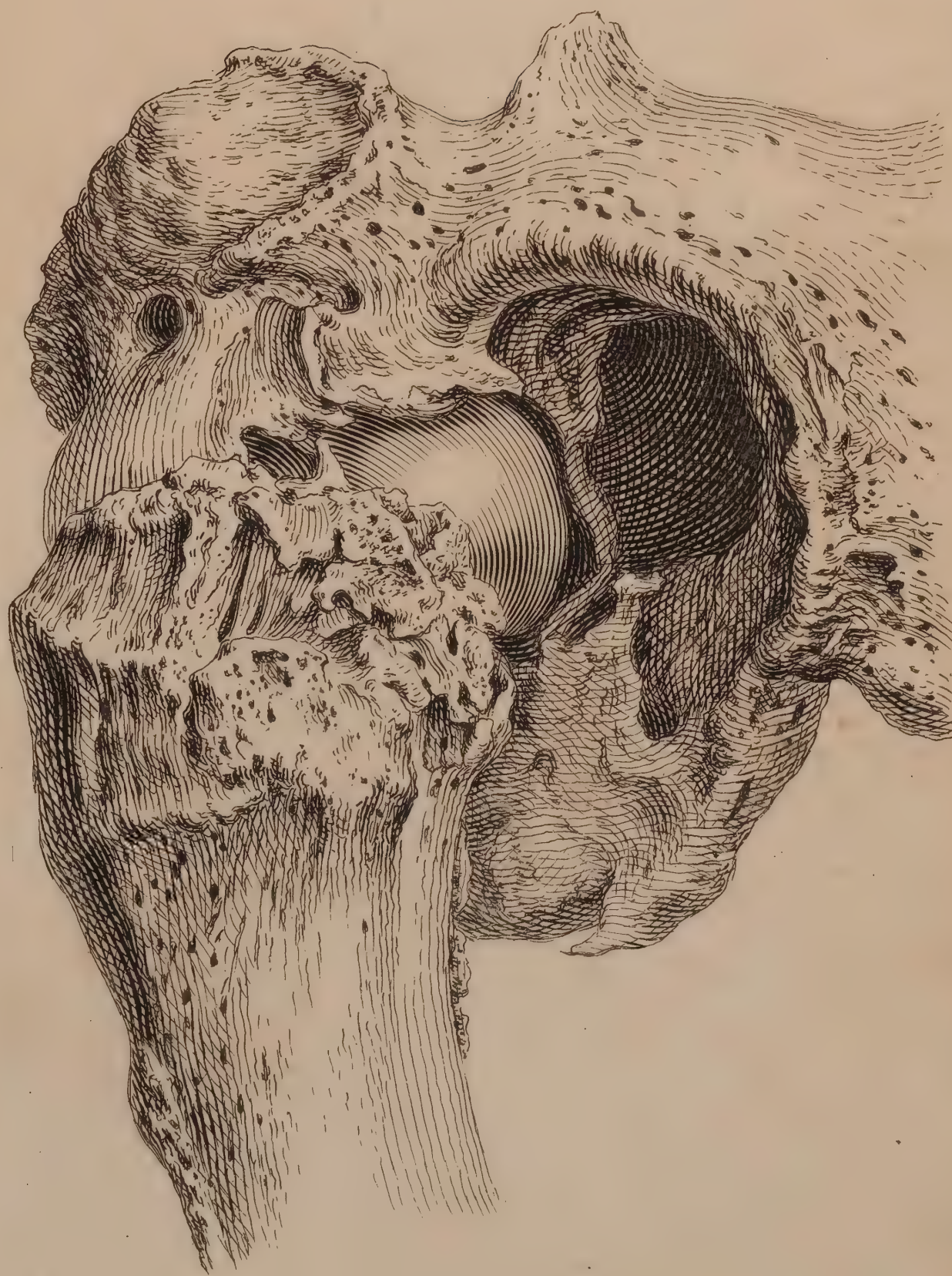

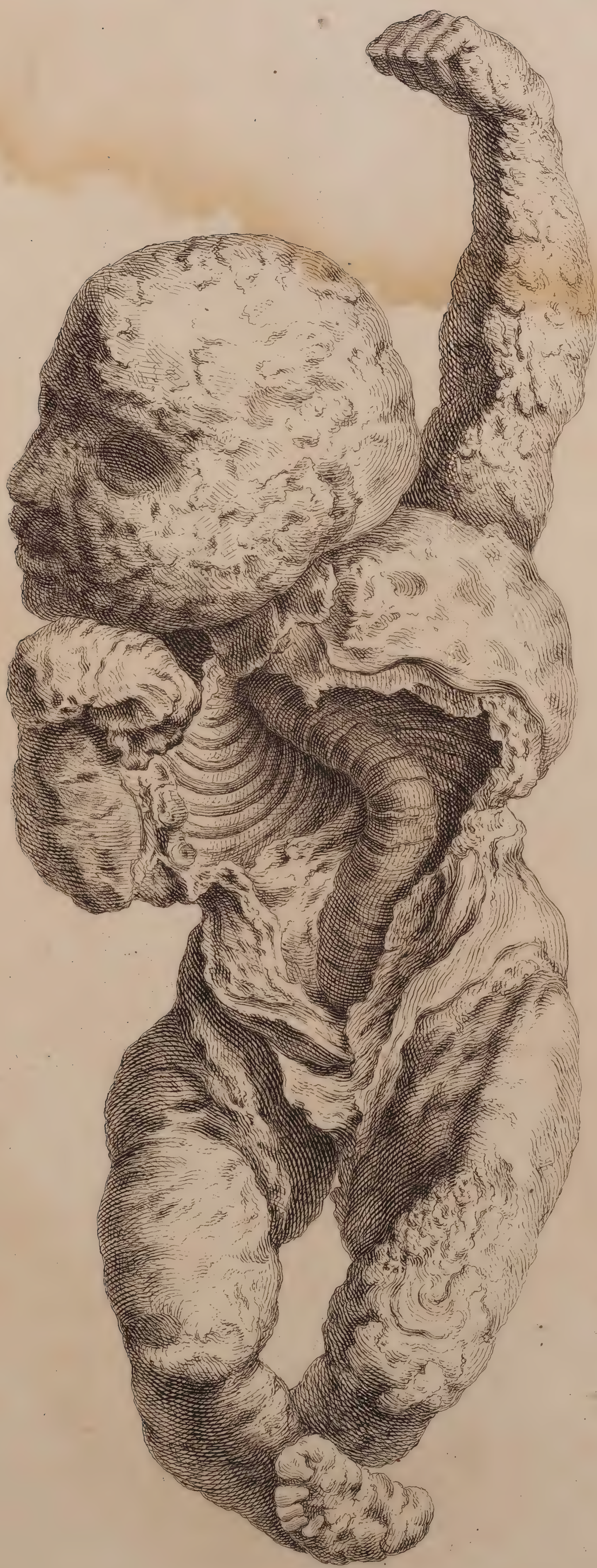

EXPLANATION of the TABLES.

- | | |
|---|--|
| <p>1 BONES of very young Subjects, to shew the Nature of Ossification</p> <p>2 Bones sawed through, to shew their internal Texture</p> <p>3 Front View of the Skull, with the external and internal Os Frontis</p> <p>4 Side View of the Skull, with the Inside of the Os Bregmatis, &c.</p> <p>5 View of the Under Part of the Skull, with the Occipital and Temporal Bone</p> <p>6 Back View of the Skull, with the Jaw-Bones of a very old Man, &c.</p> <p>7 Inside Views of the Skull</p> <p>8 Ethmoid, Sphenoid, Vomer and Palate Bones</p> <p>9 Jaw-Bones and Teeth</p> <p>10 Vertebrae of the Neck, Thorax and Loins</p> <p>11 Vertebrae with their Processes</p> <p>12 Os Sacrum Coccygis and last Vertebrae</p> <p>13 Vertebrae sawed through</p> <p>14 Six Upper Ribs</p> <p>15 Six Lowest Ribs, with 6th and 7th Vertebra of the Back</p> <p>16 Fore Side of the Sternum</p> <p>17 Under Side of the Sternum</p> <p>18 External and internal View of the Ossa Innominata</p> <p>19 Anterior View of the Trunk of a Skeleton</p> <p>20 Posterior View of the Trunk</p> <p>21 Side and Fore View of the Spine</p> <p>22 Concave and Convex Sides of the Scapula and Clavicles</p> <p>23 Inside and Outside Views of the Os Humeri</p> <p>24 Radius and Ulna</p> <p>25 External and Internal Views of the Hand</p> <p>26 External and Internal Views of the Scapula, Arm, and Hand</p> <p>27 Back and Fore Side of the Os Femoris</p> <p>28 Tibia and Fibula</p> <p>29 External, Internal, and Side View of the Foot</p> | <p>30 Bones of the Lower Limb</p> <p>31 Bones and Cartilaginous Epiphyses of a Fetus</p> <p>32 Skeleton of a Child a Year and a Half old</p> <p>33 Skeleton of a Boy about nine Years old</p> <p>34 Skeleton of a Woman</p> <p>35 Skeleton of a Man</p> <p>36 Side View of the Skeleton</p> <p>37 Back View of the Skeleton</p> <p>38 Ligaments of the Neck, Scapula, Hand and Wrist</p> <p>39 Ligaments of the Os Sacrum, Innominatum, and Femur</p> <p>40 Ligaments of the Knee, Ankle, and Foot</p> <p>41 Diseased Skulls from the Venereal Disease</p> <p>42 Two Venereal Skulls, and an Exostosis of the Lower Jaw</p> <p>43 Anchylosis of the Trunk of a crooked Person</p> <p>44 Two Views of the Trunk of a crooked Person</p> <p>45 Anchyloses of different Bones</p> <p>46 Diseased Bones from Abscesses</p> <p>47 Anchylosis of the Hip, another of the Knee</p> <p>48 Diseased Bones from the Venereal Disease</p> <p>49 Diseased Bones from Abscesses</p> <p>50 Diseased Bones from Fractures and Gun-Shot</p> <p>51 Fractures, Exostosis and Anchylosis of the Thigh Bones</p> <p>52 Carious and Ricketty Bones</p> <p>53 Remarkable Exostosis of the Tibia</p> <p>54 Tibia & Fibula joined by a Callus from Fractures, and an Anchylosis of the Foot</p> <p>55 Os Humeri diseased from Gun-Shot, and a Fracture of the Socket of the Os Innominatum</p> <p>56 A Bony Chalky Fetus which was twenty-six Years in Utero</p> |
|---|--|

